# HISTOLOGY LABORATORY MANUAL 2014-2015

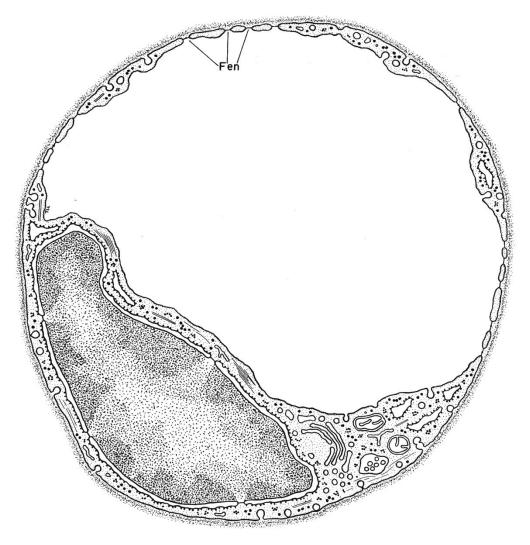

## College of Physicians and Surgeons Columbia University

Patrice F Spitalnik MD Histology Director pfs2101@Columbia.edu

# HISTOLOGY LABORATORY MANUAL 2012-2013

#### TABLE OF CONTENTS

| OVERVIEW OF THE COURSE                               | 3   |
|--|-----|
| MANUAL, TEXTBOOK, AUDIO-VISUAL AIDS                  | 4   |
|  |     |
|  |     |
| LABORATORY TOPICS                                    | _   |
| INTRODUCTION: MICROSCOPY, CELLS, ORGANELLES, MITOSIS | 5   |
| EPITHELIUM   |     |
| NERVE  |     |
| MUSCLE   | 17  |
| CONNECTIVE TISSUE                                    | 21  |
| CARTILAGE, BONE, BONE DEVELOPMENT                    | 25  |
| CARDIOVASCULAR SYSTEM                                | 32  |
| BLOOD, HEMATOPOIESIS, BONE MARROW                    |     |
| LYMPHOID TISSUES                                     | 41  |
| RESPIRATORY SYSTEM                                   | 47  |
| SKIN   | 49  |
| URINARY SYSTEM                                       | 51  |
| GASTROINTESTINAL SYSTEM I; DIGESTIVE TRACT           | 55  |
| GASTROINTESTINAL SYSTEM II; ASSOCIATED ORGANS        |     |
| ENDOCRINE GLANDS                                     |     |
| MALE REPRODUCTIVE SYSTEM                             | 69  |
| FEMALE REPRODUCTIVE SYSTEM                           | 73  |
|  |     |
| APPENDIX   |     |
| ANSWERS TO QUESTIONS                                 | 80  |
| HISTOLOGICAL TECHNIQUES                              |     |
| THE MICROSCOPE                                       | 99  |
| HISTOLOGY GLASS SLIDE COLLECTION                     | 101 |
|  |     |

#### **OVERVIEW OF THE COURSE**

As the structural and functional relationships of various cells, tissues, and organs are considered throughout the course, always be aware of one simple concept: <u>All of the tissues</u> and organs of the body are composed of cells and the extracellular products of cells (the <u>matrix</u>). It is for this reason that we emphasize the basic components of cells and their matrices during the early portion of the course. With an understanding of the nature of the relationship between cells and their matrices, we can proceed to the study of the organization of these two components into the <u>basic tissues</u> of the body.

<u>There are only four basic tissues in the body</u>, although each category can be subdivided. In turn, the four basic tissues are organized into the various <u>organs</u> of the body, and these generally exist as interrelated functional units termed <u>organ systems</u>.

The four basic tissues of the body are:

- 1) Epithelium
- 2) Connective tissue
- 3) Muscle
- 4) Nervous tissue

Again, we emphasize: <u>All of the organs of the body are composed of varying proportions of the four basic tissues</u>, and each of the four basic tissues consists of cells and extracellular matrices. This simple concept is fundamental to the study of histology.

#### MANUAL

This manual is a guide to work in the histology laboratory. For each topic there is a brief introduction. This is followed by a list of images, with commentary.

# Note: The images were scanned from the Histology Slide Collection, which is listed at the end of this manual.

The online version of this manual is available at: *(Internet Explorer is the preferred browser)* <u>http://histologylab.ccnmtl.columbia.edu/</u>

In the online version, there are low power thumbnail images of the microscopic slides that have been scanned. These can be viewed from low to high magnification. There are also selected electron micrographs. The text of the online lab manual is an abbreviated version of this manual.

#### **TEXTBOOK**

Any of following textbooks is recommended:

Histology, A Text and Atlas, 6<sup>th</sup> ed., Michael H. Ross and Wojciech Pawlina, Lippincott Williams & Wilkins, 2011

Junquiera's Basic Histology, Text and Atlas, 13th ed., Anthony L. Mescher, McGraw Hill, NY, 2013.

Histology and Cell Biology, an Introduction to Pathology, 3<sup>rd</sup> ed., Abraham L. Kierszenbaum, Mosby, 2012

Whichever of these you choose, it is advisable to read the appropriate material in preparation for lab and bring the histology text to lab.

#### **ONLINE MICROSCOPIC IMAGES FOR REVIEW AND SELF-TESTING**

In this course you will have access to two online resources for reviewing histological images that can be used for study and self-testing. These websites include some images that are not in the online lab manual that expand and supplement the basic material.

#### The Image Annotation Tool (IAT)

The IAT is a web-based application designed to annotate images. It was developed by the Columbia Center for New Media Teaching and Learning (CCNMTL). Using the IAT you will access sets of Histology Images. These include descriptions and labels (annotations) that can be removed for self-testing and review.

The IAT is accessible at: <u>http://iat.ccnmtl.columbia.edu/</u> (Firefox is recommended.)

#### **MICROSCOPY, CELLS, ORGANELLES, MITOSIS**

#### Learning objectives:

- 1. Understand and be able to describe how the most common dye combination, hematoxylin and eosin (H&E) stains various components of cells and tissues.
- 2. Identify cells and subcellular organelles.
- 3. Relate the appearance of a cell as seen with the light microscope (LM) with that at with the electron microscope (TEM, transmission electron microscope).
- 4. Recognize and understand the stages in mitosis.

#### **CELLS, ORGANELLES**

#### Slide Preparation:

The first step in preparing a tissue or organ for microscopic examination is <u>fixation</u>, or preservation, of the specimen. Formalin is a commonly used fixative. Many other fixatives are available and are used in the study of specific structures.

**Note:** There is a more complete description of methods for preparation of histological samples at the end of this laboratory manual (p. 92) under the heading "Histological Techniques".

The specimen on the microscope slide is a thin section (usually 5 micrometers) of the fixed tissue or organ. The section is stained by one or more dyes. Without staining the section would be nearly invisible with the microscope. Components of the specimen generally stain selectively and, on this basis, various regions of the specimen may be differentiated from each other.

Most dyes are neutral salts. In some stains, the dye moiety is a <u>cation</u> and such dyes are called cationic or <u>basic dyes</u>. These form salts with tissue anions, especially the phosphate groups of the nucleic acids and the sulfate groups of the glycosaminoglycans. When the dye moiety is an anion, the dye is called anionic or <u>acid dye</u> and salt formation occurs with tissue cations including the lysine and arginine groups of tissue proteins. Tissue components that recognize basic dyes are "<u>basophilic</u>" and those that recognize acid dyes are "<u>acidophilic</u>".

A common combination of stains is **hematoxylin and eosin** (H&E), which are commonly referred to as basic and acid dyes, respectively.

#### <u>#39 Colon H&E</u>

This slide illustrates different kinds of cells; do not be concerned at this time with the structure of the colon. Large numbers of cells are seen. Nuclei are basophilic and are stained blue. At lower magnifications they appear as blue dots and at higher magnifications chromatin and nucleoli may be identified within the nucleus. Surrounding the nucleus is the acidophilic cytoplasm stained pink (due to the positive charges on arginine and lysine). The luminal surface (center of the slide) is smooth and consists of many pale cells (called Goblet cells), absorptive cells, and enteroendocrine cells that make up the mucosa. These cells are forming columnar structures called intestinal glands. The free surface of the cell, facing a lumen, is referred to as the cell apex and the opposite surface is the cell base. The lateral borders should be seen and contain structures that connect the cells together. Note that (luminal) mucosa is densely packed with cells arranged in rows.

#### HISTOCHEMISTRY

#### #101 Small Intestine Periodic acid-Schiff (PAS) reaction and hematoxylin

<u>Carbohydrates</u>, e.g., glycogen, proteoglycans, glycoproteins, glycosaminoglycans, are demonstrated by this histochemical reaction (see description PAS on p. 97 and in textbooks). Their presence is indicated by a red reaction product. Such structures are termed PAS positive. Note the intense reaction at the apical surface of the epithelial cells and within scattered goblet cells (containing mucin) at the luminal interface. Nuclei are stained blue because the section was counterstained with hematoxylin.

#### POLARITY AND CELLULAR SPECIALIZATIONS

#### **Epithelial Cells in Glands**

In the diagram below you can identify the base and apex of the cells of a secretory unit, the acinus or gland. Note the basophilia in the basal compartment and the acidophilia in the apical (luminal) compartment of the cytoplasm. What subcellular organelle is responsible for attracting the basic stain?

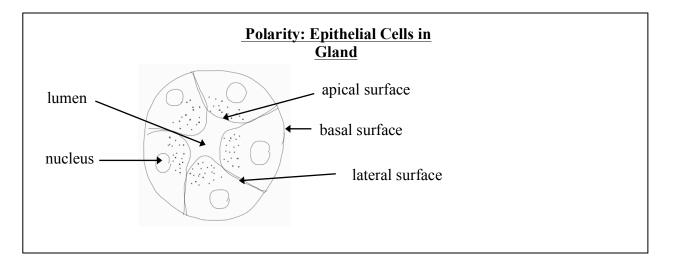

#### #115 Gall bladder H&E - Microvilli

Examine the cells lining the lumen of this organ, the gall bladder. The apical border of these cells faces the lumen. A border may be identified at the apex of the cells, which has slightly different optical properties from the remainder of the cell. Under optimum conditions faint striations, oriented parallel to the long axis of the cell, are seen in the border. These are difficult to resolve at the light microscopic level, but with electron microscopy, these striations are seen to be precisely arranged <u>microvilli</u>, containing cores of actin filaments. Why are the microvilli not visible on all cells lining the lumen?

#### #117 Small intestine H&E - Microvilli

Study the cells lining the lumen of the small intestine as another example of a microvillous border. (At a later time, the lining cells of the small intestine will be studied in more detail.)

#### #68 Uterine, Fallopian tube H&E – Cilia and basal bodies

Locate the cells lining the lumen of the oviduct. Using the 20-40X, study the free surface of the cells. The majority have fine, hair-like projections called <u>cilia</u>. At the apex of these cells note the pink line, which indicates the presence of the <u>basal bodies</u> that give rise to the cilia. (Consult electron micrographs for the content and morphology of cilia and their basal bodies.) There are also secretory cells along this epithelium. These have elongated nuclei and sometimes project above the epithelial surface

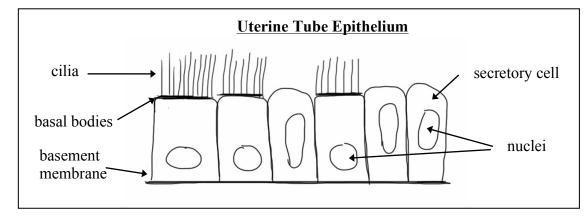

#### MITOSIS

Mitosis is divided into four distinct stages: prophase, metaphase, anaphase, and telophase. During <u>prophase</u>, the nuclear envelope disperses, replicated chromosomes condense, and the two sister chromatids become attached at a site called the centromere. At <u>metaphase</u>, duplicated chromosomes become aligned in a single plane. At <u>anaphase A</u>, the sister chromatids separate and begin to migrate to the poles. At <u>anaphase B</u>, the sister chromatids continue to migrate toward the poles and the microtubules of the spindle elongate. During telophase, the sister chromatids reach the poles, the nuclear envelope re-forms and the chromosomes decondense. Cytoplasmic division usually begins in anaphase and is complete by the end of telophase.

#### Slide #112: Whitefish Mitosis

The whitefish embryo has been stained with hematoxylin and eosin (H&E). Cells are dividing mitotically. Moreover, since cells are dividing asynchronously, there are examples of cells at all stages of the cell cycle. Assess <u>nuclear envelope breakdown</u>, <u>chromosome condensation</u>, <u>mitotic spindle development</u>, and location <u>of condensed chromosomes</u> in the whitefish mitotic cells. On the basis of these parameters, identify and determine the distinguishing features of cells in <u>prophase</u>, <u>metaphase</u>, <u>anaphase</u> (A and B) and <u>telophase</u>.

#### **ELECTRON MICROGRAPHS**

Examine the listed electron micrographs so that you understand the ultrastructural equivalents of the structures you have seen at the LM level on the slides. Also use the electron micrographs to examine organelles that are not visible at the LM level.

## QUESTIONS (The answers to questions for all laboratories are given at the end of the laboratory manual, p. 80).

- 1. What are serial sections and why are they important?
- 2. What is the relationship between heterochromatin and the synthetic activity of DNA? What is the significance of the nuclear staining patterns that are described as euchromatic and heterochromatic?
- 3. What is the site of synthesis of ribosomal RNA?
- 5. What is the function of mitochondrial cristae?
- 6. What is the functional significance of the Golgi complex?
- 7. How many membranes comprise the nuclear envelope? The wall of a mitochondrion?
- 8. What are the cytological and functional differences between cilia and microvilli?
- 9. Know the structural characteristics and functional significance of the following organelles and inclusions: nucleus, nucleolus, ribosomes, endoplasmic reticulum (two types), mitochondria, Golgi apparatus, lysosomes, microtubules, cilia, microvilli, glycogen, lipid, peroxisomes. Which of these require more than pure light microscopy for their identification? What additional techniques can be used?

#### **EPITHELIUM**

#### Learning objectives:

- 1. Recognize the different types of epithelia.
- 2. Relate characteristics of particular epithelia to their function, keeping in mind their essential features including junctions, apical modifications and polarity.

An epithelium is a layer or sheet of cells that covers a surface or lines a cavity. Functions of epithelia include formation of a protective layer (epidermis), absorption of water and solutes (intestine), secretion (intestine, various glands) and excretion (kidney tubules). Classification of epithelia is generally based upon two criteria: number of cell layers and cell shape.

<u>Simple epithelia</u> are one cell layer thick and <u>stratified</u> epithelia are two or more cell layers thick. <u>Pseudostratified epithelium</u> is an intermediate type that appears stratified but really is one cell layer thick. The shape of epithelial cells may be <u>squamous</u>, <u>cuboidal</u>, or <u>columnar</u>; intermediate forms are often encountered. Cuboidal and columnar cells may form glandular epithelia. Stratified epithelia are classified according to the shape of the cells at the free surface. <u>Transitional epithelia (urothelia in the urinary system)</u> line cavities, which may be distended, and the thickness of the epithelium varies with the degree of distention.

Beneath the layer of epithelial cells is an underlying noncellular structure known as the basal lamina, which is secreted by the epithelial cells. The basal lamina is often associated with an additional layer secreted by other cells. Together the basal lamina and the underlying layer make up the basement membrane, which can usually be seen with light microscopy. Higher magnification (e.g., electron microscopy) is usually required to resolve the basal lamina.

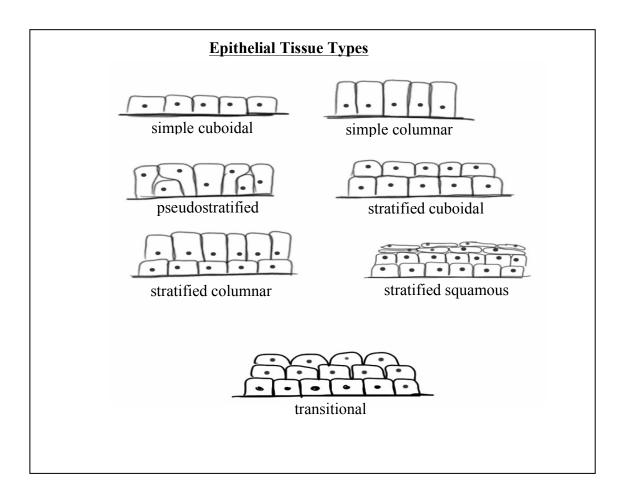

#### SIMPLE CUBOIDAL AND SIMPLE COLUMNAR EPITHELIA

#### Simple cuboidal epithelia

#### #50 Kidney, H&E

Examine the cuboidal epithelium that makes up the kidney tubules. Find the basement membrane and lumen of the tubules to help you determine the basal and apical membranes, respectively. Note that in some cases the lateral borders of cells are distinct while in many they are not. This is because they are highly interdigitated, a configuration that increases the surface area for transport across the cell membranes. This can be seen in electron micrographs of kidney tubules. Remember that each nucleus corresponds to one cell.

#### #107 Pancreas, Acid fuchsin and toluidine blue

Examine the epithelial cells. Note the basophilic structures that at the base of the cells are rough endoplasmic reticulum. At the apex of the cell, secretory granules appear as acidophilic structures. The contents of these granules are proteins, which are the precursors of digestive enzymes. Review the subcellular structures involved in protein synthesis.

#### Simple columnar epithelia

#### #115 Gall bladder, Human. H&E

Examine the lining of the gall bladder as an example of simple columnar epithelium. Be sure you locate regions where the epithelium is cut longitudinally to observe the simple columnar epithelium. Note the microvillous border that you identified in the previous lab. In tangential sections portions of cells in various planes of section may give the impression that the epithelium is stratified. Why do the nuclei appear at different levels in tangential sections?

#### **#101 Small Intestine (PAS and hematoxylin)**

Locate the epithelium with its microvillous border and PAS positive glycocalyx. The basal lamina is also PAS positive, but is not intensely stained. What is the basis for PAS stain?

#### **#102 Small intestine (Bodian/silver)**

This slide illustrates modifications found in the apical region of the columnar epithelium: the striated (microvillous) border and the junctional complex. In longitudinally sectioned cells, the junctional complex is seen as a dark dot of silver deposit at the apical lateral borders of the cells. In regions where the epithelium has been cut in cross or oblique section, the junctional complex has a belt-like appearance and can be seen to encircle the cells (hexagonal shape). Review the appearance of junctional complexes at the EM level in the electron micrograph in the lab.

In addition the Bodian silver stains secretory granules within enteroendocrine cells in the epithelium and the basal lamina.

What types of intercellular junctions are commonly found in epithelia?

#### **PSEUDOSTRATIFIED EPITHELIUM**

#### <u>#5 Trachea H&E</u>

Pseudostratified epithelium appears to be stratified as nuclei are seen at various levels. In fact all of the cells rest on the basal lamina, but not all of the cells have apices that reach the lumen. The cells that are confined to the base are stem cells that are the sources of the cells whose apices do reach the lumen.

Identify the two major types of cell that reach the lumen. What are their characteristics? What is responsible for the eosinophilic line at the apex of the majority of the cells? Note the position of the nuclei.

#### **STRATIFIED EPITHELIUM**

In this type of epithelium, there is a layer of cells that rests on the basal lamina and is the source of the upper layers of cells.

The types of stratified epithelia are named according to the shape of the cells at the free surface. These can be squamous, cuboidal, columnar or transitional (variously dome-shaped or flattened, depending on the functional state of the organ).

#### Stratified squamous keratinized epithelium

#### <u>#4 Skin, H&E</u>

The epithelium of the skin is known as the epidermis. Its superficial layer is squamous cells which are keratinized (cornified).

Note the multiple layers of the stratified squamous epithelial layer of the skin. As cells are displaced toward the skin surface their characteristics change. They ultimately die and are sloughed. This topmost keratinized layer stains dark pink and has no nuclei because the cells are dead.

For a full description of skin, refer to textbooks. There will be lectures on the skin at a later date in the course.

#### Stratified squamous nonkeratinized epithelium

#### #33 Esophagus, H&E.

The stratified squamous epithelium lining the esophagus is non-keratinized in humans, but keratinized in some other species. Which part of the slide image corresponds to the esophageal lumen?

#### TRANSITIONAL EPITHELIUM (UROTHELIUM)

#### **#54 Urinary Bladder, H&E**

This is a special, highly impermeable, type of stratified epithelium found only in the urinary tract. The surface cells change their shape depending upon the volume of the lumen. In this slide they are dome-shaped because the bladder is empty and is in the <u>contracted</u> state. Consult electron micrographs to understand the morphological changes that accompany expansion and contraction of the lumen.

#### **ELECTRON MICROGRAPHS**

Examine the electron micrographs so that you understand the ultrastructural equivalents of the structures you have seen on the slides.

#### REVIEW

Reviewing what you have learned in the first labs, be sure that you know the structural characteristics and functional significance of the following organelles and inclusions, and be able to identify them in light and/or electron micrographs:

nucleus, nucleolus, mitochondria, Golgi apparatus, lysosomes, ribosomes, endoplasmic reticulum (two types), microtubules, cilia, microvilli.

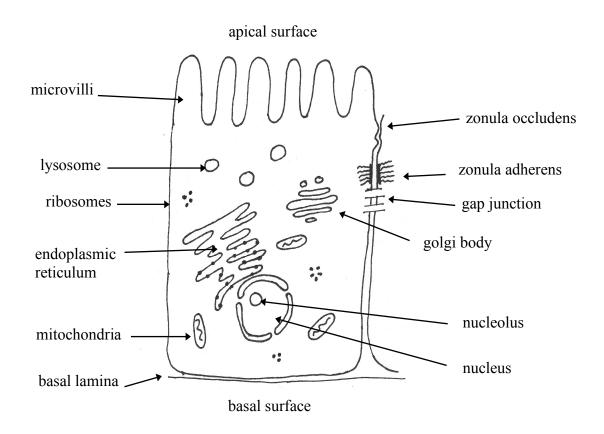

#### **NERVE**

#### Learning objectives:

- 1. Know the components of tissue in the central and peripheral nervous systems.
- 2. Understand the meaning of terms gray matter and white matter.
- 3. Relate nerve function to the properties of neurons and their cell processes: axons and dendrites.

The central nervous system (CNS) comprises: (1) nerve cells (<u>neuronal cell bodies</u>) and their <u>dendrites</u> and <u>axons</u> (both myelinated and unmyelinated), (2) supporting cells, the <u>neuroglia</u> (<u>oligodendroglia</u>, <u>astrocytes</u> and <u>microglia</u>), (3) the <u>dura</u>, <u>arachnoid</u>, <u>and pia</u>, and (4) blood vessels.

The peripheral nervous system (PNS) contains: (1) neurons (organized into clusters called <u>ganglia</u>), (2) supporting cells including <u>satellite cells</u> associated with the ganglionic neurons, (3) <u>Schwann cells</u> associated with axons and forming the myelin sheath, (4) connective tissue elements (endoneurium, perineurium and epineurium) and (5) blood vessels.

The neuron is the structural and functional unit of the nervous system. Neurons are highly polarized cells. The cell body contains the nucleus and synthetic apparatus. The highly branched <u>dendrites</u> are the receptive pole and <u>axons</u> are the transmitting pole. Note: Axons are often referred to as nerve fibers.

Each neuron contacts (<u>synapses</u>) on cell bodies, dendrites or axons of other neurons so that each neuron is a functional part of the interconnecting unit in the network of the entire nervous system. Neurons act as integrators, conductors and transmitters of coded information. Nervous tissue is characterized by its extreme specialization for excitability and conductivity.

The supporting cells are in intimate contact with the neurons and their processes in both the CNS and the PNS. Actually the entire surface of many neurons, with few exceptions (synapses and nerve endings), is enveloped and "insulated" from other tissues by processes of supporting cells. These cells are interposed between each neuron (with a few exceptions) and the blood capillaries and adjacent neurons.

The <u>meninges</u> (connective tissue elements) surround the central nervous system, capsules surround some sense organs and ganglia, and the <u>endo-, peri-, and epineurium</u> of peripheral nerves are also formed by connective tissue elements. Exchange of gases, nutrients, and metabolic products between the neurons and blood vessels takes place through these tissues. The microglia of the CNS and the histiocytes of the PNS are macrophages.

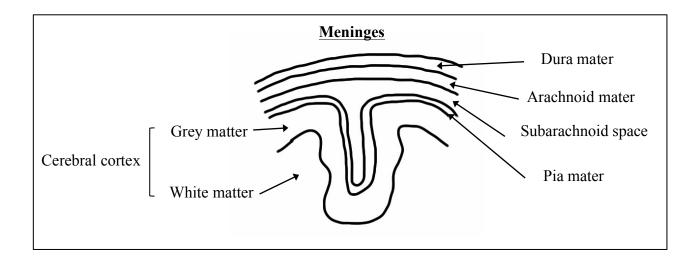

The detailed structure and function of the nervous system will be studied during the neurosciences course. The following class slides and electron micrographs will serve to acquaint you with nervous tissue as one of the four basic tissues.

#### **CENTRAL NERVOUS SYSTEM**

The central nervous system consists of the brain and spinal cord.

#### Spinal cord

#### #85 Spinal Cord, Cross section (Nissl stain)

At low power identify the centrally located butterfly or H-shaped arrangements of the <u>gray</u> <u>matter</u>. Identify the white and gray matter, and the dorsal (posterior) and ventral (anterior) horns of the gray matter. How is the structure of the dorsal side of the spinal cord different from the ventral side?

With medium magnification, identify the cell bodies of the large motor neurons in the anterior horn of the gray matter. Identify the basophilic <u>Nissl substance</u>. To what structures at the electron microscopic level do the Nissl bodies correspond?

Within the white matter, note the nuclei of glial cells (mostly oligodendroglia) and the cross sections of axons (unstained). The clear space surrounding each axon is occupied in life by the myelin sheath.

Note the meninges surrounding the spinal cord. What are the three layers of meninges? Is there anything inside the central canal?

#### #84 Spinal Cord, Cross Section (Cajal's silver)

At low power identify the centrally located butterfly-shaped arrangement of the <u>gray matter</u>. Within the gray matter, locate the <u>cell bodies</u> (perikarya) of neurons and the associated dendrites and axons. Surrounding the gray matter is the paler staining white matter and the supporting cells (oligodendroglia and others). In the gray matter, note the size and shape of the cell body (perikaryon) of the neurons, particularly those in the anterior (ventral) horn. With the Cajal technique, silver is precipitated on neurofilaments within neuronal cell bodies and their processes. In general, all of the cells and their processes are revealed by this technique. Note that in the gray matter most of the axons are oriented in the plane of the section. In contrast, most of the axons of the white matter are viewed in cross section, since the fibers are running to and from the brain and other segmental levels of the spinal cord. Note the surrounding meninges, and identify the central canal of the spinal cord.

#### Brain

#### #86 Cerebellum, H&E

Observe the pale staining branches of the central white matter (medulla), surrounded by a darkly stained cortex. Identify the outer, pale-staining <u>molecular</u> layer of the cerebellar cortex, and the inner, basophilic <u>granular</u> layer of the cortex. Both the molecular layer and granular layer constitute the gray matter. The molecular layer contains axons and dendrites, but relatively few neurons compared to the granular layer.

<u>A word of caution</u>: On these sections of the cerebellum, the cut surfaces may result in the exposure of the pale-staining medulla (white matter) at the surface of the section, where it

could be confused with the molecular layer of the cortex. Try to find a surface covered by the meninges, to insure that you are indeed looking at the cortical surface.

With medium power magnification, examine the junctional zone between the molecular and granular layers of the cortex. Note the large, flask- shaped cells aligned in a row; these are the cell bodies of <u>Purkinje cells</u>.

The basophilic nuclei of the granular layer, which superficially resemble lymphocyte nuclei, belong to granule cells. Axons of these cells (not visible with H&E) extend into the molecular layer and relay neural information to this layer.

#### **#108** Cerebral Cortex, Nissl Stain

At low magnification find the gray matter (cerebral cortex) and white matter, which in this stain can be identified by the rows of small oligodendrocyte and astrocyte nuclei between the unstained axons and their <u>myelin sheaths</u>. The cortex, itself, is divided into 6 layers, not all of which are clearly distinguishable in this slide. (Do not try to find all of them.) At higher power study the large <u>pyramidal cells</u>, which are prominent in deeper parts of the cortex. Study the nucleus, nucleolus, and Nissl substance. Note the similarity of the large pyramidal cells to the large motor neurons in the ventral horn of the spinal cord.

#### #111 Cerebral Cortex, Golgi, 100µm, Celloidin embedded

The Golgi procedure results in 1-2% of neurons impregnated with heavy metals. No one is sure why some but not all cells are stained. This preparation shows the detailed architecture of individual neurons. The thickness of the sections allows one to appreciate the space occupied by a neuron's dendritic tree.

#### PERIPHERAL NERVOUS SYSTEM

The peripheral nervous system is the nervous system other than the brain or spinal cord.

#### SYMPATHETIC AND PARASYMPATHETIC SYSTEMS

#### **#83 Thoracic Sympathetic Ganglion, H&E**

A peripheral ganglion is a collection of neuronal cell bodies located outside of the CNS. In general, each cell body is encapsulated by <u>satellite cells</u>. With medium power, identify the neuronal cell bodies and their eccentric nuclei with prominent nucleoli. Identify the encapsulating satellite cells.

Although no slide is suggested for study of a parasympathetic ganglion, these will be seen in many organs (e.g., tongue, pancreas, seminal vesicle). As in sympathetic ganglia, the neurons in parasympathetic ganglia are surrounded by satellite cells.

Preganglionic axons in both sympathetic and parasympathetic systems are myelinated while postganglionics are unmyelinated. What is the functional consequence of the location of parasympathetic neurons near the target organ?

#### **ENTERIC NERVOUS SYSTEM**

The enteric nervous system is the intrinsic innervation of the gastrointestinal tract. It is made up of ganglia and the nerves emanating from these neurons. It has the characteristics of the central nervous system in that there are glia, but there are no Schwann cells, fibroblasts or other connective tissue elements within the ganglia.

#### #39 Colon, (H&E, thin plastic section)

At low power distinguish the region of the epithelium and underlying connective tissue from the pink (acidophilic) region of the smooth muscle. The <u>myenteric plexus of Auerbach</u> is located between the two layers of smooth muscle. Locate neuronal cell bodies within the ganglia. What other types of cell would you expect to find in these ganglia?

#### PERIPHERAL NERVES

#### #80 Sciatic Nerve, 2 sections (Cajal)

In the longitudinal section, note the argyrophilic axons, many of which are surrounded by an "unstained" myelin sheath. The <u>neurilemmal sheath</u> (Schwann cell cytoplasm) is visible. Find some <u>nodes of Ranvier</u>. What is their role? In the cross section note the axon (black), which is surrounded in turn by a myelin sheath and its <u>Schwann cell</u> neurilemma (brown). Locate lightly myelinated and unmyelinated fibers. Speed of conduction is related to the diameter (including myelin sheath) of a nerve fiber.

#### #81 Sciatic Nerve, 2 sections (H&E)

Examine the longitudinal and cross-section and identify the connective tissue of the <u>perineurium</u>. Delicate reticular connective tissue, the <u>endoneurium</u> surrounds individual axons. The epineurium, which is dense irregularly arranged connective tissue, binds many nerve bundles. The <u>epineurium</u> is not present on these sections.

#### #113 Artery, vein and nerve, (H&E)

Identify the cross section of peripheral nerve. (The nervous tissue has shrunk within the perineurium during tissue processing.) Only some of the axons within the nerve have been cut in true cross section. What are the cells within the nerve whose nuclei are stained? Find a small nerve elsewhere in the tissue.

#### **ELECTRON MICROGRAPHS**

Examine the electron micrographs so that you understand the ultrastructural equivalents of the structures you have seen at the light microscopic level.

#### MUSCLE

#### Learning objectives:

- 1. Be able to distinguish the three types of muscle.
- 2. Be able to describe how they differ in structure and function.

Muscle is especially adapted for contractility and, to a lesser extent, for conductivity. Its function is performed by shortening, or attempting to shorten, its length. Muscle is composed of elongated cells that show a longitudinal polarity in the direction of contraction. Their shape and functional polarity render contraction maximally effective. The most important ability of these highly specialized cells is to transform chemically stored energy into mechanical work.

Muscles require a rich blood supply to provide nutrients and oxygen and to eliminate waste products. Blood vessels course in the associated connective tissue, which also serves to bind together the muscle cells and to provide a harness for them so that their pull may be exerted usefully. Nerves also accompany the blood vessels in the connective tissue.

The unit of muscle tissue is a <u>cell</u>, often referred to as a muscle <u>fiber</u>. The term "fiber" is used here in contrast to a connective tissue fiber, which is noncellular, and to a nerve fiber which is a cell process. Every muscle fiber is surrounded by a <u>basal lamina</u>. Its plasma membrane (which is not visible with the light microscope) is often called the <u>sarcolemma</u> and its cytoplasm is given a special name, <u>sarcoplasm</u>. Within the sarcoplasm are cytoplasmic contractile elements, the <u>myofilaments</u>.

Muscle tissue is almost exclusively of mesodermal origin, except the iris muscle of the eye and <u>myoepithelial cells</u> (modified smooth muscle cells, located between the glandular cells and the basement membrane of mammary, sweat, lacrimal, and some salivary glands), which are derived from ectoderm.

On both a structural and functional basis, muscle is classified as <u>smooth</u>, <u>skeletal</u> or <u>cardiac</u>. Skeletal and cardiac muscle fibers have a characteristic striated appearance due to the organization of myofilaments, which are aligned in register. In smooth muscle fibers the myofilaments are not arranged with regularity and so these cells are nonstriated.

#### SKELETAL MUSCLE

Skeletal muscle is composed of large, cylindrical, multinucleated cells. The most striking feature of skeletal muscle fibers is the presence of striations that are conspicuous in longitudinally sectioned fibers. The striations are due to the presence of <u>myofibrils</u>, which are cylindrical bundles of thick and thin myofilaments, organized into units of contraction called <u>sarcomeres</u>. The orderly arrangement of these repeating units within the myofibrils gives rise to the characteristic pattern of transverse banding.

#### **#15 Skeletal muscle (Phosphotungstic Acid – Hematoxylin, PTAH)**

Examine this PTAH-stained preparation at low power and note that the muscle fibers are grouped into bundles (or fascicles). The spaces between the bundles contain the <u>perimysium</u>, in which, under slightly higher magnification, orange-brown connective tissue fibers, adipose cells, blood vessels and nerves can be identified. Next, under moderately high magnification, examine the individual skeletal muscle <u>fibers</u>, which have been cut lengthwise and appear as solitary, long and relatively thick, strongly stained bands separated by a delicate loose connective tissue (<u>endomysium</u>). Under higher magnification note <u>myofibrillar cross-banding</u>

(alternating dark or <u>A bands</u> and light or <u>I bands</u>). Lastly, under highest power, look for additional markings, such as a thin <u>Z band</u> bisecting each I band and, in occasional fibers, a light <u>H band</u> within each A band. These distinctions can easily be made in TEMs (transmission electron micrographs). Note the shape and position of the pale-staining muscle nuclei, which should not be confused with the flattened, more elongate fibrocyte nuclei within the neighboring endo- or perimysium.

#### **#3 Muscle and tendon junction, H&E**

At low power examine bundles of skeletal muscle fibers and sheets of tendinous tissue (dense regular connective tissue). Under higher magnification, skeletal muscle fibers may be recognized by their cross-striations. In this preparation most tendinous tissue has a homogenous, almost glassy, appearance (this is a diagnostic feature). The cells of the tendon (fibroblasts or fibrocytes) occur in rows, squeezed between the thick collagenous fibers; only their flattened, rod-like basophilic nuclei show well. The zone of insertion of the skeletal muscle into the tendon is obvious, but higher resolution (with the electron microscope) is necessary to see the detailed structure of the junction.

Define a <u>sarcomere</u>. Be sure you know what the electron microscope has revealed about its fine structure. Know the structural changes that occur in a sarcomere during contraction and the theory that has evolved from electron microscopic studies to explain muscle contraction.

#### #116 Tongue, H&E

Observe numerous bundles (fascicles) of skeletal muscle fibers cut in different planes (this is a unique feature of the tongue). Identify the fatty connective tissue (perimysium), which surrounds each muscle bundle. From the perimysium partitions of loose connective tissue (endomysium) can be seen to penetrate into the bundle separating the individual muscle fibers. Under higher magnification, examine some skeletal muscle fibers in longitudinal section; striations may show poorly (if at all). Nuclei are clearly visible at the periphery of muscle fibers cut in cross-section; in fibers sectioned lengthwise, they may appear to occupy any position with respect to fiber breadth.

#### CARDIAC MUSCLE

Cardiac muscle is striated and contains centrally placed nuclei. Cardiac muscle cells are branched cylinders 85-100 micrometers long and 1.5 micrometers in diameter. Intercalated discs are found between cardiac myocytes.

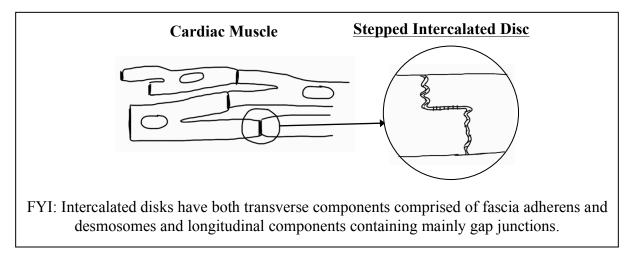

#### **#17 Heart, (Mallory-Azan)**

In this preparation, muscle fibers are stained **brown-pink**, collagenous fibers **bright blue**, and red blood cells **bright red**. Examination of the preparation with low power will reveal that cardiac muscle consists of cell columns or irregularly shaped cellular areas separated by a considerable amount of bright-blue connective tissue. Under higher power, the <u>endomysial</u> <u>connective tissue</u> can be seen to be rather plentiful and particularly rich in blood capillaries (which are readily identifiable by their erythrocytes). Where cardiac muscle fibers have been cut lengthwise, <u>identify: cross-striations</u>, <u>branching and anastomoses</u>, <u>darkly stained intercalated disks</u>, <u>ovoid nuclei (all of these are diagnostic features</u>). What is the <u>position of the nuclei</u>? Identify both straight and stepped or zigzag intercalated disks; do the myofibrils pass through them? In muscle fibers cut in cross-section, note the relatively large, <u>centrally located nucleus</u> with large amounts of <u>perinuclear sarcoplasm</u>; notice that some sections of fibers, lacking a nucleus, show a central mass of sarcoplasm. How can you distinguish cross sections of cardiac muscle fibers from those of skeletal muscle fibers?

#### **SMOOTH MUSCLE**

Smooth muscle is widely distributed in the body. It is found in the walls of ducts and blood and lymphatic vessels, as well as in the walls of the digestive, respiratory and urogenital tracts. It also occurs in the eye (iris and ciliary body), skin (arrector pili muscles of hairs), endocardium, scrotum, penis, perineum, nipple, and other sites. Smooth muscle fibers may be seen in the slides listed below. Always correlate the function of smooth muscle with the different organs and regions in which it is found.

#### #39 Colon, cross section, H&E

At low power one can easily distinguish the regions of the epithelium and connective tissue from that of the smooth muscle. Examine the outermost part of the pink acidophilic region and identify two layers of smooth muscle: an inner layer consisting of fibers which have been sectioned obliquely or longitudinally, and an outer layer of fibers cut in cross section. Under higher magnification, study the appearance of the smooth muscle fibers in both cross and longitudinal sections. Note that in longitudinal section: (1) the boundaries of individual fibers are indistinct; (2) adjacent fibers are grouped into sheets (or bundles) and within each sheet tend to overlap in a staggered fashion; (3) the nucleus is elongate (ovoid to cigar-shape) and lies midway of the fiber length; and (4) the cytoplasm is homogeneous and strongly acidophilic. Note also that in cross section: (1) the fibers appear as circular or polygonal disks; (2) the nucleus is centrally located and is included only in some of the larger disks. Try to find the thin layer of smooth muscle under the basophilic region (mucosa). This muscle is called the muscularis mucosae.

#### #66 Uterus progravid H&E

At low power identify the broad expanse of smooth muscle (the myometrium) (pink stain). With higher power note that fascicles of smooth muscle are arranged in various planes. There are numerous blood vessels within the myometrium. The larger muscular arteries when cut in cross section appear as swirls of smooth muscle.

NOTE: Smooth muscle can be confused easily with ordinary connective tissue. To differentiate between these two types of tissue, a stain such as Mallory trichrome can be used. With the Mallory stain collagenous fibers are blue and smooth muscle fibers are purple.

#### **OPTIONAL: #102** Guinea pig small intestine (Bodian/silver)

Find the two layers of smooth muscle. The basal lamina surrounding the muscle cells is stained with silver. Note that in the outer layer the muscle cells are cut in cross section. Examination of the silver-stained basal lamina at highest magnification reveals there are interruptions (i.e., the basal lamina is a dotted line). What is responsible for these discontinuities?

#### Comparison of skeletal and smooth muscle

#### #32 Esophagus, Middle third, H&E

This is a good slide for comparing the morphological characteristics of smooth and skeletal muscles in both cross and longitudinal section, because these two types of muscle lie side by side in some areas.

This is a portion of a transverse section through the wall of the esophagus at or near the junction of its upper and middle segments. For orientation purposes, identify the following successive layers in the esophageal wall: (1) an inner lining of non- keratinized stratified squamous epithelium; (2) an adjacent loose connective tissue layer; (3) <u>a layer formed by smooth muscle fibers</u> (which have been cut in <u>cross-section</u>); (4) a subjacent connective tissue layer in which lie large blood vessels; (5) <u>smooth and skeletal muscle</u>: fibers cut in longitudinal or oblique section, and an outer layer rich in adipose cells and blood vessels. Using higher magnification, examine the muscle layers and notice that, owing to the level of the esophagus at which the section was taken, the musculature is skeletal mixed with bundles of smooth muscle fibers. In the skeletal muscle, note the following: strong acidophilia and peripheral nuclei. In longitudinal sections identify cross-striations. In cross-section note: the skeletal muscle fibers appear as more or less rounded polygons separated by the <u>endomysium</u>; the nuclei are clearly visible at their periphery.

#### **ELECTRON MICROGRAPHS**

Examine the electron micrographs.

#### QUESTIONS

1. Why do smooth muscle fibers in cross section have different diameters and why do some of these fail to show nuclei?

2. Are myofibrils or sarcomeres present in smooth muscle fibers?

#### **CONNECTIVE TISSUE**

#### Learning objectives:

- 1. Know that cells, fibers and ground substance constitute connective tissue.
- 2. Be able to describe the relationship of these constituents, their structures and functions.
- 3. Learn the distribution of collagen types (Types I, II, III and IV) in the connective tissue types.

Connective tissue is comprised of cells, formed fibers and amorphous extracellular matrix (ground substance). Both the fibers and ground substance are secreted by the connective tissue cells that are interspersed and embedded in the matrix. Functions of the connective tissue are manifold. They include support and binding together of the other tissues; providing a medium for the passage of metabolites; serving as a storage site for lipids, water and electrolytes; aiding in protection against infection by an inflammatory reaction mediated by cells that have migrated into the connective tissue from the blood; and repair by the formation of scar tissue.

There are four main types or subdivisions of connective tissues:

- 1. Connective tissue proper
- 2. Cartilage
- 3. Bone and dentin
- 4. Blood and lymph

Connective tissues are derived from the embryonic connective tissue or <u>mesenchyme</u>. Mesenchyme is derived primarily from the mesodermal germ layer of the developing embryo, but the ectodermal neural crest is known to give rise to some mesenchymal cells (ecto-mesenchyme). See examples in subsequent lab (Cartilage, Bone and their development).

#### **CONNECTIVE TISSUE**

#### A CLASSIFICATION OF CONNECTIVE TISSUE

- A. Loose Connective Tissue
  - 1. Subcutaneous tissue, lamina propria.
- B. Specialized Connective Tissue
  - 1. Reticular connective tissue forms a supporting framework for spleen, lymph nodes, bone marrow, liver, glands, and striated muscle fibers.
  - 2. Adipose connective tissue a modification of reticular connective tissue, characterized by an extensive intracellular accumulation of lipid droplets.
- C. Dense, Irregular Connective Tissue
  - 1. Predominantly collagenous dermis, capsule of spleen and other organs, such as the prostate gland.
  - 2. Predominantly elastic for example, the elastic membrane of large arteries.
- D. Dense, Regular Connective Tissue
  - 1. Collagenous tendons, most ligaments, cornea
  - 2. Elastic elastic ligaments (ligamentum nuchae flavate and interspinous ligaments), true vocal cords
- E. Mesenchyme (Embryonic Connective Tissue)

Primitive connective tissue that contains precursors for connective tissue as well as other tissue types.

#### LOOSE CONNECTIVE TISSUE

This form of connective tissue has the largest number of cells per unit volume of extracellular matrix. The large number of cells frequently makes it difficult to distinguish the fibrous component without the use of special stains.

The fibers in the matrix have a loose and irregular arrangement, and they consist of collagenous, elastic, or reticular fibers. <u>Fibroblasts</u> and <u>macrophages</u> are the most common cells in loose connective tissue, but mast cells, plasma cells, neutrophils and fat cells may also be found.

#### <u>#39 Colon. H&E.</u>

Examine the scanned image at low power, and note that one surface is indented by pits that are lined by columnar epithelial cells. Immediately beneath these cells is the <u>loose connective</u> tissue called <u>lamina propria</u>.

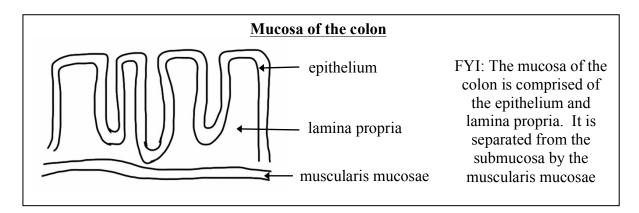

#### **RETICULAR CONNECTIVE TISSUE**

Reticular tissue, a type of loose connective tissue in which reticular fibers are the most prominent fibrous component, forms the supporting framework of the lymphoid organs (lymph nodes, spleen, tonsils), bone marrow and liver. Reticular fibers (type III collagen) are too thin to stain in ordinary histological preparations, but they are readily demonstrated by techniques involving the reduction of silver from silver nitrate by the glycosaminoglycan surface coat.

#### #22 Lymph Node, ( Silver Stain)

Identify the outer, <u>collagenous connective tissue capsule</u> surrounding the lymph node and the trabeculae, which are projections of the capsule that penetrate into the interior of the node. These fibers (type I collagen) are colored red-brown by the counterstain Azo-carmine. The black, silver-stained <u>reticular fibers</u> form the supporting framework for the cortical nodules. The lymphocytes, which are located within the interstices of this framework, are not well seen in this slide. The organization of lymph nodes will be studied in a future laboratory.

#### ADIPOSE CONNECTIVE TISSUE White (unilocular) adipose tissue

#### #46 Skin, scalp, H&E

Lying deep to the dermis is the loose subcutaneous connective tissue layer (superficial fascia). The subcutaneous connective tissue may be composed largely of adipose tissue. The epithelium (epidermis) and dense, irregularly arranged connective tissue appear deeply stained. The adipose connective is the palely stained region. At higher magnification observe that the intracytoplasmic lipid has been extracted from the fat cells during the histological preparation of the tissue. The thin peripheral ring of cytoplasm and the flattened peripheral nucleus, coupled with the large central vacuole results in the "signet ring" appearance of fat cells. In white fat each cell contains a single fat droplet (unilocular).

#### White (unilocular) adipose tissue and brown (multilocular) adipose tissue

#### **#16 Aorta, Cross Section**

In the connective tissue surrounding the aorta, note the presence of both white and brown adipose cells. At higher magnification observe the white fat in which each cell contains a single fat droplet (unilocular). In brown fat cells the lipid is accumulated in droplets, giving the cells a <u>multilocular</u> appearance. Where is the majority of brown fat found in humans?

#### **DENSE, IRREGULAR CONNECTIVE TISSUE**

In this connective tissue collagenous fibers predominate.

#### #4 Skin, (H&E)

Under the stratified squamous epithelium examined earlier is the dense irregular connective tissue of the <u>dermis</u>. Its thick collagenous (type I) bundles stain intensely with eosin and can be seen to course in various directions.

#### **#70 Breast, Inactive (H&E)**

Find the regions with containing ductal tissue at low power. Immediately surrounding the lining cells is a very small zone of pale-staining loose areolar connective tissue. Outside of this, there is a large zone of acidophilic dense irregularly arranged connective tissue. Clumps of white adipose tissue are scattered throughout the stroma of the mammary gland.

#### DENSE, REGULAR CONNECTIVE TISSUE

#### Collagenous

#### #3 Muscle and Tendon, (H&E)

The thick, collagenous bundles of the <u>tendon</u> run parallel to each other, slight waviness of the tissue is due to fixation. Rows of fibroblasts with heterochromatic nuclei are aligned between the collagenous bundles. Compare the appearance of the collagen bundles (Type I collagen) and fibroblasts with that of the skeletal muscle fibers on the same section.

#### #11 Bone, rib (H&E)

Find the regions of the dense fibrous regularly arranged connective tissue (tendon). Collagen is stained pink and can be distinguished from skeletal muscle that is stained purple. Note the fibroblasts aligned along the collagen fibers in the tendon. These are flattened cells with heterochromatic nuclei.

#### Elastic

#### **#20** Aorta, (Elastin stain)

The fibers are predominantly elastic rather than collagenous. Elastic fibers stain reddish-brown to black and form prominent fenestrated, elastic sheets in the aorta. The elastic tissue in the aorta is made by smooth muscle cells.

#### **ELECTRON MICROGRAPHS**

Examine the electron micrographs.

| Main characteristics of the different collagen types. Junqueira , 8th ed., p. 94 |   |  |  |  |  |   |  |  |
|--|---|--|--|--|--|---|--|--|
| Collagen<br>Type   | Tissue<br>Distribution  | Optical<br>Microscopy  | Ultrastructure   | Site of Synthesis  | Interaction with<br>Glycosamino-<br>glycans                              | Main Function   |  |  |
|  | Dermis, bone,<br>tendon, dentin,<br>fascias, sclera,<br>organ capsules,<br>fibrous cartilage. | Closely packed,<br>thick, nonargyro-<br>philic, strongly<br>birefringent<br>yellow or red<br>fibers. Collagen<br>fibers. | Densely packed<br>thick fibrils with<br>marked variation<br>in diameter.           | Fibroblast,<br>osteoblast,<br>odontoblast,<br>chondroblast.                        | Low level of<br>interaction,<br>mainly with<br>dermatan sulfate.         | Resistance to tension.                                |  |  |
|  | Hyaline and elas-<br>tic cartilages.  | Loose,<br>collagenous<br>network visible<br>only with<br>picro-Sirius<br>stain and<br>polarization<br>microscopy.        | No fibers: very<br>thin fibrils<br>embedded in<br>abundant<br>ground<br>substance. | Chondroblast.  | High level of<br>interaction,<br>mainly with<br>chondroitin<br>sulfates. | Resistance to<br>intermittent<br>pressure.            |  |  |
| <b></b>  | Smooth muscle,<br>endoneurium,<br>arteries, uterus,<br>liver, spleen,<br>kidney, lung.        | Loose network<br>of thin,<br>argyrophilic,<br>weakly<br>birefringent<br>greenish fibers.<br>Reticular fibers.            | Loosely packed<br>thin fibrils with<br>more uniform<br>diameters.                  | Smooth muscle,<br>fibroblast,<br>reticular cells,<br>Schwann cells,<br>hepatocyte. | Intermediate level<br>of interaction,<br>mainly with<br>heparan sulfate. | Structural<br>maintenance in<br>expansible<br>organs. |  |  |
| IV   | Epithelial and<br>endothelial basal<br>laminae and<br>basement<br>membranes.                  | Thin, amorphous,<br>weakly<br>birefringent<br>membrane.  | Neither fibers<br>nor fibrils<br>detected.   | Endothelial and<br>epithelial cells,<br>muscle cells, and<br>Schwann cells.        | Interaction with heparan sulfate.  | Support and filtration.                               |  |  |

#### QUESTIONS

- 1. Are reticular fibers distinguishable in tissue stained with H&E?
- 2. Why do adipocytes appear empty?

#### **CARTILAGE, BONE, BONE DEVELOPMENT**

#### Learning objectives:

- 1. Describe the components and organization of cartilage and bone.
- 2. Relate the structure of bone and cartilage to their function.
- 3. Understand the differences between the development and growth of cartilage and bone.
- 4. Describe the processes of intramembranous bone development and endochondral ossification.

#### CARTILAGE

Cartilage is a specialized type of connective tissue whose unique combination of rigidity, elasticity, and resilience is due primarily to the special properties of its <u>matrix</u>. As in other connective tissues, its matrix is composed of <u>fibers</u> (collagenous or elastic) and a <u>ground</u> <u>substance</u> that is rich in <u>extracellular glycosaminoglycans</u> (particularly the <u>chondroitin</u> <u>sulfates</u>). Cartilage is avascular, but its matrix is permeable to nutrients and waste products.

Cartilage is the primary skeletal tissue of the fetus, and it serves as a <u>model</u> for the development of <u>endochrondral bone</u>. In the adult cartilage forms the <u>articular surfaces</u> of joints, the skeleton of the external ear, the septum of the nose, supporting rings and plates of the trachea and bronchi, and intervertebral discs. Three types of cartilage are found in the adult, hyaline, elastic, and fibrocartilage. These are classified according to the predominant component of their <u>extracellular matrix</u>. As in other connective tissue classifications, there are gradations between these basic types.

#### HYALINE CARTILAGE

#### <u>#5 Trachea (H&E)</u>

At low power, locate the incomplete rings of hyaline cartilage in the wall of the trachea. At higher magnification observe that a <u>perichondrium</u> surrounds the cartilage; this merges with the cartilage on one side and with the surrounding connective tissue of the other side. Blood vessels within the perichondrium provide the blood supply for the avascular cartilage. <u>Chondroblasts</u> are cells adjacent to the perichondrium and recently derived from it. They are not yet completely embedded in the matrix. Mature cartilage cells or <u>chondrocytes</u> are surrounded by matrix and lie within spaces called lacunae. In life the chondrocytes completely fill the <u>lacunae</u>.

Note that the cartilage <u>matrix</u> is relatively homogeneous and basophilic. This is due to the masking of the collagen fibers by the high concentration of the glycosaminoglycans in the ground substance.

#### ELASTIC CARTILAGE

#### <u>#6 External Ear (Elastin Stain)</u>

Elastic cartilage provides support with flexibility. The general organization of this type of cartilage is similar to that of hyaline cartilage, except that <u>elastic fibers</u> predominate over collagen fibers in the matrix. Elastic fibers are stained specifically (black) by the Weigert's stain. Where else does elastic cartilage occur in the body?

#### FIBROCARTILAGE

Fibrocartilage can be considered as a transitional type of tissue, between hyaline cartilage and dense collagenous connective tissue, and it occurs in regions where support and great <u>tensile</u> <u>strength</u> are desirable.

#### **QUESTIONS:**

- 1. What are the mechanisms of cartilage growth?
- 2. Are blood vessels found in cartilage and how does this relate to the nutrition of cartilage?

#### BONE

Bone is a <u>calcified</u> connective tissue, and like other connective tissues, it consists of cells, fibers, and ground substance. The deposition of inorganic <u>calcium phosphate</u> salts as <u>hydroxyapatite</u> crystals within its matrix is a distinguishing characteristic of bone. This renders it structurally rigid. In addition, bone functions as a homeostatic reservoir of calcium and phosphate ions, and it encloses the hematopoietic elements of the bone marrow.

There are two types of <u>mature bone - compact (lamellar)</u> and <u>spongy (trabecular or cancellous)</u>. Compact bone is characterized by the regularity of its collagen fibers. Spongy bone consists of a lattice of branching bony spicules, known as trabeculae, which in some regions are surrounded by bone marrow. When the trabeculae are sufficiently thick, they may contain osteons (see description below).

<u>Immature (woven)</u> bone (see below in "bone development") is the first bone laid down in prenatal life or in the repair of bone fractures. In this type of bone, the matrix immediately surrounding the osteoblast is called osteoid and is <u>not mineralized</u>. Immature bone is characterized by irregularly arranged, interwoven collagenous fibers within a matrix containing proteoglycans.

#### Do not confuse the term spongy (a type of mature bone) and woven (immature bone).

Because of its calcified matrix, bone presents difficulties in its preparation for microscopic study. There are two basic techniques for studying bone with the light microscope, and both of these types of preparations must be studied to appreciate the organic and inorganic components of bone. (1) Bone may be <u>decalcified</u> by acid solutions prior to embedding and sectioning. This permits study of the cells and organic matrix of the bone. (2) To study the lamellar and canalicular pattern of the calcified matrix, it is necessary to grind down dried bone that has not been decalcified to a thickness that permits the microscope light to be transmitted ("ground bone").

#### **GROUND BONE**

#### **#9 Dried Bone, Shaft of Tibia**

Cross and longitudinal sections (unstained). Use the illustrations in your textbook as a guide and identify the following structures.

<u>Haversian Systems</u> (osteons) are distinctive structural units of compact bone that reflect the developmental and nutritive pattern of its lamellar configuration. Haversian systems consist of an axial <u>Haversian canals</u> containing blood vessels and nerves surrounded by concentric <u>lamellae</u> of bone. <u>Lacunae</u> lie between or within the lamellae, and in life these lacunae are occupied by osteocytes. Lacunae are connected with each other, and ultimately with the

perivascular spaces of the Haversian canal, by radially directed <u>canaliculi</u>. Like the empty lacunae, the canaliculi are dark by transmitted light. This communicating system of canaliculi is essential for exchange of gases and metabolites between the osteocytes and the perivascular spaces of the Haversian canal. <u>Volkmann's canals</u> are larger in diameter than Haversian canals and run perpendicularly to them.

<u>Interstitial lamellae</u> lie between the more distinct Haversian systems; these are the remnants of earlier Haversian systems that have been partially resorbed during bone remodeling.

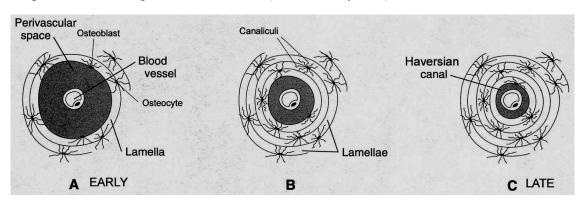

#### Depiction of development of an osteon (Haversian system)

#### **DECALCIFIED BONE**

#### #11 Rib, Cross Section. (H&E).

Surrounding the sectioned rib are bundles of skeletal muscle, tendon, nerves and blood vessels. Note the gradation of the surrounding connective tissue with the <u>periosteum</u> and the increased cellularity of the periosteum. The <u>reversal lines</u> (also known as cementing lines) that delimit the Haversian systems may appear refractile or slightly basophilic. What accounts for this basophilia? Trabeculae of bone extend into and partially subdivide the <u>marrow cavity</u>, which contains hematopoietic bone marrow. Bone marrow will be studied in more detail in a later lab.

#### #8 Rib and Cartilage, (H&E)

This slide demonstrates periosteum, which has dense cortical bone on the surface (better illustrated in the preceding slide) and spongy bone centrally. <u>Osteoblasts</u> are prominent on the surface of the bony trabeculae. <u>Osteoclasts</u> (multinucleated giant cells with acidophilic cytoplasm, related to the process of bone resorption) may also be seen near the osteochondral junction. Calcifying cartilage and rows of <u>hyaline cartilage</u> cells are present and extend into the cartilage of the proximal end of rib. Around the rib section, skeletal muscle and tendon are present.

#### QUESTIONS

- 1. What structures are found within Haversian canals?
- 2. Is the osseous lamella adjacent to the Haversian canal the youngest or the oldest lamella of a particular osteon?

Be sure you know how cartilage and bone differ morphologically, functionally, and with respect to blood supply.

#### **BONE DEVELOPMENT**

The process by which bone is formed is termed osteogenesis or ossification. Bone is never formed as a primary tissue, it always replaces a preexisting support tissue. There are two types of bone formation: intramembranous and endochondral ossification.

#### INTRAMEMBRANOUS OSSIFICATION

In intramembranous ossification, bone develops <u>directly on or within membrane</u> formed by mesenchyme. This, like all bone growth, is <u>appositional</u>. This process can be studied best in the irregular bones of the face and the flat bones of the skull.

#### #94 Parietal bones, Human fetuses, 3.5 and 6.5 mos. –Decalcified

At low power note the appearance of the developing bone as well as the total absence of cartilage. (In the bone from the older fetus, scalp is present in which numerous hair follicles can be seen.) Note the connective tissue has begun to condense as a <u>fibrous periosteum</u> on either side of the <u>anastomosing trabeculae</u> of the growing bone. The trabeculae surround large spaces (primitive marrow cavities) containing embryonic connective tissue, thin-walled blood vessels and nerves. In active regions, a unicellular row of <u>osteoblasts</u> (each with an eccentric nucleus and strongly basophilic cytoplasm) lines the surface of the trabeculae. <u>Osteoclasts may</u> be seen to occupy shallow pits in the bone (<u>Howship's lacunae</u>). Within the trabeculae, notice <u>osteocytes</u> in their <u>lacunae</u> and the <u>woven</u> bone matrix, which, unlike that of mature bone, is unevenly stained pink and exhibits a patchy basophilia. The acidophilic collagenous fibers embedded in the matrix tend to be obscured by the matrix. At these stages the matrix is not calcified (i.e., contains no calcium phosphate salts). This uncalcified early bone is termed the <u>osteoid</u>. Later, minerals are deposited as minute <u>hydroxyapatite crystals</u> (calcium phosphate salts) in close association with the collagenous fibers to form a solid rigid matrix.

#### ENDOCHONDRAL OSSIFICATION

Endochondral ossification involves the <u>replacement of a cartilage model by bone</u>. This ossification process can be studied in the <u>long bones</u>, such as the bones of the limbs. In a typical adult long bone, one can distinguish grossly a cylindrical <u>shaft</u> or <u>diaphysis</u> of compact bone (with a central <u>marrow cavity</u>) and, at the ends of the shaft, the <u>epiphyses</u>, each consisting of spongy bone covered by a thin peripheral shell of compact bone. In the growing long bone, the epiphysis and the diaphysis are united by a transitional zone called the <u>metaphysis</u>.

Events in development of long bone:

- 1.) A hollow cylinder called the <u>periosteal collar forms through intramembranous</u> ossification around the middle of the cartilage model. The periosteal (bone) collar causes the underlying cartilage cells to begin to degenerate and die.
- 2.) The <u>primary center</u> of ossification begins by calcification of matrix of the diaphysis and eroding by blood vessels. These blood vessels bring osteoprogenitor cells with them when they penetrate the bone collar.
- 3.) The osteoprogentior cells differentiate into osteoblasts and begin depositing matrix, forming spicules.
- 4.) <u>Secondary centers</u> of ossification begin in the epiphysis at each end with invasion by blood vessels

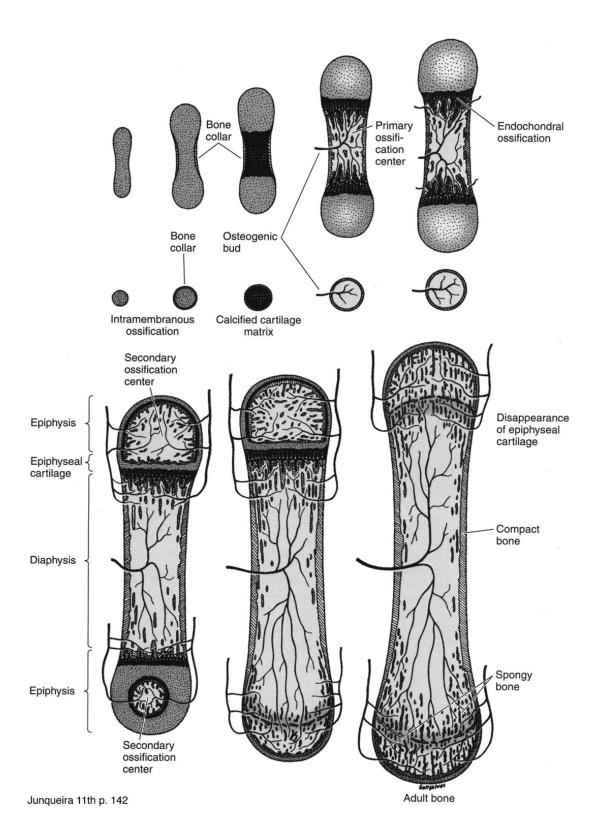

#### 

Growth at the epiphyseal plate:

Passing from the articular end of the cartilage toward the ossification center of the diaphysis, the following zones are encountered in succession in the growth plate:

- 1.) <u>zone of reserve cells</u>: A thin layer (3-6 cells wide) of small, randomly oriented chondrocytes adjacent to the bony trabeculae on the articular side of the growth plate.
- 2.) <u>zone of proliferation</u>: Chrondrocytes are stacked in prominent rows and the cartilage matrix becomes more basophilic in this zone. Mitotic figures are present and the axis of the mitotic figure usually is perpendicular to that of the row of chondrocytes.
- 4.) zone of hypertrophy: Chrondrocytes and their lacunae increase in size.
- 5.) <u>zone of calcification</u>: Deposition of minerals in the matrix surrounding the enlarged lacunae causing cell death.
- 6.) <u>zone of ossification</u>: Osteoblasts deposit bone matrix on the exposed plates of calcified cartilage.
- 7.) <u>zone of resorption</u>: Osteoclasts absorb the oldest ends of the bone spicules. Note the high vascular density in this area: one capillary loop for each chondrocytic column. Narrow partitions of calcified cartilage are left behind as the bone grows in length.

#### #97 Finger, human, 2 mos. (H&E)

This is a longitudinal section cut through an interphalangeal joint. Locate the ends of two long bones participating in the joint and identify the <u>articular cartilage</u>, Identify the <u>epiphyseal disk</u>, the <u>metaphysis</u>, the <u>marrow cavity</u>, and the <u>diaphyseal bone</u>. In the epiphyses where growth in length is occurring, note the zones of reserve cells, proliferation, maturation, hypertrophy, calcification, ossification and resorption. What structure in mature bone is created by the zone of resportion?

Each of these bones has a primary center of ossification. The zone of endochondral ossification spreads from the <u>primary ossification center</u> toward the ends of the cartilage. These slides do not show <u>secondary ossification centers</u>.

Note the bone of the diaphysis. Recall that this bone is growing in width by apposition and remodeling along the periosteum and the endosteum. In the marrow cavity note the bony spicules with calcified cartilage cores.

#### **#96 Epiphyseal growth plate, (H&E)**

As the primary ossification center of the diaphysis advances toward the epiphyses, each epiphyseal cartilage continues to grow and the whole cartilage model increases in length. This increase in length, along with the extension of the primary ossification center, results in a sequence of changes in the chondrocytes of the epiphyses, which is similar to, but more extensive than, that described for the establishment of the primary center.

In the epiphyseal growth plate, observe the zones of reserve cells, proliferation, maturation, hypertrophy, calcification, ossification and resorption.

#### #95 Finger, monkey, 4 mos. H&E.

Secondary ossification centers have developed in the epiphyses. Enlargement of the epiphysis occurs by growth of the articular cartilage. When growth ceases, the epiphyseal disk is entirely replaced by spongy bone and marrow ("closure of the epiphyses"), resulting in a visible epiphyseal line.

This slide includes a diarthrodial joint. In synovial or diarthrodial joints, articular cartilage caps the ends of the bones, which are kept apart by a synovial cavity filled with synovial fluid. The articulation is enclosed by a dense fibrous capsule which is continuous with the periosteum over the bones. Internal to this is the synovium, a secretory membrane formed by a layer of collagenous fibers interspersed with flattened fibroblasts (synovial cells). This membrane is commonly thrown into folds (synovial villi) that project into the synovial cavity.

#### **ELECTRON MICROGRAPHS**

#### **QUESTIONS**

1. What are the differences between intramembranous ossification and endochondral ossification?

#### **CARDIOVASCULAR SYSTEM**

#### Learning objectives:

- 1. Understand the structure of the heart and its conducting system.
- 2. Know the components of the vascular wall and how these differ among the types of blood vessels.

The cardiovascular system is composed of the <u>heart</u> and a continuous system of <u>blood vessels</u>. The cardiovascular system and the <u>lymphatic vessels</u> together form the <u>circulatory system</u>. An <u>endothelium</u> (a single cell layer) lines the circulatory system and there are important histological differences in the composition of the <u>tunics</u> or layers that comprise the remaining wall of the various components of this system. The system consists of the heart, arteries, arterioles, capillaries, venules, veins, and lymphatic vessels.

#### THE HEART

Illustrations of the heart in your gross anatomy textbook or atlas will help you to orient your slide and to locate the atrium, ventricle and mitral valve.

#### #17 Heart, Monkey, Sagittal Section (Mallory-Azan)

The <u>epicardium</u> in the region of the atrium contains fatty connective tissue and vessels of the <u>coronary</u> circulation. This can be seen by gross inspection of the slide, and it serves as a landmark for microscopic study. Note the blue-staining collagen fibers of the <u>fibrous trigone</u> between the atrium and ventricle. The distribution of blue-staining collagen fibers reveals the fascicle organization of the <u>myocardium</u>. In areas where muscle fascicles are longitudinally sectioned, one can see intercalated discs that appear as red-staining bars or step-like lines perpendicular to the long axis of the fiber. Is the myocardium thicker in the atrium or ventricle? Why?

The heart valves are extensions of the <u>endocardium</u>. They contain a connective tissue core and an endothelium on their free surface. The structure of the arteries and veins of the coronary circulation should also be studied.

#### **#19 Heart, Ventricle, Calf (PTAH Stain)**

<u>Purkinje fibers</u> are branches of the <u>impulse conducting system</u> of the heart; in particular, they are branches of the A-V bundle of His. Purkinje fibers are hypertrophied <u>cardiac muscle fibers</u> that are specialized for conducting an impulse rather than for contraction. They contain one or two nuclei, centrally situated in a pale staining mass of <u>sarcoplasm</u> that is rich in mitochondria and glycogen. The Purkinje fibers of the cow are especially large, and are excellent for the study of the conducting system. Individual muscle fibers are grouped in fascicles that are sectioned in both cross and longitudinal section. The fascicles are bounded by collagenous connective tissue containing blood vessels of the coronary circulation, sympathetic and parasympathetic nerve fibers, and terminal branches of the <u>A-V bundle of His</u>. Major branches of the A-V bundle lie outside the <u>myocardium</u> in the subendocardium, as seen on the right side of this slide. Purkinje fibers in the myocardium are <u>encapsulated</u> by connective tissue except in areas where the terminal branches merge into muscle fascicles. This is seen in favorable longitudinal sections as a point where the Purkinje fibers become smaller, more densely stained and become indistinguishable from fascicles of muscle fibers.

#### **BLOOD VESSELS**

Vessels of both the arterial and venous system are classified on the basis of their size, and by the nature and abundance of the tissue composing their tunics. You should be able to distinguish between arteries and veins and to recognize capillaries. Remember that red blood cells are often visible in the lumen of blood vessels, however they will not be present in every lumen due to preparation of the slides. Do not depend on red blood cells when identifying blood vessels.

Larger vessels have a common structural plan in that they are composed of three concentric coats or tunics. These are:

- 1. <u>Tunica intima</u>. This consists of the endothelial lining and its basement membrane, and a delicate layer of loose subendothelial connective tissue. The endothelial lining is diagnostic in distinguishing blood vessels. The nuclei of the simple squamous epithelial cells (endothelium) protrude into the lumen of the vessel and the cytoplasm is highly attenuated. In <u>arteries</u> and <u>arterioles</u>, the <u>outer margin</u> of the <u>tunica intima</u> is delimited by an internal elastic membrane.
- 2. <u>Tunica media</u>. This layer is composed predominantly of circularly arranged <u>smooth</u> <u>muscle</u> fibers, and there may be a variable amount of reticular and elastic fibers.
- 3. <u>Tunica adventitia</u>. This coat consists predominantly of fibroelastic connective tissue whose fibers generally occur in a longitudinal array. In larger <u>muscular arteries</u>, there is frequently an <u>external elastic membrane</u> separating the tunica adventitia from the tunica media.

#### **DISTINGUISHING FEATURES**

- 1. <u>Arteries</u>. An internal elastic membrane is always present (although it is less distinctive in large elastic arteries). The tunica media is the thickest tunic; it is predominantly muscular in arterioles and most arteries, and it is predominantly elastic in the largest arteries (the so-called <u>elastic arteries</u> such as the aorta and the common carotid). The tunica adventitia is relatively thin.
- 2. <u>Veins</u>. An internal elastic membrane is absent. The tunica media is relatively thin. The tunica adventitia is the thickest tunic and there is no external elastic membrane.
- 3. An artery and vein frequently run together, and this facilitates their comparison. A useful generalization is that the artery has a relatively thick wall and a small lumen, whereas a vein has a relatively thin wall and a broad lumen.
- 4. <u>Arterioles</u> and small arteries exhibit a distinctive arrangement of endothelial cells and smooth muscle fibers in their walls. The endothelial cells are oriented longitudinally, whereas the smooth muscle fibers in the adjacent tunica media are wrapped around these vessels in a circular fashion. This gives rise to a regular pattern of nuclear orientation that is lacking in the companion venous vessels. An arteriole usually has only one layer of smooth muscle and not more than two.
- 5. <u>Capillaries</u> are the easiest vessels to define (but not to find); they consist of an endothelial layer and its underlying basal lamina. There may also be an associated <u>pericyte</u> within the basal lamina of the endothelial cell. They are classified on the basis of their "leakiness" as:
  - 1. continuous (e.g., muscle, central nervous system, lungs)
  - 2. fenestrated (e.g., endocrine glands, intestinal tract, gall bladder)
  - 3. discontinuous or sinusoidal (e.g., spleen, bone marrow, liver)

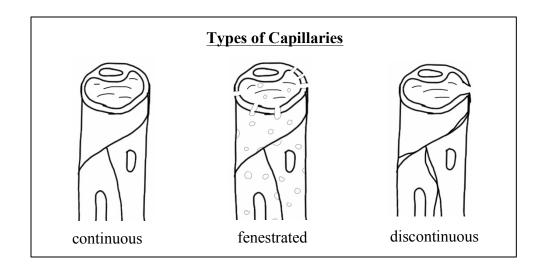

Use electron micrographs to compare the structure of various types of capillaries. (See illustrations on front cover and inside back page.)

#### The Aorta

The sections on these slides are stained to demonstrate elastin, collagen and the cellular organization of the aorta. The aorta is an <u>elastic artery</u> which has a relatively thick <u>tunica</u> <u>intima</u> bounded by endothelium and the internal elastic membrane. The internal elastic membrane, however, is less obvious here than in the smaller <u>muscular arteries</u>. In the <u>tunica</u> <u>intima</u> smooth muscle cells run parallel to the long axis of the aorta while in the tunica media smooth muscle is spirally arranged. Within the tunica media the distribution of elastin in the elastic laminae is revealed as red-staining or black-staining material by the elastin stain. Elastin is not stained in the Masson preparations, but can still be seen as clear, refractile material surrounded by blue-staining collagen fibers. Both elastin and collagen are produced by smooth muscle cells, which are the only cell type within the tunica media.

#### #16 Aorta, Rhesus monkey, Cross Section

#### #20 Aorta, Cross Section (Elastin Stain)

In slides #16 and #20 the blood vessels of the aorta, <u>the vasa vasorum</u>, should be identified in the <u>tunica adventitia</u>.

In addition to locating blood vessels, also observe the numerous sectioned nerves and adipose tissue. Note the presence of brown fat cells with their multilocular appearance.

#### **Arteries and Veins**

Medium and small size arteries and veins occur in most of your slides, and they will be seen during the study of every tissue and organ. The following slides are particularly useful for distinguishing arteries and veins.

#### #113 Artery, vein, nerve, (H&E)

Locate the cross section of the muscular artery, which can be identified by its thick wall and the scalloped luminal surface. The major component of the wall of the artery is spirally arranged smooth muscle (therefore seen here in longitudinal section). Examine the smooth muscle cells at high power. Note that the nuclei are elongated and that due to contraction of the vessel wall, some of them appear corkscrew shaped. The nuclei are relatively euchromatic (as compared to those of fibroblasts in the adventitia of the vessel). The smooth muscle cells, in addition to contracting to control the diameter of the vessel, also produce collagen and elastic fiber components of the muscular part of the vessel wall.

Identify: large and small veins and venules, large and small arteries and arterioles. Compare the tunica media and the tunica adventitia in these vessel types. Note that in arteries and arterioles there is an internal elastic membrane. This appears wavy due to the contraction of the smooth muscle that underlies it. Identify capillaries and know their distinguishing characteristics.

Use any (or all) following slides to distinguish arteries, arterioles, veins and capillaries.

#### # 117 Small Intestine

#### <u>#4 Skin</u>

Do not confuse small blood vessels with ducts of sweat glands. The blood vessels can be distinguished by the protruding nuclei of the endothelial cells, whereas the sweat ducts are lined by stratified cuboidal epithelium.

#### <u>#50 Kidney</u>

Capillaries can easily be distinguished in the white fat in the renal pelvis.

#### **ELECTRON MICROGRAPHS**

Examine the electron micrographs.

#### QUESTIONS

1. What are the three layers of the heart?

2. Examine the drawings on the front and the back of this manual. What types of capillaries are these? Where might such capillaries be found?

# **BLOOD, HEMATOPOIESIS & BONE MARROW**

#### Learning objectives:

- 1. In Wright's stained blood smear:
  - a. recognize red cell morphology.
  - b. distinguish types of leukocytes.
  - c. be aware of the presence of platelets.
- 2. In smear of bone marrow:
  - a. recognize stages of erythropoiesis.
  - b. recognize stages of granulopoiesis.
  - c. identify megakaryocytes.
- 3. In section of bone marrow:
  - a. Understand the structure of the tissue.
  - b. Recognize megakaryocytes.
  - c. Be aware of the presence of fat.

#### BLOOD

The study of normal and pathologic blood development is based on the examination of stained smears of peripheral blood and bone marrow and sections of lymphoid tissue of the thymus, spleen, lymph nodes and lymphoid infiltrations and aggregates along the G.I. tract. The intent of this laboratory exercise is to familiarize the student with the morphology and numerical frequency of mature, peripheral blood cells, and to study the intermediate stages of blood cell development as seen in bone marrow.

The cellular or formed elements of peripheral blood are classified according to the details of their appearance following staining with polychromic stains, e.g. Wright's stain. Four groups or classes of cells or cell fragments are usually present in peripheral blood:

- 1. Erythrocytes (red blood cells).
- 2. <u>Platelets</u>.
- 3. <u>Neutrophils, eosinophils, and basophils</u> (granular leukocytes or granulocytes).
- 4. Monocytes and lymphocytes (agranular leukocytes).

#### **#12 Blood smear, Wright's stain**

To study the cell types in your preparations first scan the smear at low power and select a region where the red cells do not overlie one another and where they are <u>stained pink</u>. After finding an area that is well smeared and well stained, examine the blood cells, and in particular the leukocytes, with the <u>highest magnification</u>. Identify <u>neutrophils</u>, <u>lymphocytes</u>, <u>eosinophils</u>, <u>and monocytes</u>; basophils also will be present but they account for less than one percent of the total number of leukocytes. <u>Platelets</u> will also be found.

|             | Diameter (mm) |         |  | 0/ E               |   |   |                                 |
|-------------|---------------|---------|--|--------------------|---|---|---------------------------------|
| Element     | Smear         | Section | No./mm <sup>3</sup>  | % of<br>Leukocytes | Granules  | Function  | Nucleus                         |
| Erythrocyte | 7–8           | 6–7     | $5 \times 10^{6}$<br>(males)<br>$4.5 \times 10^{6}$<br>(females) |                    | None  | Transport of<br>O <sub>2</sub> and CO <sub>2</sub>  | None                            |
| Lymphocyte  | 8–10          | 7–8     | 1500-2500  | 20–25              | Azurophilic<br>only   | Immunologic<br>response   | Large round<br>acentric         |
| Monocyte    | 12–15         | 10–12   | 200-800  | 3–8                | Azurophilic only  | Phagocytosis  | Large, kidney-<br>shaped        |
| Neutrophil  | 9–12          | 8–9     | 3500–7000  | 60–70              | Azurophilic and<br>small specific<br>(neutrophilic)   | Phagocytosis<br>Bacteriocidal   | Polymor-<br>phous               |
| Eosinophil  | 10–14         | 9–11    | 150–400  | 2-4                | Azurophilic and<br>large specific<br>(eosinophilic)   | Phagocytosis<br>of antigen-<br>antibody<br>complexes<br>and control<br>of parasitic<br>diseases | Bilobed<br>(sausage-<br>shaped) |
| Basophil    | 8–10          | 7–8     | 50–100   | 0.5–1              | Azurophilic and<br>large specific<br>(basophilic)<br>granules<br>(heparin and<br>histamine) | Perhaps<br>phagocy-<br>tosis  | Large,<br>S-shaped              |
| Platelets   | 2–4           | 1–3     | 250,000–<br>400,000  |                    | Granulomere   | Agglutination<br>and clotting   | None                            |

Gartner & Hiatt Color Atlas of Histology 4<sup>th</sup> ed., Lippincott Williams & Wilkins, 2006

basophil



erythrocyte



neutrophil



eosinophil



monocyte



lymphocyte



platelets

#### **HEMATOPOIESIS**

#### **BONE MARROW**

The marrow of adult human bones is the major site of formation of erythrocytes, granulocytes, monocytes and platelets. Some lymphocytes are formed in the bone marrow as well. Lymphocytes will be studied with lymphoid tissue.

There are stem cells that are precursors of both the red and white blood cell series. These undifferentiated cells have been identified and studied by special techniques in research laboratories, but their proportion in bone marrow is low. Therefore, it is unlikely that you will be able to recognize them in your slides. (Do not spend time looking for stem cells).

The student should bear in mind that the frequency of any given cell type or stage of differentiation in the marrow is a complex function related to the relative frequency of the cells in the blood, to the turnover time or half life of the cell type in the circulation, and to the maturation time of the cells in the marrow. The most frequent precursor series is the erythroid cell series and the neutrophilic series is second.

Distinctions between the cells of the granulocytic series are based on nuclear morphology and the size and staining properties of the granules. High magnification is required for this type of determination. Criteria for evaluating cell type and stage of maturation are as follows:

<u>Size of the cell and its nucleus</u>. In general there is a gradual decrease in size of the cell and its nucleus with maturation. However, remember that cells preparing to undergo mitosis enlarge before division; so depending on size alone can be misleading. Also some cells may be flattened out on the slide more than others during preparation of the smear.

<u>Appearance of the chromatin network in the nucleus</u>. Immature cells have a delicate finemeshed chromatin network. More mature cells have coarser, more condensed chromatin.

<u>Presence or absence of nucleoli</u>. Nucleoli are visible as pale blue circular areas within the chromatin network of immature cells.

<u>Cytoplasmic basophilia</u>. Very immature cells have pale blue cytoplasm, due to the presence of only a few scattered ribosomes.

<u>Specialized cell products</u>. Accumulation of hemoglobin in erythroid cells, and the appearance of granules and their type in granulocytes.

#### **ERYTHROID SERIES:**

<u>Proerythroblast</u> - Finely meshed chromatin in nucleus, generally two prominent nucleoli, cytoplasm moderately basophilic, due to the presence of ribosomes. An unstained region indicating the location of the Golgi apparatus is often visible.

<u>Basophilic erythroblast</u> - This cell is usually smaller and the nucleus, which is intensely heterochromatic, is centrally located. The cytoplasm is a deeper blue color than that of the proerythroblast, due to the mixture of abundant free ribosomes and the initiation of hemoglobin synthesis. There is no longer a visible Golgi apparatus.

<u>Polychromatophilic erythroblast</u> - The nucleus is intensely heterochromatic, and the cytoplasm is now a characteristic lilac color. The basophilia is due to the cytoplasmic ribosomes, and the acidophilia is due to the increase in the amount of hemoglobin being synthesized by the ribosomes. This is the last stage during which cell division occurs.

<u>Normoblast</u> (orthochromatic erythroblast) - The nucleus has become pyknotic and therefore is very dark in appearance. The abundant cytoplasmic hemoglobin is acidophilic.

<u>Erythrocyte (RBC)</u> - The extrusion of the nucleus from normoblasts results in the formation of anucleate erythrocytes. Occasionally there is still some residual basophilia in the cytoplasm of these cells, due to the retention of some ribosomes. Such immature red cells are called reticulocytes because of the so-called reticulated pattern of cytoplasmic basophilia. A small percentage of reticulocytes enter the circulation normally before completing their maturation. However, when there is a great increase in erythrocyte production, there is an increased percentage of reticulocytes entering the blood, and reticulocyte counts can provide information about the rate of erythrocyte production.

#### **GRANULOCYTIC SERIES:**

Stem cells that differentiate into the granulocytic series give rise to the myeloblast, a large cell with a large ovoid pale-staining nucleus, 2 to 5 nucleoli, and lightly basophilic cytoplasm (due to a scattering of ribosomes). These cells are difficult to distinguish.

<u>Promyelocyte</u>: This large cell is very similar to a myeloblast, but can be distinguished from the latter by the presence of a few azurophilic granules (pink-purple, primary lysosomes) in its cytoplasm.

<u>Myelocyte</u>: The promyelocyte in turn gives rise to <u>eosinophilic</u>, <u>neutrophilic</u> and <u>basophilic</u> <u>myelocytes</u>, which have both azurophilic and specific granules according to their respective cell line. These cells can be identified by the round nucleus and by the accumulation of specific granules in their cytoplasm.

<u>Metamyelocytes:</u> This stage can be identified by the indented nucleus and the presence of their specific cytoplasmic granules. You may be able to identify the unstained image of the Golgi complex in the region where the nucleus is indented. In the neutrophilic lineage, the late metamyelocyte is called the <u>band cell</u>.

<u>Mature granulocytes</u>: The mature cells can be recognized by their complex nuclear morphologies and their specific granules. Do not confuse the fine granules of the neutrophil (which may appear lightly acidophilic) for the coarser granules of eosinophils or basophils. The highly lobulated nucleus of the mature neutrophil is helpful in its identification.

#### **#82, Human Bone Marrow Smear (Wright's stain)**

The textbook and handout should be reviewed before an attempt is made to identify the precursor stages of myeloid differentiation on this slide. The slide should be scanned under low magnification. The most immediately obvious cell type will be the enormous megakaryocyte which gives rise to blood platelets. An area of this slide where the cells are not too closely smeared should be chosen. Study the cells of the erythroid and granulocyte series.

The following points should be kept in mind when examining bone marrow smears:

- 1. You will be **unable** to identify all cells in the smear.
- 2. You should be able to assign a well-fixed and well-stained cell to either the erythrocyte or granulocyte line of development.
- 3. You should be able to say whether a cell is relatively undifferentiated (i.e., not far removed from the stem cell) or nearly, or completely, differentiated.
- 4. If a cell in the granulocyte line already has specific granules it should be further classified into the neutrophilic, eosinophilic, or basophilic series and based on its nuclear morphology, whether it is a myelocyte, metamyelocyte, or a mature cell.

Be sure you know the biochemical composition of the cytoplasmic granules of neutrophils (polymorphonuclear leukocytes), eosinophils, and basophils.

## #52, Bone marrow, Human, core biopsy, H&E

This is a bone marrow core biopsy. Note the spicules of bone and intervening marrow. The marrow is approximately 60-70% cells and 30-40% fat. Note the conspicuous megakaryocytes and areas of erythroid and myeloid development.

#### #14, Bone marrow, section, Rabbit (Giemsa)

Like the section of human bone marrow, this also reveals the natural relationship of developing blood cells to one another and to sinusoids. Note the megakaryocytes and the developing red and white blood cells. The cells of the erythroid and myeloid series tend to be grouped in small foci and that within each group the cells tend to be at the same stage of development. Variable amounts of adipose tissue are present.

# **ELECTRON MICROGRAPHS**

Examine the electron micrographs.

# **QUESTIONS**

- 1. What is the functional significance of the cytoplasmic staining affinities of the basophilic erythroblast, polychromatophilic erythroblast, normoblast and erythrocyte?
- 2. Is the nucleus more intensely basophilic in an erythroblast or a normoblast? What is the significance of these nuclear changes?
- 3. What is the origin of platelets?

# **LYMPHOID SYSTEM**

#### Learning objectives:

1. Know the structure and function of the lymphoid tissues and organs: (including afferent and efferent flow and specialized vasculature)

- 1. bone marrow
- 2. thymus
- 3. tonsil
- 4. diffuse lymphoid tissue (BALT and MALT)
- 5. lymph nodes
- 6. spleen

#### COMPONENTS OF THE LYMPHATIC SYSTEM

The lymphoid system has <u>primary</u> lymphoid organs, that produce lymphocytes, and <u>secondary</u> lymphoid organs, which are the sites of immune response.

Primary lymphoid organs include **bone marrow** and **thymus** (encapsulated). All lymphocytes originate in the bone marrow. B cells (as well as monocytes, erythrocytes, granulocytes, and megakaryoctyes) remain in the bone marrow as they mature. T cells migrate to the thymus before maturation.

Secondary lymphoid organs include **tonsil**, **lymph nodes**, **spleen**, and **diffuse lymphoid tissue** (bronchial-associated lymphoid tissue or BALT in the lungs and mucosa-associated lymphoid tissue or MALT in the digestive tract). The lymph nodes and the spleen are both encapsulated

<u>Lymphatic vessels carry lymph fluid</u> which contains particulate matter, and protein that escape from blood capillaries as well as ingested fats, microorganisms, and other antigenic material that penetrate epithelial surfaces. Lymph is filtered in lymph nodes and then returned to the circulation via the thoracic duct and the right lymphatic duct.

#### TONSILS

#### <u>#27 Palatine tonsil, Human. H & E</u>

The lymphatic tissue of the tonsillar ring, which is located near the entrance of the throat and which consists of the <u>palatine tonsil</u> (commonly known as "the tonsil"), the <u>pharyngeal tonsil</u> (commonly known as "adenoids"), and the <u>lingual tonsil</u> (on the posterior surface of the tongue)

This is a section through a surgically removed palatine tonsil. Notice the <u>stratified squamous</u> <u>non-keratinized epithelium</u> covering the free oropharyngeal surface of the tonsil. In the underlying lamina propria, identify simple and branched <u>epithelial crypts</u>, sectioned in different planes and representing tubular invaginations of the surface epithelium. The lining epithelium of the crypts may show evidence of keratinization or erosion and can be obscured when heavily infiltrated with lymphocytes. Between the crypts identify the <u>masses of lymphoid tissue</u> containing numerous individual lymphoid <u>nodules</u>. Some of the nodules may merge. Some nodules contain a large pale-staining germinal center. These are secondary (active) nodules. Identify the <u>connective tissue septa</u> that extend at intervals between the crypts and divide the tonsil into <u>lobules</u>, each with an individual crypt as an axis. At one side of the section in the submucosa, note the presence of a <u>pure mucous gland</u>.

## MUCOSA ASSOCIATED LYMPHATIC TISSUE (MALT)

This is the lymphoid tissue of the alimentary canal, upper respiratory passages and urinary tract. It occurs in three forms: <u>diffuse lymphatic tissue</u>, <u>solitary lymphatic nodules</u>, and <u>aggregates of lymphatic nodules</u>. Aggregates of lymphocytes are most common in the small intestine (Peyer's patches) and in the vermiform appendix. Are these aggregates encapsulated or unencapsulated?

## #117 Small intestine (H&E)

Within the lamina propria identify <u>lymphatic nodules</u> and note germinal centers of the active antigenic response.

# LYMPH NODES

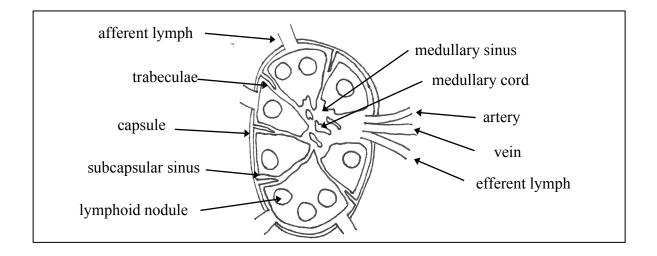

# **#22 Lymph node, (Silver Stain)**

In lymph nodes (and spleen and other regions that contain cells that produce antibodies), the lymphoid tissue consists of two principal elements: (1) a "<u>fixed</u>" or stable element (stroma) represented by a fine three dimensional meshwork of large branched reticular cells, which is reinforced by a similar <u>meshwork of argyrophilic reticular fibers</u>, and (2) "<u>free</u>" or <u>unattached</u> and <u>mobile cells</u>, such as lymphocytes and plasma cells, which accumulate within the interstices of the reticular meshwork.

The histological topography of a lymph node is well shown in this preparation although the silver is staining only the reticular stroma, but not the cellular elements. The <u>reticular fibers</u> are selectively stained black by the silver reticulum stain and are arranged in loose spidery meshworks. Type I collagen is stained red-brown by the counterstain.

Identify the following structures:

- 1. The <u>connective tissue capsule</u> stained red-brown by the counterstain and covered on its external surface by loose connective tissue in which there are <u>fat cells</u>, <u>blood vessels</u> and some <u>afferent lymphatic vessels with delicate valves</u>.
- 2. the <u>subcapsular</u> (or <u>marginal</u>) <u>sinus</u>, lying immediately below the capsule.
- 3. small <u>cortical sinuses (trabecular sinuses</u>) on either side of the trabeculae.

- 4. connective tissue <u>trabeculae</u>, stained red-brown and extending from the capsule into the cortical region.
- 5. the <u>cortex</u>, composed of lymphatic tissue with nodules (that are poorly defined in this node since there has been no recent antigenic or infectious stimulation).
- 6. The <u>thymus-dependent area</u> comprises the <u>mid- and deep-cortex</u>, i.e., the <u>non-nodular</u> region of the cortex (<u>paracortex</u>).
- 7. the <u>medulla</u>, characterized by lymphatic tissue arranged in branching and anastomosing <u>medullary cords</u> and medullary sinuses.
- 8. an indented region, the <u>hilus</u> (or <u>hilum</u>), which is surrounded by the medulla and contains connective tissue, a few fat cells, blood vessels, nerve bundles and large <u>efferent lymphatic</u> <u>vessels with delicate valves</u> (to prevent the backup of lymph into the node. The scanned section does not pass directly through the site of the hilus but there is a large the efferent lymphatic vessel in the center of the medulla.

Be sure you understand the cellular interactions and activities within both the cortical and medullary regions of the lymph node.

#### **#31 Bronchial lymph node, (H & Azure II-Eosin)**

This is a good slide for studying the vascularization and cytological features of the different regions of the node. Under low power identify the <u>cortex</u>, the <u>non-nodular thymus- dependent</u> <u>area</u> and the <u>medulla</u>. Notice the arteries, veins, and efferent lymphatic vessels. Under low power in the cortex examine the germinal centers and the dark surrounding zone within the lymphatic nodules. The dark zone surrounding the germinal center is composed of densely packed small and medium-sized lymphocytes, separated from each other by layers of flattened pale-staining reticular cells. Under <u>high magnification</u>, the light zone (germinal center) of the follicle may be observed to contain abundant lymphocytes. Note the <u>centroblast</u> which are large cells with a large nucleus and prominent nucleolus; the nucleus is more or less centrally located in the cell and is surrounded by a relatively narrow rim of strongly basophilic cytoplasm. Some centroblasts in mitosis are evident in this zone. There are also a few free macrophages with engulfed cellular debris. Some pale-staining nuclei of reticular cells can also be seen.

Within the <u>thymus-dependent area of the cortex</u>, identify the <u>postcapillary venules</u> lined by unusual cuboidal endothelial cells. Notice the numerous small lymphocytes traversing the walls of these venules. The postcapillary venules are the site of entrance of B and T lymphocytes into the parenchyma of the lymph node. The T cells remain in the thymic dependent cortical zone and the B cells migrate to the nodular regions. Postcapillary venules are not present in the nodular region of the cortex or in the medullary cords.

Next, examine the medullary region of the lymph node. Lymphocytes are seen in the medullary sinuses, which are discontinuously lined by endothelial cells. The medullary cords are more cellular and consist of reticular cells, lymphocytes, macrophages, and plasma cells. Plasma cells have abundant, very basophilic cytoplasm, a prominent Golgi zone and an eccentric nucleus whose chromatin has a "cartwheel" appearance. The plasma cell secretes antibody.

#### **#24 Lymph node. injected with India ink through lymphatic system**

Under low power, notice that the India ink particles are concentrated mainly in the sinuses of the node and to a lesser extent in the medullary cords, where most of the phagocytic cells are located. The ink is virtually absent in the cortical nodules. At higher magnifications, the ink particles may be seen to be contained within the <u>macrophages (histiocytes)</u>. The subcapsular sinus is clinically important because neoplastic cells enter the lymph node here. On the convex surface of the node <u>afferent lymphatic vessels</u> with valves and India ink particles may be seen.

## THYMUS (or THYMUS GLAND)

The thymus is the site of T-cell maturation. Unlike other lymphoid organs (which develop from the mesoderm) the thymus develops from both the mesoderm and the endoderm. Thymic epithelial reticular cells attract thymocyte precursors and macrophages.

The functional blood-thymus barrier consists of epithelial reticular cells, their basal laminae, and endothelial cells joined by tight junctions. This barrier keeps antigens in blood vessels from entering the thymus, preventing reaction with developing T-cells. The blood-thymus barrier is present in the cortex, but not the medulla.

#### #26 Thymus, 21-month-old child

This slide shows a section passing through a portion of one thymic lobe, surrounded by its thin connective tissue capsule. Thinner connective tissue partitions extend from the capsule and divide the thymic parenchyma incompletely into many angular <u>thymic lobules</u>, most of which are characterized by a peripheral dark cortex and a central paler medulla. The medullary tissue forms a continuous branching central core within each lobe. Some interlobular septa may carry

# At higher magnification, the cortex may be seen as a dense layer of closely packed cells, mainly thymocytes. The fairly sharp demarcation of heavily stained small thymocytes in cortex is more obvious than in the medulla. It is the round nuclei of these small thymocytes with very condensed chromatin that impart to the cortex a deeply stained appearance in this H&E preparation.

Careful examination of the parenchyma reveals larger, paler cells whose nuclei have a loose chromatin network and one or more prominent nucleoli, the <u>epithelial-reticular</u>. These large cells are interspersed between the densely packed small thymocytes. Some evidence of acidophilic cytoplasm may also be found around these large nuclei. Fewer of these epithelial cells are noticeable in the cortex because they are obscured by the predominant thymocyte population. The macrophages often contain degenerated small thymocyte nuclei in their acidophilic cytoplasm.

The <u>medulla</u> contains the same types of cells as the cortex but in different proportions. In the medulla, the thymocytes are reduced in number and the epithelial-reticular cells are much more prominent. The looser arrangement makes it possible to see the acidophilic cytoplasm of the epithelial-reticular cells (<u>Hassall's corpuscles</u>). These vary considerably in appearance and size within one thymus. Most of them have a deeply eosinophilic hyaline central mass surrounded by large concentrically arranged, epithelial-reticular cells.

#### NOTE:

- 1. The normal thymus lacks both lymphatic nodules and lymphatic or blood sinuses.
- 2. Unlike lymph nodes, the thymus is not interposed in the lymph circulation and has no afferent lymphatic vessels.

#### **#29 Thymus. Human, 36 years**

Compare this section with slide #26. Involutional changes are evident in this section of adult thymus. As you have seen on the preceding slide, in childhood (from birth to 10 years of age) the thymus consists of closely crowded lobules of thymic tissue with thin connective tissue capsule and septa. At puberty (from about 11 to 15 years), the thymic parenchyma remains prominent but the interlobular septa become broader. Then the thymus begins to decrease in size, fat begins to appear, and changes known as "age involution" occur. In the thymus of youths, from about 16 to 20 years, adipose tissue progressively increases in the interlobular septa and the thymic tissue is reduced in size.

From about 21 to 45 years, the <u>adipose tissue</u> becomes increasingly prominent and occupies a larger area than the parenchyma of the thymus. Notice that the cortex has lost density and the cortico-medullary boundary is obscured. Whereas the framework of epithelial-reticular cells of the cortex has collapsed and the cortical thymocytes have decreased in number, the medulla may be seen to have suffered little change and large Hassall's corpuscles can still be readily identified. In older individuals, Hassall's corpuscles appear to be fewer in number.

#### NOTE:

1. Despite postpubertal involution, the thymus remains a functional organ with recognizable cortex and medullary regions throughout life.

2. The thymus may also undergo "accidental" or "stress involution" due to chronic illness.

#### **SPLEEN**

#### **#76 Spleen (1.5 micron plastic section)**

The spleen is comprised of <u>red pulp</u> and <u>white pulp</u>. The red pulp is the site of blood filtration and the white pulp is lymphoid tissue that responds to blood-borne antigens. Identify under low power some of the structures that are diagnostic of the organ. There is a <u>dense connective</u> <u>tissue capsule</u> that sends conspicuous <u>trabeculae</u> to partially subdivide the organ. Unlike the thymus and lymph nodes, the spleen <u>lacks</u> division into <u>cortex and medulla</u>. Lymphoid nodules with or without germinal centers and with prominent <u>eccentric central arterioles</u> (called "central arteries") may be observed randomly distributed <u>throughout</u> the splenic pulp. These nodules together with areas of dense lymphatic tissue surrounding <u>central arterioles</u>, called the <u>periarterial lymphatic sheaths (PALS)</u>, comprise the splenic white pulp. This lymphatic sheath is made up of T cells. Following stimulation, germinal centers containing B cells can be formed adjacent to the PALS, placing the "central arteriole" in an eccentric position. Look for the <u>penicilli</u> (short, straight arterioles that branch from the central artery and enter the red pulp). These penicilli branch into capillaries surrounded by accumulations of reticular cells and macrophages and known as "ellipsoids" (or "sheathed capillaries").

Between the white pulp and the red pulp is the <u>marginal zone</u>, a vascular region that is devoid of sinuses. It contains blood cells, lymphocytes, macrophages, and reticular cells. The region is the site of immunological activities due to the presence of numerous blood antigens

The remainder of the spleen consists of <u>red pulp</u> and is composed of <u>sinusoids</u> (modified blood vessels) and <u>splenic cords</u> (of Billroth). The latter are cellular regions organized as plates of loose lymphatic tissue separating the sinusoids. It is not always possible to distinguish Billroth cords from the sinusoids easily, as is evident in this preparation where the sinusoids are partially collapsed after death. Under higher magnification, look for transverse and longitudinal sections of patent <u>sinusoids</u>. The lining cells of these sinusoids are elongated endothelial cells with tapered ends that lie parallel to the long axis of the vessel. These endothelial cells are separated from each other by gaps. In cross sections of sinusoids, therefore, the lining reticular cells are cut transversely and appear as cuboidal blocks arranged loosely in a circle, with intervening gaps.

#### **#25 Spleen, (Periodic acid-silver)**

Like the PAS technique, this staining method, in addition to staining the network of reticular fibers, also stains the <u>fenestrated basal laminae of the splenic sinusoids</u> black. In section, the membrane may be seen as a succession of black points or short lines of silver-impregnated substance.

# **ELECTRON MICROGRAPHS**

Be sure that you examine the electron micrographs.

# **QUESTIONS**

- Which lymphatic organs have afferent lymphatic vessels?
   How do lymphocytes enter:
  - - a. lymph nodes b. MALT
- 3. What are the components of the blood thymic barrier?4. Which of the lymphatic organs filters blood?

# **RESPIRATORY SYSTEM**

#### Learning objectives:

- 1. Recognize major parts of the respiratory track: trachea, bronchi, bronchioles, terminal bronchioles, respiratory bronchioles, alveolar duct, and alveoli.
- 2. Understand the blood-air interface in the alveolus and know the function of the type 1 and 2 pneumocyte and alveolar macrophage.

The respiratory system functions in the exchange of gases between the external and internal environments. Major parts of the system include the <u>nasal cavity</u>, <u>larynx</u>, <u>trachea</u>, <u>bronchi</u>, <u>and</u> <u>pulmonary alveoli</u>. Some regions of the respiratory system are specialized for conduction of gases and other areas of the system function primarily in the exchange of gases. In both regions, filtration mechanisms exist. The function of each part of the respiratory system is reflected in the structure of its wall: the type of epithelium and its apical modifications, intraepithelial and <u>subepithelial glands</u>, <u>cartilaginous rings and plates</u>, smooth muscle and elastic tissue, and the relationship of capillary endothelium to alveolar epithelium.

| Segment     |                            | Characteristics  |  |  |
|-------------|----------------------------|--|--|--|
|             | Trachea                    | Cartilage rings, pseudostratified ciliated epithelium with goblet cells, glands in submucosa   |  |  |
|             | Bronchi                    | Plates of cartilage, smooth muscle, pseudostratified ciliated<br>epithelium with goblet cells, glands may be present   |  |  |
| Conducting  | Bronchioles                | No cartilage, smooth muscle, no glands<br>Larger: pseudostratified ciliated epithelium with goblet<br>cells<br>Smaller: simple columnar or cuboidal, ciliated epithelium<br>Terminal: Simple cuboidal ciliated epithelium with<br>nonciliated Clara (club) cells |  |  |
| Respiratory | Bronchioles                | Alveoli form out-pocketings from walls of bronchiole,<br>smooth muscle in non-respiratory portions of walls<br>Initial segment: both ciliated and Clara (club) cells<br>Distal segment: Clara (club) cells predominate   |  |  |
|             | Alveolar ducts and alveoli | Squamous epithelium (type I pneumocytes), surfactant cells<br>(type II pneumocytes), macrophages   |  |  |

#### <u>#5 Trachea</u>

This is a cross section of the trachea, note the C-shaped ring of hyaline cartilage. The lining of the trachea is pseudostratified ciliated columnar epithelium. Cilia are clearly seen in some areas but goblet cells may not be obvious. Exocrine glands are found beneath the epithelium. Lymph nodes and diffuse, sub-epithelial lymphatic tissue are seen. Note also the nerves, blood vessels and adipose tissue. This is a good slide to review these structures.

# **#88 Trachea and Esophagus**

Look for the same structures in this slide and the following slide. What criteria do you use to distinguish between the esophagus and the trachea?

#### #89 Lung, (H&E)

An intrapulmonary bronchus may be identified by irregularly shaped cartilage plates in its wall. <u>Bronchioles</u>, terminal bronchioles, respiratory bronchioles, and <u>alveoli</u> should be identified. <u>Alveolar ducts</u>, and <u>alveolar sacs</u> may also be seen. Compare the epithelial linings of each of these portions of the respiratory tree and compare them to blood vessels.

#### #118 Lung, (H&E)

This lung slide is useful for examining larger portions of the respiratory tree and the vascular system. The alveoli are somewhat collapsed. Look for an area in which the alveolar walls are in tact. Note the close contact of the smallest capillaries (one red blood cell in diameter) and the simple squamous epithelium lining the alveolus. Gas exchange between blood and air occurs here. Although it is difficult to distinguish type I pneumocytes from endothelial cells, you can identify type II pneumocytes (surfactant cells) and macrophages (dust cells). These latter are frequently found along the wall of the alveolus, or free within the alveolar space. Surfactant secreting giant cells (type II pneumocytes) are present in the epithelium lining the alveolus.

Be sure you know the types of cells found in the alveolus and how they can be distinguished on the basis of fine structure. Know the function of each cell type. Use TEMs to identify cell types and to aid in understanding the structure of the alveolar wall.

#### <u>#110 Lung Elastin stain- Paraffin section 6µm</u>

This stain highlights the elastic fibers (red brown) in the lung.

#### **ELECTRON MICROGRAPHS**

#### QUESTIONS

- 1. What is the distinctive structural component of the wall of the trachea?
- 2. What does the EM demonstrate regarding the air-blood barrier?
- 3. What are the features that distinguish bronchi from bronchioles?
- 4. What is the importance of elastin in the respiratory system?
- 5. Which cells are responsible from keeping the lungs free from obstructing particulate matter? How do they carry out this function?

# <u>SKIN</u>

#### Learning objectives:

- 1. Know the layers of the skin.
- 2. Understand how the components of the skin serve its various functions.

The skin is the largest organ of the body. The majority of skin (integument) is thin skin, most of which is hairy. Thick skin is restricted to the ventral surface of the hands and feet. All skin is made up of three layers:

**<u>Epidermis</u>**- stratified squamous keratinizing epithelium

**Dermis** – a superficial papillary layer of loose connective tissue, underlain by a reticular layer of dense fibrous irregularly arranged connective tissue

**<u>Hypodermis</u>** – deepest layer of skin, also called subcutaneous tissue, loose connective tissue, containing adipose tissue

#### **#4 Skin, thick skin, volar surface H&E**

**<u>Epidermis</u>**: The stratified squamous keratinizing epithelium of the epidermis is made up primarily of keratinocytes. The form and function of these cells changes as they pass from basal to superficial locations. This layer is particularly conspicuous in thick skin. Identify:

<u>Stratum basale (germinativum)</u>: Cells of all the layers are generated from the keratinocytes in this layer. Therefore, you may see mitotic figures. The keratinocytes in this and the overlying layers contain melanin granules that have been transferred to them by melanocytes. Cells within the stratum basale with unstained cytoplasm (giving the appearance of a halo) are likely to be melanocytes. Special staining methods are required to identify melanocytes definitively.

<u>Stratum spinosum:</u> This is several cell layers in thickness. The cells are attached to each other by intercellular bridges (desmosomes). Because the cells are artifactually pulled apart, the attachment sites give the cells a spiny appearance.

<u>Stratum granulosum:</u> The cells of the <u>stratum granulosum</u> are recognized by their basophilic keratohyalin granules. This epidermal layer marks the boundary between the non-keratinized and keratinized layers of the epidermis.

The stratum lucidum is not clearly identifiable in this slide.

<u>Stratum corneum</u>: The superficial keratinized layer is the <u>stratum corneum</u>. In some areas it is partially disrupted by sectioning; this is a common artifact that may fortuitously show the lamellar nature of this layer.

#### Dermis:

<u>Papillary layer</u>: loose connective tissue underlying the basal layer of the epidermis, and containing blood vessels, nerves and lymphatic vessels. Dermal papillae may contain sensory nerve endings, the <u>Meissner's corpuscles</u>.

<u>Reticular layer</u>: dense, irregularly arranged connective tissue.

<u>Eccrine sweat glands</u> are present in high concentration in the dermis and subcutaneous tissue. They are coiled tubular glands with an acidophilic margin, which corresponds to the layer of myoepithelium. The ducts are straight as they lead through the superficial dermis to the basal aspect of the epidermis. At this point they assume a coiled pathway. This becomes corkscrew-like in the <u>stratum corneum</u>.

<u>Pacinian corpuscles</u> are another type of nerve ending, in the dermis or subcutaneous tissue. They are made up of an axon surrounded by numerous concentric cellular lamellae. These are also found in other regions of the body.

#### Subcutaneous tissue (hypodermis):

This is loose connective tissue containing abundant adipose tissue. It is a good region to examine glands, ducts, blood vessels and nerves.

#### #46 Skin, scalp, human H&E.

Hair follicles, sectioned longitudinally, are well demonstrated in this slide. The thin epidermis, characteristic of hairy regions, has a lacy or frayed <u>stratum corneum</u> whose appearance is an artifact of sectioning. In life, this layer of the epidermis would be more compact and only the most superficial keratinized cells would be desquamating.

The deepest part of the <u>hair follicle</u> is expanded into a bulb and is invaginated by connective tissue, the <u>dermal papilla</u>. The follicle cells adjacent to the papilla are the germinative cells, and it is by their division and differentiation that a hair shaft and a multi-layered inner root sheath are formed. <u>Melanocytes</u> are adjacent to the dermal papilla and contribute melanin granules to the developing hair. The cytoplasm of melanocytes is unstained. The fully formed hair is usually lost from the section.

<u>Sebaceous glands</u> are associated with the hair follicle and their secretions empty into the hair follicle, between the hair shaft and the follicle wall. <u>Arrector pili</u> muscle is a band of smooth muscle that inserts on the hair follicle, deep to the sebaceous glands. Superficially it inserts at the base of the epidermis. Some eccrine sweat glands are dispersed between the hair follicles.

# **ELECTRON MICROGRAPHS**

Examine the electron micrographs.

#### QUESTIONS

- 1. What are the cell junctions in the stratum spinosum?
- 2. Where are the melanocytes located?

# **URINARY SYSTEM**

#### Learning objectives:

- 1. Be familiar with the organization of the urinary system, including the kidney, ureter, bladder, (prostatic urethra), urethra.
- 2. Understand the organization of the vascular and urinary parts of the kidney. Recognize the different parts of the nephron and be able to describe their structure and function

The urinary system consists of the kidneys and the urinary passages leading away from them (the <u>calyces</u>, <u>renal pelvis and ureter</u>), the urinary bladder, and the urethra. The kidney is a compound tubular gland that is specialized for the removal of waste products from the blood and for the regulation of water and salt balance of the blood and intercellular fluids.

The kidney is divided into *lobes*. One lobe consists of the conical <u>medullary pyramid</u> and the <u>cortical substance</u> that surrounds it like a cap. The guinea pig has a <u>unilobar</u> or unipyramidal kidney. The human kidney is composed of 12-13 pyramids.

#### #50 Kidney, (H&E)

Identify the outer, brighter staining cortex and central, paler staining medulla. The cortex is characterized by round capillary tufts, the <u>glomeruli</u>, within the <u>renal corpuscles</u>. The base of the medullary pyramid lies below the cortex and the apex of the pyramid projects or empties into the <u>renal pelvis</u>. The <u>hilus</u> of the kidney is the site of entrance/exit of the renal artery, vein and ureter. Note the abundance of white fat in this region.

Examine the junction between cortex and medulla. This junction is irregular. The <u>cortex</u> is subdivided into alternating regions: 1) the <u>cortical labyrinth</u> consists of glomeruli and convoluted tubules; and 2) the <u>medullary rays</u> consist primarily of radially directed straight segments of the loop of Henle and collecting tubules. A <u>kidney lobule</u> consists of a medullary ray and the portions of the adjacent cortical labyrinth. The medulla is further sub-divided into an outer zone adjacent to the cortex and an inner zone including the tip of the pyramid (which is called the <u>papilla</u>).

With medium power identify the different regions of the <u>nephron</u>, the structural and functional unit of the kidney. A nephron is composed of: 1) <u>renal corpuscle</u>, consisting of the vascular glomerulus and its capsule (Bowman's capsule); 2) <u>proximal convoluted tubule</u>; 3) <u>loop of Henle</u>, consisting of a thick descending segment, a thin U-shaped segment, and a thick ascending segment; and 4) <u>distal convoluted tubule</u>. The <u>excretory portion</u> of the kidney begins with the <u>collecting tubules</u> (which are in continuity with the distal convoluted tubules).

- 1. <u>Renal corpuscle</u>. Within the renal corpuscle, identify the vascular capillary tuft or glomerulus. Search for a renal corpuscle in which you can identify the <u>vascular</u> <u>pole</u>. This is the site of the entrance and exit of the <u>afferent</u> and <u>efferent arterioles</u>, respectively. Identify the visceral and parietal layers of Bowman's capsule, and try to locate a renal corpuscle in which the <u>parietal layer</u> of Bowman's capsule is in continuity with a <u>proximal convoluted tubule</u>. This junction is the <u>urinary pole</u> of the renal corpuscle, and it lies opposite the site of the vascular pole.
- 2. <u>Proximal convoluted tubules</u>. These surround the glomeruli, and they are the most abundant tubules of the cortical labyrinth. The cuboidal epithelium of the proximal tubules is <u>strongly acidophilic</u>, in contrast to the lightly stained distal tubules. Note the different appearance of the sectioned profiles of the proximal tubules, the result of different planes of section passing through a highly convoluted tubule.

- 3. Search for a glomerulus in which the last portion of the thick ascending limb distal tubule is closely apposed to the <u>vascular pole</u> of the renal corpuscle. That portion of the distal tubule in intimate apposition with the <u>afferent arteriole</u> shows modifications: cells are more columnar and there is an increased <u>concentration of nuclei</u>. This modified area of the thick ascending tubule is called the <u>macula densa</u>. The macula densa, together with the modified muscle cells (juxtaglomerular or JG cells) of the afferent arteriole, form the juxta-glomerular apparatus. The JG cells are secretory; they release an enzyme called <u>renin</u> (not to be confused with rennin, the digestive enzyme) into the blood stream.
- 4. <u>Distal convoluted tubules</u>. Leading from the macula densa, the nephron becomes the distal convoluted tubule. The cuboidal epithelium of the tubules is palely stained with H&E. The distal tubules are much less numerous than the proximal tubules in the cortical labyrinth.

Next, examine the medullary rays adjacent to the labyrinth and the medulla itself.

Identify the <u>collecting tubules</u> in the ray and in the medulla. These latter tubules are palestaining like the distal tubules, but differ from them in that their epithelium is more columnar, the apex of the epithelial cells tend to bulge into the tubule lumen, and the intercellular boundaries are readily evident as the cells do not form interdigitations.

The following are difficult to distinguish from adjacent surrounding tubules.

- 1. the radially running thick descending segment of the loop of Henle (cytologically similar in appearance to the proximal convoluted tubules with which they are continuous in the ray)
- 2. the <u>thin segment</u> of the loop of Henle (in most cases, the simple squamous epithelium of these tubules cannot be distinguished from that of a capillary in the inner zone of the medulla)
- 3. the <u>thick ascending segment of the loop of Henle</u> (cytologically similar in appearance to the distal convoluted tubules with which they are continuous); returns to the glomerulus of origin of the nephron and forms the macula densa (see description above)

Try to visualize the spatial relationships of an entire nephron as you examine the cortical labyrinth and rays, and anticipate which components you would expect to find in each region.

The renal <u>medulla</u> consists primarily of collecting tubules and larger <u>collecting ducts</u>, thin segments of the loop of Henle, and, to a varying extent, the thick ascending and descending segments of the loop of Henle. The largest collecting ducts that open on the <u>area cribrosa</u> of the papilla are the <u>papillary ducts (of Bellini)</u>. Note the epithelial type lining the renal pelvis. The calyx itself is lined by transitional epithelium.

#### #103 Kidney, Periodic acid Schiff (PAS) reaction and hematoxylin

Orient yourself as for the previous slide, and then examine the cortical labyrinth with medium power and locate a region with several renal corpuscles. The staining differences of the general cytoplasm in the two types of convoluted tubules are not as distinct with this stain as with H&E, but the proximal convoluted tubules can be readily identified by the PAS-positive brush border (microvillus border) stained reddish or magenta at its luminal surface. Glomeruli and proximal and distal convoluted tubules are all sharply demarcated at their outer surfaces by PAS, since this is also an excellent stain for demonstrating basement membranes. Examine the tubules and glomeruli under higher magnification and identify all the components of the

cortical labyrinth. Note especially regions in which the glomeruli have been section through the <u>urinary and/or vascular pole</u>. At the vascular pole, look for examples of the <u>macula densa</u> and the juxtaglomerular cells. Within the glomerulus, examine the <u>parietal epithelium</u> of Bowman's capsule and the <u>visceral epithelium</u> of the glomerulus. Be sure you understand the cells that form the visceral epithelium and the composition of the glomerular filter.

**Examine** electron micrographs of the <u>glomeruli</u>, <u>proximal</u> and <u>distal convoluted tubules</u> in your textbook and in the lab, and correlate the PAS-positive structures evident with the light microscope with their ultrastructural counterparts. What is the functional significance of the occurrence of a brush border in the proximal tubule? Be sure you understand the significance of PAS staining.

#### #49 Kidney, (H&E)

The human kidney is multilobar (multipyramidal), in contrast to the unilobar condition in the guinea pig. Examine the cortical labyrinth and rays as described previously.

Be certain that you understand the blood supply of the renal corpuscle, the convoluted tubules, and the loop of Henle, and the functional significance of these. Consult your textbook and its illustrations. What are the components of the arterial portal system of the kidney?

#### URETER

#### #53 Ureter, Human. (H&E)

Note the stellate appearance of the lumen, the thick muscularis consisting of two or more layers, and the relatively thick adventitia containing fat, vessels, and nerves. Under higher magnification examine the characteristic <u>transitional epithelium</u>, and note the dome-shaped or bulging appearance of the surface cells and their more intense staining affinities. Observe the direction of the muscle bundles in the muscularis, and locate blood vessels and nerves in the adventitia.

#### **URINARY BLADDER**

#### **#54 Bladder, Human (H&E)**

Be certain that you can recognize <u>transitional epithelium</u> in both the relaxed and expanded states

The basic structural arrangement of the bladder is similar to that of the ureter, and the structures and layers should be studied as in the previous slide. Note the greatly thickened muscularis of the bladder. This slide shows the bladder in the relaxed state.

#### URETHRA

#### **#55 Corpus spongiosum, Human H&E**

This tissue is readily identified at lowest magnification by the characteristic shape of the lumen of the penile urethra, and by the surrounding sponge-like arrangement of <u>erectile tissue</u> filled with blood. Study the epithelial lining of the penile urethra, and observe that its appearance varies in different regions of the same section. Most frequently it appears to be <u>pseudostratified</u>

or <u>stratified columnar</u>. Mucous glands may occur as nests of epithelial cells along the lining epithelium (intra-epithelial glands), or they may occur as more typical <u>urethral glands</u> (of Littre), whose ducts empty into local recesses of the urethral lumen.

The erectile tissue and the supporting fibro-muscular network of trabeculae that supports them are considered in the chapters on the male reproductive system.

#### **ELECTRON MICROGRAPHS**

Be sure that you examine the electron micrographs.

#### QUESTION

What are the components of the blood-urinary barrier in the glomerulus?

# **GASTROINTESTINAL SYSTEM I**

#### TONGUE, ESOPHAGUS, STOMACH, SMALL AND LARGE INTESTINE

#### Learning objectives:

- 1. Know how the fundamental organization of the GI tract is modified along its course from the esophagus through large intestine.
- 2. Know the cell types in the mucosa of the GI tract and their function.

The digestive system consists of the oral cavity, the pharynx, the alimentary tract (canal), and the anal canal. , There are both intrinsic and <u>extrinsic</u> glands which may elaborate digestive enzymes or mucus to facilitate the digestion and transport of foodstuffs. The intrinsic glands lie within the mucosa or submucosa of their organ of origin. The extrinsic glands communicate with their organ of origin through ducts. The extrinsic digestive glands are the <u>major salivary</u> <u>glands</u> - the parotid, sublingual and submandibular (submaxillary) glands; the pancreas; and the <u>liver</u>. These are the subject of the next laboratory.

The following is the general structural plan that is characteristic for most of the digestive system. Typically, there are 4 concentric coats; proceeding outward from the lumen, these are: (1) the mucosa (<u>mucous membrane</u>); (2) the <u>submucosa</u>; (3) the <u>muscularis</u> (<u>muscularis externa</u>); and (4) the <u>adventitia</u> or <u>serosa</u>. (Refer to diagram next page.)

- 1. The <u>mucosa</u> has three components: (a) the <u>epithelium</u> and its underlying basement membrane; (b) a thin underlying layer of loose, cellular connective tissue, the <u>lamina propria</u>; and (c) a relatively thin layer of smooth muscle, the <u>muscularis</u> <u>mucosae</u>. The latter may consist of both circular and longitudinally arranged layers.
- 2. The <u>submucosa</u> is composed of a layer of dense, irregularly arranged connective tissue that contains nervous tissue (the submucosal plexus of Meissner), as well as blood vessels.
- 3. The <u>muscularis externa</u> consists of at least 2 layers of smooth muscle; an inner circular and outer <u>longitudinal</u> layer. Connective tissue, separating the muscle layers, contains nerves (myenteric plexus of Auerbach) and blood vessels.
- 4. The outermost layer or <u>adventitia</u> consists of a thin layer of loose connective tissue; where the digestive system is covered by peritoneum the adventitial layer is called the serosa.

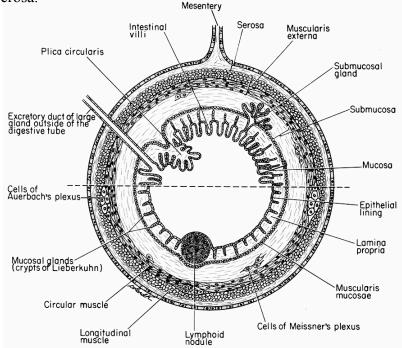

#### **ORAL CAVITY**

The epithelial lining of the oral cavity is of the stratified squamous type. In contrast to the skin it is nonkeratinized. The major salivary glands arise as invaginations of the oral epithelium during the second month of embryonic development, and they are involved with the secretion of the watery, mucus, and enzymatic content of saliva. A discussion of these glands will be postponed for now.

#### TONGUE

The tongue is easily recognized because of its <u>interlacing bundles</u> of <u>skeletal muscle</u> that are disposed in three planes, and by its covering of stratified squamous epithelium that is elevated on the dorsal surface of the tongue, into papillae. There are three types of papillae in man: filiform, fungiform and cicumvallate.

#### #116 Tongue, human, circumvallate papillae, (H & E)

The lingual papillae are vertical elevations or projections of the epithelial surface, and they contain a core of connective tissue derived from the lamina propria. In this section there are a number of <u>filiform papillae</u> and a single <u>circumvallate papilla</u>. Note the numerous <u>taste buds</u> on the lateral walls of the circumvallate papilla. Some of these have been sectioned through the taste pore. There are three types of cell within the taste bud: sensory, supporting and basal, but you should not attempt to distinguish them. Find a taste bud in which the taste pore is the plane of the section. There are massive <u>serous glands</u> (glands of von Ebner, a.k.a. lingual salivary glands). In some sections the ducts of these glands may be seen to drain into the furrow of the circumvallate papilla. Note the bands <u>skeletal muscle</u> (artifactually separated) and identify blood vessels and nerves. There is considerable lymphatic invasion, particularly around the secretory portions of the serous glands.

#### ESOPHAGUS

As in both the oral cavity and in the pharynx, the mucosal surface of the esophagus is lined by stratified squamous epithelium that is nonkeratinized in man. In herbivores, the esophagus has a keratinized epithelium. The well-developed muscularis externa and the stratified squamous epithelial lining are well adapted for the rapid transport of food from the pharynx to the stomach. Diagnostic features of the esophagus are the combination of stratified squamous surface epithelium, the considerable thickness of the muscularis mucosae (up to 0.2 - 0.4 mm thick). In the upper third the muscularis externa contains largely skeletal muscle, in the middle third, a mixture of skeletal and smooth, and in the lower third, only smooth muscle.

#### **#32 Esophagus, middle third, Human, (H&E)**

Examine the wall of the esophagus starting with the stratified squamous nonkeratinized epithelium. Underlying the epithelium is a layer of loose connective tissue and the muscularis mucosae. Note the intermingling of both <u>skeletal and smooth muscle in the muscularis externa</u>. This is a good time to review the histology of smooth and skeletal muscle, and to compare them with the adjacent connective tissue of both the lamina propria and the submucosa. Also, identify the various types of vessels within the submucosa, as well as other layers.

#### #33 Junction of Esophagus and Stomach, Human (H&E)

Locate the abrupt transition between the stratified squamous epithelium of the esophagus and the simple columnar epithelium of the stomach. Compare the muscle of the muscularis externa

of the esophagus with that of the previous esophageal slides. How can you diagnose whether you are looking at the upper or lower portion of the esophagus? Note both the diffuse infiltration of lymphocytes and the scattered lymph nodules within the lamina propria of the stomach. A more detailed study of the various cell types of the gastric epithelium is considered on the next slide.

# STOMACH

The stomach extends from the esophagus to the duodenum; it is divisible into the <u>cardiac</u>, <u>fundus</u>, (body) and pyloric regions. The distensible stomach is involved in both the mechanical and chemical breakdown of food, and also serves as a temporary reservoir. Its epithelium is specialized for secretion and is of the simple columnar type. The gastric mucosa contains <u>gastric pits</u> (foveolae), which are surface <u>invaginations</u> that also serve as the <u>ducts</u> of the underlying intrinsic <u>gastric glands</u>. Three basic cell types contribute to the secretion of <u>gastric juice</u>, and each has a characteristic appearance under the light and electron microscope. All of these cell types can be seen in the fundus and body of the stomach.

- <u>Mucus-secreting cells</u>. These cells form the surface epithelium and extend inward to line the gastric pits. Nuclei are basal, and the supranuclear cytoplasm containing <u>mucinogen granules</u> appears clear or vacuolated with H & E stain. <u>Mucous neck</u> <u>cells</u> occur in the junctional region of the gastric pits and glands, and it is in this region that cell proliferation for the renewal of the epithelium occurs.
- 2. <u>Parietal cells</u>. These pyramidal or spherical cells appear wedged in between other cells of the gastric glands. They are characterized by their finely granular <u>acidophilic</u> cytoplasm due to an abundance of mitochondria, and by their central, spherical nucleus. They contain an extensive intracellular canalicular system that communicates with the lumen of the gland (visible at the EM level). These cells are involved in the elaboration of <u>hydrochloric acid</u> and <u>intrinsic factor</u>.
- 3. <u>Chief (zymogen) cells</u>. As their name implies, these cells are involved in the secretion of <u>enzymes</u>, particularly the <u>proteolytic</u> enzyme <u>pepsinogen</u> (<u>pepsin</u> in the active state). As is characteristic of cells involved in protein synthesis and secretion, these cells contain <u>basophilic</u> cytoplasm, particularly at their base due to the extensive development of <u>rough endoplasmic reticulum</u>. Although at the LM level the supranuclear cytoplasm generally appears clear or vacuolated, electron micrographs reveal an accumulation of membrane-bound <u>secretory granules</u> in this region.

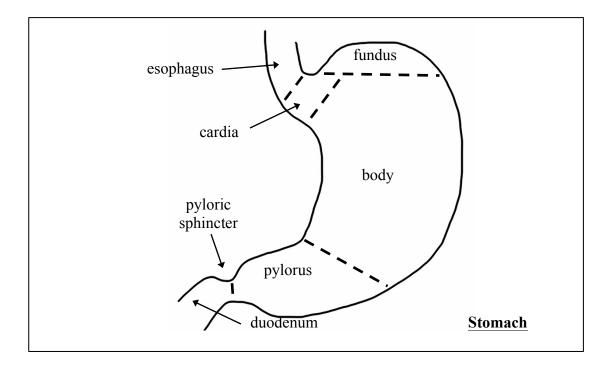

#### #34 Stomach, Body, (H&E)

Identify the <u>mucosa</u>, <u>submucosa</u>, and <u>muscularis externa</u>. Locate the following elements of the mucosa: the luminal <u>surface mucous secreting cells</u>, the <u>gastric pits</u> and the cells lining them. <u>Parietal cells</u> are particularly prominent and <u>chief cells</u> and <u>mucous neck cells</u> are present. Note the loose connective tissue surrounding the gastric pits, the muscularis mucosae, which forms a boundary between the mucosa and submucosa, and the blood vessels in the submucosa. The cell bodies and nerve fibers of the Meissner's plexus are found in the submucosa. These are not clearly visible on this slide. Examine the muscularis externa and notice that the smooth muscle is oriented in several different planes. A serosa covers the external surface of the gland in this section. The <u>myenteric plexus (Auerbach's plexus)</u> is located between the external and adjacent inner layers of smooth muscle and is clearly evident on this slide.

#### **SMALL INTESTINE**

#### #35 Stomach and Duodenum, (H&E)

With low power, locate the junction of the stomach and duodenum. Look for differences in the epithelial surface and note the thickening of the muscularis externa of the stomach as it becomes the pyloric sphincter. Although the gastric mucosa is characterized by surface pits and the intestinal mucosa is characterized by finger-like villi, this distinction is not always readily apparent on sections. One of the best ways to distinguish between the two organs is to examine the <u>surface epithelium</u> that lines the pits or villi. In the stomach the cells all have a basically uniform appearance, since they are <u>all mucus-secreting</u> cells. In the intestinal villi, however, most of the cells are <u>absorptive cells</u>, and interspersed between these are the characteristic <u>mucous-secreting goblet cells</u>. Goblet cells of the intestine will stand out when the slide is scanned under low power. In addition, a brush border can sometimes be seen on the free surface of the <u>absorptive cells</u> in well-preserved intestinal villi. To what ultrastructural feature does the brush border correspond? The duodenum is also characterized by the presence of mucous-secreting <u>duodenal glands</u> (of Brunner) in its submucosa.

#### #36 Small intestine, duodenum, Human.

Identify the three components of the mucosa: epithelium, lamina propria and muscularis mucosae. Circular folds called <u>plicae</u> circulares are visible at low power on this slide. They further increase surface area for absorption. Note the submucosal glands of Bruner. The two layers of the muscularis externa are present and outside these is the adventitia. Between the two layers of the muscularis externa, identify elements of the myenteric plexus. The pancreas can be seen beneath the muscularis externa. This will be studied in the next lab.

#### #117 Small Intestine, Human, H&E.

Identify the components of the wall of the small intestine. Note the presence of diffuse lymphatic tissue in the mucosa (GALT). (In the ileum there are accumulations of lymph nodules called Peyer's patches). At the base of the intestinal crypts Paneth cells are found. These are characterized by the accumulation of large acidophilic granules in their apical cytoplasm, and by their strongly basophilic basal cytoplasm. The appearance of these cells is characteristic of enzyme-secreting cells. These cells secrete the anti-bacterial enzyme lysozyme.

#### **#102 Small Intestine. (Bodian/silver)**

In addition, the Bodian silver stain demonstrates the <u>enteroendocrine cells</u>. These cells have granules along the basal surface, which secrete hormones into capillaries. The highest magnification will be required to find them. Note the basal lamina around smooth muscle cells in both longitudinal and cross-section. Myenteric neurons are also very nicely demonstrated in this slide.

#### **#101 Small Intestine. (PAS and hematoxylin)**

This slide is useful for demonstrating structures that contain glycosaminoglycans. The glycocalyx that covers the microvillus border of villus absorptive cells and intensely stained goblet cells can be seen. Within the crypts of Lieberkuhn, which contain undifferentiated cells, the glycocalyx is not present. Note also the staining in the loose connective tissue of the lamina propria and the intense staining of goblet cells in the epithelium. In the lamina propria there are macrophages with irregular-sized PAS-positive inclusions. There are also mast cells, which are smaller than macrophages and filled with intensely stained granules. They are not usually found in the apical region of the villus. What accounts for the intense PAS-positivity of these cells?

#### LARGE INTESTINE

#### **#39** Colon, thin plastic section (H&E)

Note the regularity of the intestinal mucosa with crypts and the lack of villi. Also note the abundance of goblet cells; these features are diagnostic. This is a good slide in which to review the structure of arteries, veins and the peripheral autonomic plexus. Enteroendocrine cells containing are present at the base of the crypts, but are difficult to identify. These cells secrete hormones through the basal cell surface into the capillaries.

#### **#48 Rectum and Anal Canal, Human. (H&E)**

The rectum is histologically similar to the colon, and there is an abrupt transition between the rectal simple columnar epithelium and the stratified epithelium of the anal canal. The anal epithelium may appear stratified cuboidal at the junction with the rectum, but it assumes a typical stratified squamous appearance more distally. The intestinal glands end abruptly at the recto-anal junction. The inner circular layer of the muscularis externa is thickened considerably to form the <u>internal anal sphincter</u>. The submucosa of the anal canal is characterized by an extensive plexus of <u>hemorrhoidal vessels</u>. The abnormal dilation and varicosity of these vessels causes an inward bulging of the mucous membrane and a partial occlusion of the anal canal, resulting in internal hemorrhoids.

#### #106 Appendix, Human, H&E

Examine the components of the wall of this portion of the gastrointestinal tract and compare them with the small and large intestine. In the mucosa of the appendix there is extensive GALT that extends into the submucosa. Both diffuse and nodular lymphatic tissue are present.

#### **ELECTRON MICROGRAPHS**

Be sure that you examine the electron micrographs.

# **GASTROINTESTINAL SYSTEM II**

## SALIVARY GLANDS, LIVER, GALL BLADDER, PANCREAS

#### Learning objectives:

- 1. Understand the structure and function of the salivary glands.
- 2. Understand the structure and function of the liver, including blood and bile flow. Be sure to know the products of the hepatocytes.
- 3. Understand the structure of the gall bladder and bile duct.
- 3. Understand the structure and function of the exocrine and endocrine pancreas.

#### MAJOR SALIVARY GLANDS

The major salivary glands (as well as the pancreas) are examples of exocrine glands, i.e., the products of secretory cells are delivered via ducts to their functional site not too distant from the gland itself. These glands are classified according to: (1) the organization of the cells in the secretory portion of the gland e.g. tubular, alveolar (synonymous with acinar) or tubulo-alveolar (both types are present), and (2) the configuration of the cells that form the excretory duct (or ducts). If the duct is unbranched, the gland is called a simple gland. If, however, the duct branches the gland is known as a compound gland.

The parotid, submandibular, and sublingual glands are all compound (branched), tubuloalveolar (acinar) glands with a merocrine (exocytotic) type of secretion. The secretory product is either serous (a protein product secreted in vesicles) or mucous (a large sulfated glycoprotein). Be sure that you can distinguish between serous and mucous cells. Serous cells have rounded, central nuclei and basophilic cytoplasm. The cytoplasm of mucous cells appears unstained due to the loss of the mucus product during tissue preparation. The nuclei of mucus cells are flattened at the base of the cells. There are myoepithelial cells between the basal lamina and the basal plasma membrane of the secretory cells.

#### #40 Parotid gland, (H&E)

<u>Parotid gland</u>. This gland is purely <u>serous</u> in the adult human, so that all of the secretory units or <u>acini</u> have a similar appearance. A fibrous connective tissue capsule surrounds the gland and sends septa inward that <u>subdivide the gland into lobules</u>. Scan the slide on low power and observe that within each lobule there are several prominent ducts with a more distinct lumen; these stand out sharply from the surrounding acini because of their acidophilia. These are the <u>intralobular</u> or <u>striated ducts</u>. Larger <u>interlobular</u> or <u>excretory</u> ducts are embedded in the extensive interlobular connective tissue, and their epithelium may be either simple columnar or pseudostratified or stratified. Goblet cells are occasionally seen in the interlobular ducts. The secretory acinus is connected to the intralobular duct by a thin <u>intercalated duct</u> which is difficult to see in this slide. These consist of a cuboidal epithelium and their diameter is less than that of either the acinus or the intralobular duct.

#### #41 Sublingual Gland, (H&E)

This is a <u>mixed</u> gland, with both mucous and serous secretory units. Most of the acini are either purely mucous or are mixed. The mixed secretory units consist of a <u>mucous acinus</u> capped by a crescent-shaped aggregation of <u>serous cells</u> called a <u>serous demilune</u>.

The <u>submandibular gland</u> is also a mixed gland that is predominantly serous.

#### LIVER

The liver is the largest gland in the body, and it has both an endocrine and exocrine function. The liver is organized into lobes, which are subdivided into lobules. Each liver lobe is surrounded by a thick connective tissue capsule, and each lobe is subdivided into lobules by looser connective tissue (Glisson's capsule). In the human, however, this connective tissue does not completely outline the lobule; it can be seen best in regions where there are sections of the bile duct and the hepatic artery. The structural plan of the liver is a reflection of its vascular supply. Blood enters the liver via the hepatic artery and portal vein, which send branches to the hepatic lobules. Within the lobules, blood travels between the plates of hepatic cells, in sinusoids, toward a central vein. It leaves the lobules via branches of the hepatic vein.

The axis of the <u>classic</u> or anatomical lobule is the central vein, which is the beginning of the hepatic vein. In this case, each lobule consists of <u>plates</u> of hepatic parenchymal cells that radiate out from the central vein. Separating the radial plates of the cells are the <u>hepatic sinusoids</u>, which are lined by endothelial cells. <u>Kupffer cells</u> (macrophages) span the sinusoid and attach themselves to the endothelial lining. The other cell type found in the perisinusoidal space is the hepatic stellate cell (Ito cell), the primary storage site for hepatic vitamin A. The blood sinusoids receive blood from branches of the hepatic portal vein and, to a lesser extent, from branches of the hepatic artery (located in the portal canal), at the outer margins of the lobule. Blood moves through the sinusoids toward the central vein. The central vein connects at right angles with a <u>sublobular</u> vein which courses along the base of a lobule.

Bile, produced by the hepatic cells, is collected first in small bile canaliculi and then in small hepatic ductules. It is carried away from the hepatic lobules in larger branches of the bile duct. The removal of bile from the liver via a duct system represents the <u>exocrine</u> function of the liver.

A <u>portal canal</u> occurs in the connective tissue at the marginal angles of the lobules. Its three components, known collectively as the <u>hepatic triad</u>, are branches of 1) the hepatic artery, 2) the <u>portal vein</u>, and 3) the <u>bile duct</u>. Lymph is collected in lymphatic vessels, which accompany the hepatic triad in the portal canal.

In addition to recognizing the landmarks of the <u>classic lobule</u>, the student should also be aware of the boundaries of the <u>portal lobule</u> and <u>liver acinus</u>.

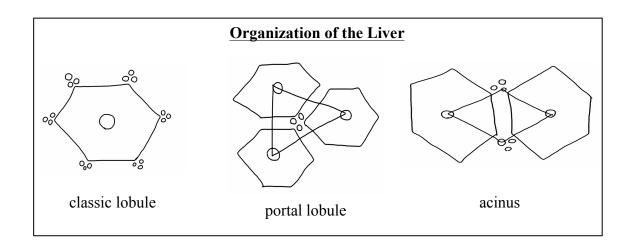

#### #45 Liver, (H&E)

Identify the vessels and structures discussed above. Notice that a thin space is present between the endothelial cells lining the sinusoids and the parenchymal cells. This is the <u>space of Disse</u>, and it is in continuity with the lumen of the sinusoids via small spaces between the endothelial cells that form the wall of the sinusoids.

#### #47 Liver, Human (Phosphotungstic acid Hematoxylin - Phloxine)

This slide should be examined as above. In addition, the <u>bile canaliculi</u> are revealed as delicate tubules that course between the apposed surfaces of the parenchymal cells. These are seen best in regions where the plates of cells are two cells thick.

#### GALL BLADDER

#### #115 Gallbladder, (H & E)

The gall bladder is a distensible blind pouch that receives dilute bile from the liver. Within the organ bile is concentrated. It is released under stimulation from the small intestine. What hormone is responsible for this? The highly convoluted mucosa is lined with simple columnar epithelium. Note the microvillus border. There are numerous dilated blood vessels in the lamina propria. Unlike other parts of the gastrointestinal tract, there is no muscularis mucosae. The muscularis externa contains elastic and collagen fibers among the bands of irregularly arranged smooth muscle. Externally there is dense, irregularly arranged connective tissue.

#### **EXOCRINE AND ENDOCRINE PANCREAS**

The pancreas develops as dorsal and ventral outgrowths of the duodenum, and its two diverticula fuse during later embryonic development. The pancreas contains both <u>exocrine</u> and <u>endocrine</u> components. The exocrine component consists of purely <u>serous acini</u>. It is the site of production and release of digestive enzymes (in an inactive state). These are delivered through a duct system that is similar to that in the salivary glands: intercalated duct to intralobular duct to interlobular duct. A diagnostic feature of the exocrine pancreas is the presence of <u>centro-acinar cells</u>. These cells form the initial portion of the intercalated duct. The pale-staining nuclei of the centro-acinar cells appear in the center of an acinus (hence their name).

#### **ISLETS OF LANGERHANS**

The endocrine component of the pancreas consists of multiple spherical groups of epithelial cells embedded as nodules in the exocrine pancreas. The cells in the Islets of Langerhans are not arranged into acini (as in the exocrine pancreas) but in irregular cords and clumps surrounded by a rich capillary plexus. Note that the islets are not separated from the acinar tissue by a capsule. The function of the islets is to control carbohydrate metabolism. The <u>alpha</u> <u>cells</u> secrete <u>glucagon</u>, which raises blood sugar, and the <u>beta cells</u> secrete <u>insulin</u>, which lowers it. There are several other biologically interesting peptides that are made by other cells of the islets. The most important identified to date, is somatostatin that is made by the delta cells. Its release locally inhibits both insulin and glucagon secretion.

#### #107 Pancreas thin section, Acid fuchsin toluidine blue

In the exocrine portion of the pancreas on this slide note that the basal cytoplasm of the acinar cells is highly basophilic. Zymogen granules at the apex are very acidophilic. The cytoplasm of centro-acinar cells and duct cells is relatively unstained. This slide clearly demonstrates the duct sytem in the pancreas. Islets of Langerhans are clearly visible, though again, the classes of hormone producing cells are not distinguishable.

## QUESTIONS

- 1. Why can the liver be characterized as both an exocrine and endocrine organ?
- 2. What are the secretory products of the exocrine pancreas?
- 3. What is the major factor controlling insulin secretion?

## **ELECTRON MICROGRAPHS**

Be sure that you examine the electron micrographs.

# **ENDOCRINE GLANDS**

# PITUITARY, ADRENAL, THYROID, PARATHYROID, PANCREATIC ISLETS OF LANGERHANS

#### Learning objectives:

- 1. Be able to recognize each of the endocrine organs and relate their structure to function. Be aware of the close proximity of the vasculature in the endocrine organs.
- 2. Know the products of the organs and how their synthesis and release are controlled.

## PITUITARY GLAND

The pituitary gland is a dual gland consisting of an epithelial component (<u>adenohypophysis</u>, <u>anterior lobe</u>, <u>or pars distalis</u>) and a neural component (<u>neurohypophysis</u>, <u>or posterior lobe</u>). The epithelial component is derived from an outgrowth of oral ectoderm known as <u>Rathke's pouch</u>. It meets and joins with a neuroectodermal downgrowth from the floor of the diencephalon (a portion of the central nervous system).

Each of the human pituitary slides in your collection has been stained with a different set of dyes. Identify the pars distalis, neurohypophysis and remnants of the <u>pars intermedia</u> with the aid of your text. Under higher magnification, recognize glandular cells in the anterior lobe of each preparation. Note the arrangement of the hormone-secreting cells along the fenestrated sinusoidal capillaries.

#### **#73 Pituitary, Human (Masson's trichrome)**

With Masson's stain, the <u>acidophils</u> are red and the <u>basophils</u> are blue. <u>Chromophobes</u> will be light orange or faded to grey. Note that red blood cells may be anything from red to blue. The cords and clumps of epithelial cells are sharply outlined by the blue collagenous fibers. <u>Note</u>: When using Masson's trichrome or chrome alum-hematoxylin phloxin, the terms acidophils and basophils do not have the same meaning as when you use hematoxylin-eosin. The colors are dependent on the contents of the secretory granules. Acidophils synthesize proteins including growth hormone (GH, also known as somatotropic hormone) and prolactin (Prl, also known as luteotropic hormone). The basophils synthesize glycoproteins including luteinizing hormone (LH), follicle stimulating hormone (FSH), thyroid stimulating hormone (TSH) and adrenal cortical stimulating hormone (ACTH). Each of the hormones is made by a different cell, except the gonadotropins (LH and FSH), which may be made by the same cell. Chromophobes are thought to be cells in which the granules are depleted or are ACTH producing cells. The neuropil of the neurohypophysis is grayish and vacuolated. The red-pink nuclei belong to pituicytes (glial cells) and endothelia.

#### <u>#74 Pituitary, Human. H&E</u>

The red or blue staining of the secretory granules is due to the acidophilia or basophilia of the hormone contained in the granules. The pars intermedia, which is not seen clearly on this slide, forms a cap around the pars nervosa and separates it from the pars distalis. What kinds of cells are in the neurohypophysis?

#### **#75 Pituitary, Human (Chrome-hematoxylin and Phloxin)**

Nuclei are purple-black, acidophils bright pink, basophils blue-black, chromophobes light blue to colorless. Note the regional variations in the distribution of the various cell types. Note also that in this pituitary there is a large colloid cyst (Rathke's pouch).

Review the various hormones secreted by the basophils and acidophils (as defined in the trichrome stains) of the pars distalis.

This preparation demonstrates the <u>Herring bodies</u> (large magenta-stained swellings on the neurosecretory axons) in the neural lobe. What do Herring bodies represent? What hormones might you expect to find in these structures?

Where are the hormones of the neurohypophysis synthesized?

# ADRENAL GLAND

Each of the paired adrenal glands is in fact two glands. The outer mesodermally derived <u>cortex</u> is composed of cells that secrete steroid hormones. The neural crest-derived cells of the <u>medulla</u> are innervated by preganglionic fibers of the sympathetic nervous system and secrete catecholamines.

## **#72 Adrenal, bichromate fixation**

This slide illustrates clearly the classical zonation of the adrenal gland. You should be able to distinguish 5 zones in the organ: 1) the outer connective tissue <u>capsule</u>, 2) a thin <u>zona</u> <u>glomerulosa</u> just beneath this, 3) the wide <u>zona fasciculata</u>, 4) a thin <u>zona reticularis</u>, 5) the central <u>medulla</u>, within which lies the large central vein. Study the various zones in detail at higher magnification.

1. The <u>fibrous capsule</u> is supplied with many small arteries, which pierce it and empty into the <u>enlarged fenestrated capillaries</u> (cortical sinusoids) of the adrenal cortex. You may also see small nerves.

2. The cells of the <u>zona glomerulosa</u> are arranged in loops and arcades 1-2 cells thick. The nuclei are round and the cytoplasm may contain a few lipid droplets, which will appear as lipid vacuoles.

3. The <u>zona fasciculata</u> is made up of columns of large polyhedral cells. The nuclei are round and larger than those of the zona glomerulosa or zona reticularis. The cytoplasm appears frothy or spongy because of the many lipid droplets that have been removed during processing of the tissue.

4. The <u>zona reticularis</u> consists of a branching and anastomosing network of polyhedral cells smaller than those of the zona fasciculata. Various degrees of nuclear condensation may be found. The cytoplasm may contain brown lipochrome pigment.

5. The <u>medulla</u> is composed of cells that are also arranged in the typical fashion of endocrine glands, cords and clumps of cells surrounded by <u>fenestrated medullary sinusoids</u>. The medullary cells do not have lipid vacuoles, but if fixation is not prompt autodigestion vacuoles may appear in the cytoplasm. The cytoplasm will have a very fine brown granulation due to the <u>chromaffin reaction</u>. The chromaffin reaction is the oxidation of the catecholamines with dichromate salts. Cells making norepinephrine stain darker than those making epinephrine. In the center of the medulla lies the large muscular-walled central vein. The muscle fibers are arranged longitudinally.

#### **#71 Adrenal, Human, bichromate fixation**

You should study this slide in the same way as #72. The cortical zones are not as clear.. The tissue surrounding the central vein may not be medullary but instead may be in-growths of cortical tissue. The chromaffin reaction following bichromate fixation results in differential staining of epinephrine and norepinephrine cells, the latter are stained more darkly brown. There are preganglionic sympathetic fibers arranged in nerve bundles in the medulla.

What hormone is produced by the zona glomerulosa? By the zona fasciculata? By the zona reticularis? By the medulla? What hormones regulate the function of the cortex? How is medullary function regulated?

## THYROID

The thyroid gland is a double gland because it consists of two populations of cells of different origin, histological arrangement, and function. The <u>follicular cells</u> secrete <u>thyroxine and triiodothyronine</u>; these hormones regulate development in the infant and young as well as the metabolic rate in the adult. The <u>parafollicular cells</u> of the thyroid are of neural crest origin and secrete <u>calcitonin</u>. This hormone is one of the factors regulating calcium and phosphorous balance in the body.

#### **#78 Thyroid, human H&E**

The thyroid cells are arranged in follicles so that hormone-producing cells surround a cavity, which is filled with a <u>colloid</u>. The follicles are of various sizes. Observe the relationship of blood vessels to the follicles. The height of the lining follicular epithelial cells reflects the functional state of the follicle.

# PARATHYROID

The parathyroid glands are located on the posterior aspect of the thyroid. There may be anywhere from 2 to 6 glands in an individual. Cells in these glands secrete parathormone, which acts to increase calcium resorption from bone and from renal tubular fluid. It also acts to increase the synthesis of the active form of Vitamin D. Vitamin D, in turn, increases the absorption of  $Ca^{++}$  from the small intestine.

#### **#79 Parathyroid, Human**

The majority of the cells with small centrally placed round nuclei and clear cytoplasm are <u>chief</u> <u>cells</u>. These produce <u>parathormone</u>. Large intensely eosinophilic <u>oxyphil cells</u> may be found interspersed or in nests among the chief cells. The function of the oxyphil cell is unknown. Review with this slide the typical endocrine arrangement of anastomosing cords of cells surrounded by sinusoidal capillaries.

#### **ENDOCRINE PANCREAS - ISLETS OF LANGERHANS**

The endocrine component of the pancreas consists of multiple spherical groups of epithelial cells embedded as nodules in the exocrine pancreas. The cells in these Islets of Langerhans are not arranged into acini (as in the exocrine pancreas) but in irregular cords and clumps surrounded by a rich capillary plexus. Note that the islets are not separated from the acinar tissue by a capsule. The function of the islets is to control carbohydrate metabolism. The <u>alpha</u> cells secrete <u>glucagon</u>, which raises blood sugar, and the <u>beta cells</u> secrete <u>insulin</u>, which lowers it. There are several other biologically interesting peptides that are made by other cells

of the islets. The most important identified to date, is somatostatin that is made by the delta cells. Its release locally inhibits both insulin and glucagon secretion.

#### **#107 Pancreas thin section.** Acid fuchsin toluidine blue

Islets of Langerhans are clearly visible, though the classes of hormone producing cells are not distinguishable.

#### **QUESTIONS**

- 1. What is the functional significance of the hypothalamo-hypophyseal portal system?
- 2. What factors control the secretion of parathyroid hormone?
- 3. What is the consequence of parathyroid hypofunction?
- 4. How does parathyroid hormone act?

Be certain that you understand the functional significance of the hypothalamo-hypophyseal portal system as discussed in lecture.

## **ELECTRON MICROGRAPHS**

Be sure that you examine the electron micrographs.

# **MALE REPRODUCTIVE SYSTEM**

#### Learning objectives:

- 1. Understand and identify the components of the male reproductive system and the associated glands.
- **2.** Understand and identify the stages in spermiogenesis and spermatogenesis and the cells that play essential roles in these processes.
- 3. Be aware of the importance of the blood-testis barrier.

The male reproductive system consists of the testes, the excretory ducts and associated reproductive (male sex accessory) glands, the penis, and the scrotum. The testes contain many <u>seminiferous tubules</u>, which are lined by a <u>germinal epithelium</u> consisting of germinal elements (spermatogonia, spermatocytes, and spermatids) and sustentacular cells (Sertoli cells). Lying between the seminiferous tubules are the interstitial cells of Leydig which produce the male sex hormones (androgens). When sperm leave the seminiferous tubules they pass through the following series of ducts:

#### **Ducts**

Characteristics

- 1. <u>tubuli recti</u> short, straight tubules lined by cuboidal or columnar epithelium (Sertoli cells); site of fluid secretion.
- 2. <u>rete testis</u> labyrinth of anastomosing channels in the mediastinum lined by cuboidal or low columnar epithelium, each cell of which has a single cilium; the rete testis is a site of fluid secretion.
- 3. <u>efferent ducts</u> (ductuli efferentes) pseudostratified epithelium with alternating patches of ciliated columnar and cuboidal cells, major site of fluid resorption, smooth muscle in wall of ducts.
- 4. <u>ductus epididymis</u> long coiled duct with thin smooth muscle coat and a pseudostratified epithelium; columnar cells (called principal cells) which bear non-motile processes known as stereocilia are interspersed with rounded basal cells (found near the basement membrane); epididymis is site of fluid absorption and sperm storage and maturation.
- 5. <u>ductus deferens</u> thick muscular wall (to move spermatozoa toward ampulla) lined by pseudostratified columnar epithelium with some stereocilia.
- 6. <u>ampulla</u> dilated portion of ductus deferens.
- 7. <u>ejaculatory duct</u> narrower than ampulla; runs through prostate gland to empty into urethra.

The male sex accessory glands are the paired seminal vesicles, the prostate gland, and the paired bulbourethral glands. The duct of each seminal vesicle unites with the ampulla of a ductus deferens to form a common ejaculatory duct. The prostate gland surrounds the ejaculatory duct and the prostatic urethra, and secretes into the latter.

#### **TESTIS AND EPIDIDYMIS**

#### <u>#56 Testis , Human, Adult, H&E</u>

Identify the following structures at low magnification  $\underline{\text{tunica albuginea}}$  - the fibrous capsule surrounding the testis. The mediastinum is the mass of acidophilic connective tissue at one pole through which the major vessels enter and leave the testis (not visible on this slide). The rete testis is located in the mediastinum.

At higher magnification identify the germinal elements (<u>spermatogonia</u>, <u>spermatocytes</u> and <u>spermatids</u>) and sustentacular (<u>Sertoli</u>) cells in the seminiferous tubules. Only the Sertoli cells and spermatogonia (usually with interphase nuclei) rest on the basement membrane. The larger <u>primary spermatocytes</u> lie on the luminal side of the Sertoli cells and are frequently in some stage of the prolonged prophase of the first meiotic division. <u>Secondary spermatocytes</u> rapidly undergo the second meiotic division and are therefore rarely seen. During <u>spermiogenesis</u> the <u>spermatids</u> are remodeled into streamlined motile cells, the spermatozoa. The entire process of gamete production (i.e., spermatogonia to spermatozoa) is known as <u>spermatogenesis</u>. The germinal elements characteristically occur in small associations of synchronized cells. Beneath the basement membrane of the tubules note the myoid cells (myoepithelium) with their pale-staining elongated nuclei.

In the interstitium (between the seminiferous tubules) identify Leydig cells, which are large eosinophilic cells. Why are they eosinophilic?

#### #57 Testis and Epididymis, (H&E)

#### Be sure that you distinguish the testis and the epididymis.

The <u>epididymis</u> is the site of maturation and the storage of spermatozoa. It is a coiled tube lined by pseudostratified epithelium with long microvilli (often called stereocilia, but they are not motile). Sperm are stored in the tail (cauda) of the epididymis.

Note: For the histological characteristics of the <u>efferent ductules</u> see examples in textbooks or online.

#### **DUCTUS DEFERENS**

#### **#58 Ductus Deferens, Human, two sections: H&E and trichrome (Masson)**

Note the similarity of the lining epithelium of the ductus deferens with that of the epididymis. Characteristic of this organ is the stellate appearance of the lumen, and thick muscularis. The muscularis consists of inner longitudinal, middle circular, and outer longitudinal layers. Observe the arteries, veins and nerves that surround and penetrate the ductus deferens.

#### SEMINAL VESICLE

#### #60 Seminal Vesicle, Human, Age 34, H&E

The highly folded lumen of the <u>seminal vesicle</u> appears as separate cavities when the organ is sectioned. Note that there are no discrete secretory alveoli in the seminal vesicle; instead, the entire lining membrane of the saccular gland is thrown into a series of complex, high, thin folds. The lining epithelium is generally simple columnar or pseudostratified, and basal cells

are frequently seen, as in the epididymis and ductus deferens. The lamina propria contains connective tissue and smooth muscle cells. The seminal vesicle is embryologically derived from the ductus deferens, and like the latter, it has a prominent muscularis. This provides for the expulsion of seminal vesicle fluid during ejaculation. The acidophilic secretory material in the lumen of the gland is rich in fructose, and this apparently serves as an energy source for spermatozoa following ejaculation. Contrary to the implications of its name, the seminal vesicle is not a site of spermatozoa storage.

# **PROSTATE GLAND**

#### #59 Prostate, Human Age 55; 2 sections: Masson, and H&E

Examine the Masson-stained section. At one surface, a prominent fold represents the cut surface of the <u>prostatic urethra</u>. Also evident are the elongate tubules forming the parenchyma of the gland, and also the dense fibrous connective tissue capsule. Locate the region of the prostatic urethra, and study its lining epithelium. Compare its <u>transitional epithelium</u> with the epithelium lining the ducts and glands of the prostate, which can be cuboidal, columnar or pseudostratified. The tubulo-alveolar glands of the prostate are embedded in an abundant stroma of fibro-elastic connective tissue, which is interlaced, with strands of <u>smooth muscle</u>. Numerous <u>concretions</u> (<u>corpora amylacea</u>) occur in the lumen of the glands and ducts, and these tend to increase with age. Fixation is much better in the H & E sections, and it should be studied for the structure of the lining epithelium of the glands.

#### PENIS WITH PENILE URETHRA

#### #55 Corpus Spongiosum, Human H&E

The <u>corpora cavernosa</u> have been dissected away from the rest of the penis. Examine the central <u>penile urethra</u>, and also the surrounding blood-filled vascular sinuses that comprise the erectile tissue of the <u>corpus spongiosum</u>. Note that the lining epithelium of the penile urethra has a stratified columnar or stratified cuboidal appearance. Study the erectile tissue surrounding the urethra, and observe that the trabeculae between blood sinuses contain smooth muscle and connective tissue fibers. The connective tissue capsule surrounding the corpus spongiosum is not as thick as that surrounding the <u>corpora cavernosa</u> of the penis.

#### **ELECTRON MICROGRAPHS**

Be sure that you examine the electron micrographs.

#### **QUESTIONS**

- 1. Review the process of spermatogenesis and spermiogenesis.
- 2. What is the effect of castration on the accessory sex glands (prostate and seminal vesicles)?
- 3. Where is the primary source of testosterone?
- 4. Where is the principal site of storage of spermatozoa in the male reproductive system?
- 5. Follow the passage of spermatozoa from the seminiferous tubules of the testis up to ejaculation.

- 6. Which organs are the major sources of seminal fluid?
- 7. What are the components of the blood-testis barrier and what is its significance?

# FEMALE REPRODUCTIVE SYSTEM

## OVARY, REPRODUCTIVE TRACT, PLACENTA, MAMMARY GLAND

### Learning objectives:

- 1. Understand and identify the components of the female reproductive system.
- 2. Understand and recognize the stages of follicular development in the ovary. Be aware of the hormonal function of the ovary.
- 3. Understand the effects of the hormonal environment on the endometrium.
- 4. Know the structure and function of the placenta.
- 5. Be able to relate the appearance of the mammary glands to their functional state.

## OVARY

### <u>#61 Ovary.</u>

Note: There are 3 sections of ovary on this slide. Examine at low power, and note the general division of the ovary into an outer cortex containing follicles in various stages of development and an inner medulla containing numerous blood vessels and dense fibrous connective tissue.

### Identify;

<u>Lining epithelium</u> (classically called "germinal epithelium") - a simple cuboidal covering the ovary, continuous with the mesothelium of the peritoneum.

<u>Primordial follicles</u> - 1<sup>o</sup> oocytes surrounded by a single layer of squamous granulosa cells. This is a resting stage.

<u>Primary follicle</u> - 1<sup>0</sup> oocyte surrounded by cuboidal or columnar granulosa cells, first as a single layer, and then multi-layered. Theca forms outside this. Zona pellucida surrounds oocyte. These are growing follicles

<u>Secondary or antral follicles</u> - 1<sup>o</sup> oocyte surrounded by granulosa cells among which fluidfilled spaces are coalescing into a single space, or antrum. Outside the basal lamina of the granulosa layer the theca has differentiated into a theca interna and a theca externa.

<u>Mature preovulatory (Graafian) follicle</u> - characterized by a very large, central antrum. Zona pellucida is very conspicuous. 1<sup>o</sup> oocyte is surrounded by a layer of granulosa cells (the corona radiata) and rests on a small mound of granulosa cells called cumulus oophorus.

<u>Atretic follicles</u> - Note that follicles may undergo atresia during any stage of development. Atresia is often first recognized in the granulosa cells; the nuclei become apoptotic and there is a loosening of the cells.

 $\underline{Corpus \ luteum} - A \ corpus \ luteum \ is the follicular \ cells (both granulosa \ and \ luteal) of an ovulated follicle that have been luteinized. These form a large, steroid-producing organ.$ 

<u>Corpus albicans</u> – This is the connective tissue scar remaining from a degenerated corpus luteum.

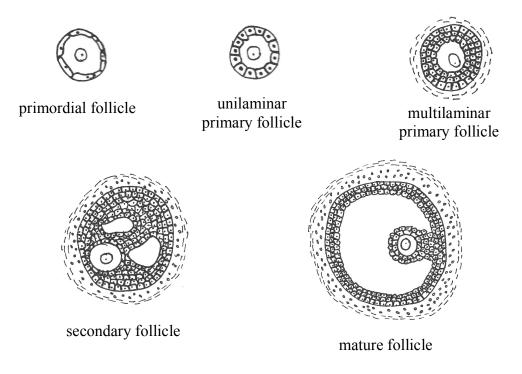

## #63 Ovary, Adult Human, H&E

Note the scarcity of primary follicles, suggesting that this ovary is from an older woman. Identify a corpus albicans (the connective tissue scar remaining from a degenerated corpus luteum, albicans, pl. corpora albicantia).

This section contains a recently formed, corpus luteum that dominates the ovary. Notice the folding of its wall and the large central cavity filled with coagulum. Identify the two primary cellular components of the corpus luteum: the <u>granulosa lutein</u> and <u>theca lutein</u> cells. Notice the relationships of these two cell types to each other and to the vascularization of the developing corpus luteum. The theca lutein cells follow the pathways of the invading blood vessels.

## #64 Ovary, Adult Human, Corpus Luteum of Pregnancy

Compare the development of this corpus luteum of pregnancy (probably from the first trimester) with that of the recently formed corpus luteum of slide #63. Note particularly the increase in thickness of the granulosa luteal (luteal and lutein are equivalent terms) layer, as compared to the thin, peripheral zone of theca luteal cells. The extensive vacuolization of the granulosa luteal cells is due to the extraction of its abundant lipid droplets. This reflects the importance of the corpus luteum (particularly the granulosa lutein cells) as the primary ovarian source of the steroid hormone progesterone.

What is the primary ovarian source of estrogenic hormones?

What are the fine structural specializations of ovarian cells involved with the production of steroid hormones?

Be certain that you understand the changes that occur within the follicle during follicular development.

Consider the hormones of the anterior pituitary involved in follicular growth and ovulation.

## **UTERINE TUBE (FALLOPIAN TUBE)**

### #68 Uterine Tube, Human, H&E

There are sections taken from the ampulla of two uterine tubes: one in the middle of the menstrual cycle and the other, 2.5 months pregnant. Note the highly convoluted surface of the mucosa; these folds decrease progressively from the ovarian (infundibular) end of the tube to the uterine (isthmus) portion.

The muscularis becomes progressively thicker toward the uterine end of the tube. Ciliary beating is the mechanism of movement of the ovum toward the uterus. Identify both ciliated and secretory epithelial cells on the mucosal surface. The uterine tubes are a common site of occlusion after gonorrhea, thus producing sterility.

In which portion of the uterine tube does fertilization occur?

## UTERUS

### #65 Uterus, Human Pre-ovulatory or Proliferative State, H&E

Identify the specialized uterine mucosa (<u>endometrium</u>) and the muscularis (<u>myometrium</u>). The endometrium is characterized by its cyclic changes under the influence of ovarian hormones, and it is important to understand the interrelationships among the pituitary, ovary and uterus during different stages of the menstrual cycle. The proliferative stage follows menstruation and is characterized by the repair of the endometrium and the proliferation of relatively straight, tubular uterine glands. Note the rather dense, cellular appearance of the endometrial stroma (region between glands) at this stage. Coiled endometrial arterioles are not readily evident during the proliferative stage.

What is the primary ovarian hormone stimulating the endometrium during this stage?

### #66 Uterus, Human, Secretory or Progravid Stage, H&E

Note the marked difference in the thickness of the endometrium as compared to the that in the proliferative state. There has been a considerable increase in glandular development, characterized by their convoluted and "saw-toothed" appearance in sections. The glands are frequently distended by a lightly acidophilic secretion rich in glycogen and this serves as an important source of nutrients to the developing embryo prior to implantation. Note the <u>coiled arterioles</u> in the endometrium, and be certain that you understand the significance of the arterial supply to the endometrium. Distinguish between the compact, <u>spongy</u>, and <u>basal zones</u> (<u>stratum basale</u>) of the endometrium. Note: the compact and spongy zones together make up the <u>stratum functionale</u> (the <u>decidua</u>).

What is the dominant ovarian structure during the secretory stage?

Which ovarian hormone is necessary for the maintenance of the secretory stage of the endometrium?

Which zones of the endometrium may be lost during menstruation?

Be certain that you understand the endocrinological and histological basis for menstruation.

### **CERVIX UTERI**

### #67 Cervix, Human

Distinguish the <u>endocervix</u> which is lined by typical cervical epithelium and containing glands, and the <u>ectocervix</u>, the portion of the cervix projecting into the vaginal lumen which is lined by a thickened, basophilic, stratified squamous epithelium. Locate at higher magnification some of the mucus-secreting epithelial cells, which line the cervical mucosa. Note the pale-staining, supra-nuclear areas in these cells. Note also the abrupt transition between the simple columnar epithelium of the endocervix and the stratified squamous epithelium of the ectocervix. The bulk of the wall of the cervix is made up of bundles of smooth muscle interlaced with connective tissue.

What are some of the possible functions of cervical mucus?

In what other regions of the body does one observe an abrupt junction between simple columnar and stratified epithelia?

## PLACENTA

The placenta may be defined as an apposition or fusion of the fetal membranes with the uterine mucosa for the purpose of physiological exchange. The period of placentation is initiated by the attachment of the blastocyst to the endometrium, and it is terminated by the delivery of the newborn infant at the time of parturition. The placenta is the <u>first</u> organ to be differentiated, and performs functions analogous to those of the <u>lung</u> (gas exchange), <u>intestine</u> (nutrient absorption), <u>kidney</u> (excretion and ion regulation), <u>liver</u> (synthesis of serum proteins, steroid metabolism), <u>pituitary</u> (synthesis of hormones including gonadotropic and prolactin-like hormones), and <u>gonads</u> (incomplete synthesis of progestins and estrogens).

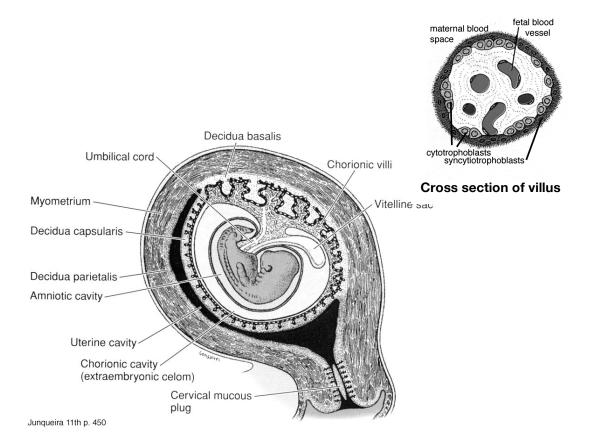

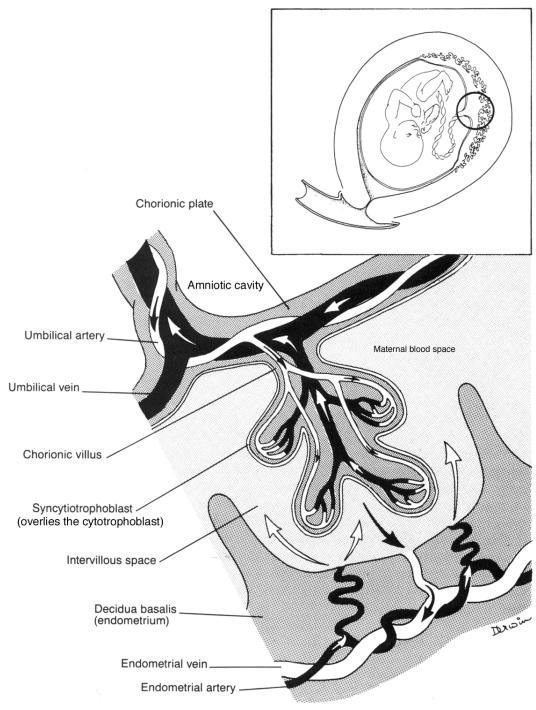

Cormack's Essen. Histol. p. 368

### **#98 Placenta, Human, 2.5 months**

Only the fetal surface of the placenta is present on this slide, so that the attachment of the fetal villi to the uterus cannot be studied. The fetal portion of the placenta consists of the chorionic plate, composed of an outer layer of trophoblast and an inner layer of vascularized extraembryonic mesodermal connective tissue. The bulk of the placenta fetalis consists of outgrowths of villi from the surface of the chorionic plate. The villi are sectioned in many different planes, and their attachment to the chorionic plate may not be evident. Attached to the inner (fetal) surface of the chorionic plate is the <u>amnion</u>, consisting of an inner squamous amniotic epithelium and an outer layer of avascular mesoderm.

Study the chorionic villi in detail, and identify all of the layers that separate the maternal and fetal blood. These are:

- 1. <u>syncytiotrophoblast</u> (outermost layer, derived from cytotrophoblast; lines maternal blood space)
- 2. <u>cytotrophoblast</u>, which may be reduced in places
- 3. basement membrane of the trophoblast
- 4. fetal connective tissue, which may be greatly reduced in the region of apposition of the underlying fetal capillaries to the trophoblast and
- 5. fetal capillary endothelium and its basement membrane.

It is through these layers or separation membrane that gases, nutrients, metabolites and other substances must traverse from one circulation to the other. In life maternal blood fills the intervillous space, but it is generally washed out during tissue preparation.

Mitotic figures are occasionally seen in the cytotrophoblast, but not in the syncytiotrophoblast. Note the loose appearance of the cells forming the cores of the villi, and compare this with the condition in the villi at 6 months gestational age. Occasional nucleated fetal red blood cells, characteristic of earlier stages, can still be observed in the fetal vessels of the villi.

### #100 Placenta, Human, 6 months

Considerable branching and diminution of the chorionic villi has occurred. Note the abundance and location of the fetal capillaries, the sparsity of the cytotrophoblast and the nature of the syncytiotrophoblast. There are portions of syncytiotrophoblast (syncytial knots) floating free in the maternal blood. There is no endometrial tissue in this slide.

Be certain that you know the layers that form the separation between fetal and maternal blood in the placenta.

What is the placental source of human chorionic gonadotrophin (HCG)?

What fluid bathes chorionic villi?

## BREAST

The mammary gland is a cyclic organ, varying in size and structure in response to hormones from the adrenal, ovary and pituitary. The two slides in your collection represent two of the extremes normally encountered. You should realize that this gland is normally subject to a great deal of variation.

## #70 Breast, Post-menopausal, Human (H&E)

The breast contains a duct system, lobes, and lobules. This network of ducts begins at the nipple with the excretory lactiferous duct which branches as it extends into the collagen and adipose tissue of the breast. The duct system branches until it eventually branches into terminal duct lobular units. The terminal duct lobular unit consists of: interlobular stroma, interlobular duct, terminal duct and acini, and surrounding fat. Identify these units on low power. With higher power, note that the ducts and acini are lined by simple cuboidal or columnar epithelium and surrounding myoepithelial cells.

Note: The mammary gland in the prepubertal female and male has a similar appearance. That is, there is abundant connective tissue with embedded lactiferous ducts, ending in minimal lobule formation

## #69 Breast, Lactating, Human (Osmium fixation)

Unsaturated lipid in the apical cytoplasm of the <u>alveolar cells</u> and in the milk in the lumina is stained black by reduced osmium tetroxide. Because osmium penetrates very poorly, the tissue is well stained only at the periphery of the section. The gland is separated into lobules by dense connective tissue that is continuous with the dermis. The connective tissue surrounding the alveolus is much more delicate (although compressed here) and is continuous with the papillary layer of the dermis. The secretory alveoli are very well supplied with capillaries.

What are the major hormones that are responsible for the cyclic changes in the mammary gland?

## **ELECTRON MICROGRAPHS**

Examine the electron micrographs.

# **ANSWERS TO QUESTIONS**

## **INTRODUCTION TO MICROSCOPY – CELLS, ORGANELLES, MITOSIS**

### #107 Pancreas. Acid fuchsin-toluidine blue

What subcellular organelle is responsible for attracting the basic stain? *Rough endoplasmic reticulum*. How do you account for the acidophilia in the apical compartment? *The secretory granules contain zymogen granules with positively charged groups*.

### #103 Kidney, PAS

What structures are seen with the electron microscope in these stained areas? *Glycocalyx at apex and basal lamina at base* 

### #115 Gall bladder, H&E

Why are the microvilli not visible on all cells lining the lumen? Depending on the orientation of the section, certain cellular components may not be visible in all cells.

## QUESTIONS

- 1. What are serial sections and why are they important? A continuous series of sections, which reveal structures in three dimensions. Serial sections are important for visualizing the three dimensional structure of the tissue in order to differentiate artifact from pathology.
- 2. What is the relationship between heterochromatin and the synthetic activity of DNA? *Heterochromatin is transcriptionally inactive DNA. A euchromatic nucleus is relatively unstained because the genetic material is being read.*
- 3. Where is the site of synthesis of ribosomal RNA? *The nucleolus*.
- 4. What is the function of mitochondrial cristae? *Site of enzymes related to ATP production.*
- 5. What is the functional significance of the Golgi complex? *Site of posttranslational modifications, packaging, and sorting of proteins.*
- 6. How many membranes comprise the nuclear envelope? *Two*. The wall of a mitochondrion? *Two*.
- 7. What are the cytological and functional differences between cilia and microvilli? *Cilia are motile microtubule based structures; microvilli are non-motile actin based structures.*
- 8. Know the structural characteristics and functional significance of the following organelles and inclusions: nucleus, nucleolus, ribosomes, endoplasmic reticulum (two types), mitochondria, Golgi apparatus, lysosomes, microtubules, cilia, microvilli, glycogen, lipid, peroxisomes. Which of these require more than pure light microscopy for their identification? What additional techniques can be used?

| Structure                | Structural characteristics   | Function   |
|--------------------------|--|--|
| Nucleus                  | Surrounded by a double membrane.<br>Appearance varies due to amount of<br>heterochromatin and euchromatin.<br>Contains the darkly staining<br>nucleolus. Visible with light<br>microscopy. | Contains DNA. "Brain of the cell."   |
| Nucleolus                | Darkly staining round structure inside the nucleus.  | Site of transcription of RNA   |
| Ribosomes                | Tiny round structures, can be found<br>on the surface of the RER or free in<br>the cytoplasm   | Translation of RNA and protein synthesis   |
| Endoplasmic<br>Reticulum | Internal membrane surrounding a<br>lumen. The membrane of the RER is<br>studded with ribosomes, while the<br>membrane of the SER is not.   | RER – protein synthesis<br>SER – lipid biosynthesis  |
| Mitochondria             | Two membranes. The inner<br>membrane has folds called cristae  | Provides energy for the cell   |
| Golgi apparatus          | "Pancake-like" stacks of membrane<br>bound sacs called cisternae. Has a<br>cis and a trans face.   | Collects, sorts,<br>packages, and secretes<br>proteins. Proteins are<br>taken in by the cis side<br>and exit from the trans<br>side. |
| Lysosomes                | Tiny, round vesicles.  | Breaks down waste products of the cell.  |
| Microtubules             | Hollow tubes   | Transport of vesicles,<br>cilia motility, cell<br>division.  |
| Cilia                    | "Hair-like" projections from the<br>apical surface of some types of<br>epithelium. Contain basal bodies<br>that appear as a line between apical<br>surface and cilia.                      | Help move luminal<br>contents along epithelial<br>border.  |
| Microvilli               | Small projections that form the brush<br>border of some types of epithelium  | Increase the cell surface area to aid absorption   |
| Glycogen                 | Stains red/dark pink with PAS stain  | Energy storage   |
| Lipid                    | Lipid is typically seen as an empty<br>space on a slide because it is<br>dissolved during the fixation process.  | Energy storage   |
| Peroxisomes              | Tiny, round vesicles   | Filled with hydrogen<br>peroxide which breaks<br>down fatty acids.   |

## **EPITHELIUM**

## **#115 Gallbladder, Human. H&E**

Why do the nuclei appear at different levels in tangential sections? Depending on the orientation of the tissue during sectioning, the orientation of the cells on the slide can appear different than the orientation of the cells in tissue.

### #101 Small intestine (PAS and hematoxylin)

What is the basis for the PAS stain? Most carbohydrates react with periodic acid to produce aldehydes, which convert the colorless Schiff reagent to pink, or magenta.

### **#102 Small intestine, (Bodian/silver)**

What types of intercellular junctions are commonly found in epithelia? Junctional complexes (tight junctions plus zonula adherens), desmosomes, gap junctions

### #5 Trachea

Identify the two major types of cell that reach the lumen. What are their characteristics? *Simple columnar ciliated epithelial cells and goblet cells (appear empty)*. What is responsible for the eosinophilic line at the apex of the majority of the cells? *Basal bodies* 

### #33 Esophagus, H&E

Which part of the slide image corresponds to the esophageal lumen? The bottom of the image would correspond to lumen of the esophagus because the epithelium is oriented facing the bottom of the image.

## NERVE

### **#85 Spinal Cord, Cross section (Nissl stain)**

How is the structure of the dorsal side of the spinal cord different from the ventral side? *The ventral horns are more rounded. The cell bodies in the ventral horn are larger because they are involved in motor function. In this slide ventral is at the bottom of the image.* 

To what structures at the electron microscopic level do the Nissl bodies correspond? *RER, free ribosomes* 

What are the three layers of meninges? *Dura mater (outermost), Arachnoid matter, Pia mater (inntermost).* Is there anything inside the central canal? *Cerebrospinal fluid* 

### **#83** Thoracic Sympathetic ganglion, Human

What is the functional consequence of the location of these neurons (that is, the parasympathetic ganglion) near the target organ? Nerve impulses reach the target organ more quickly via the parasympathetics than sympathetics. Impulses move more slowly along unmyelinated axons, and the unmyelinated postganglionic axons are much shorter in the parasympathetic system than the sympathetic system.

### #39 Colon, (H&E, thin plastic section)

Locate neuronal cell bodies within the ganglia. What other types of cell would you expect to find in these ganglia? *Glia* 

## #80 Sciatic Nerve, 2 sections (Cajal)

Find some <u>nodes of Ranvier</u>. What is their role? Site where depolarization occurs in myelinated nerves

## PERIPHERAL NERVES

## #113 Artery, vein and nerve, primate (H&E)

What are the cells within the nerve whose nuclei are stained? Schwann cells, fibroblasts

## MUSCLE

## **SKELETAL MUSCLE**

### #3 Muscle and tendon junction, H&E

Define a <u>sarcomere</u>. Be sure you know what the electron microscope has revealed about its fine structure. Know the structural changes that occur in a sarcomere during contraction and the theory that has evolved from electron microscopic studies to explain muscle contraction. A sarcomere is the basic contractile unit of a muscle cell, repeating sarcomeres comprise a myofibril. The Z-bands are considered the ends of a single sarcomere, with the H-band in the center. As the muscle contracts, the Z-bands move closer together and the I-band and H-band shorten in length as the actin thin filaments are moved along the myosin thick filaments. The A band remains the same length because the length of the myosin unit does not change.

## CARDIAC MUSCLE

### #17 Heart, (Mallory-Azan)

What is the position of the nuclei? *Central.* Do the myofibrils pass through intercalated discs? *No.* How can you distinguish cross sections of cardiac muscle fibers from those of skeletal muscle fibers? *Central nuclei, intercalated discs, branching fibers* 

## **SMOOTH MUSCLE**

### **OPTONAL: #102 small intestine (Bodian/silver)**

Note that when the muscle cells are cut in cross section, there are interruptions in the basal laminae. What is responsible for these discontinuities? *Gap junctions* 

## QUESTIONS

1. Why do smooth muscle fibers in cross section have different diameters and why do some of these fail to show nuclei? Smooth muscle cells have tapered ends. Since the cells interdigitate different diameters would be revealed in a particular plane of section and the plane of section does not always go through the nucleus.

2. Are myofibrils or sarcomeres present in smooth muscle fibers? No

## **CONNECTIVE TISSUES**

## ADIPOSE CONNECTIVE TISSUE

### **#16 Aorta, Cross Section**

Where is the majority of brown fat found in humans? *In newborns on the upper back, functioning in temperature regulation.* 

### QUESTIONS

1. Are reticular fibers distinguishable in tissue stained with H&E? No

2. Why do adipocytes appear empty? Lipid is lost in tissue preparation.

## **CARTILAGE, BONE, BONE DEVELOPMENT**

## ELASTIC CARTILAGE

### <u>#6 External Ear (Elastin Stain)</u>

Where else does elastic cartilage occur in the body? Eustachian tube and epiglottis.

### QUESTIONS

1. What are the mechanisms of cartilage growth? Appositional and interstitial growth

2. What is the distribution of blood vessels in cartilage, and how does this relate to the nutrition of cartilage? *Blood vessels are found only in the perichondrium*. *Nutrition by diffusion through ground substance* 

## BONE

### **DECALCIFIED BONE**

### #11 Rib, Cross Section. (H & E)

The <u>cementing lines</u> that delimit the Haversian systems may appear refractile or slightly basophilic. What accounts for this basophilia? *Proteoglycans*.

## QUESTIONS

- 1. What structures are found within Haversian canals? Capillaries and nerves
- 2. Is the osseous lamella adjacent to the Haversian canal the youngest or the oldest lamella of a particular osteon? *The youngest*

|              | Cartilage  | Bone   |
|--------------|--|--|
| Morphology   | Formed by chondroblasts.<br>The extracellular matrix is<br>comprised of collagenous and<br>elastic fibers and a ground<br>substance of GAGs,<br>particularly chondroitin<br>sulfate. Chondrocytes are<br>embedded in the matrix.<br>Cartilage is surrounded by<br>perichondrium. | Formation and remodeling is<br>done by osteoblasts and<br>osteocytes. Bone is a<br>calcified connective tissue<br>containing both an inorganic<br>and organic component. The<br>inorganic component is<br>comprised of calcium<br>phosphate salts and<br>hydroxyapatite crystals. The<br>organic component is mainly<br>collagen. Osteocytes are<br>found in lacunae, which are<br>part of Haversian systems.<br>Bone is surrounded by<br>periosteum |
| Function     | Shock absorption, reduction<br>of friction at joints, support of<br>tracheal and bronchial tubes,<br>shape and flexibility of<br>structures such as the ear and<br>nose.   | Protection against mechanical<br>damage, movement, shape,<br>mineral storage, production of<br>blood cells (in the marrow).  |
| Blood supply | Avascular, permeable to nutrients and waste.   | Vascularized. Not permeable to nutrients and waste.  |

Be sure you know how cartilage and bone differ morphologically, functionally, and with respect to blood supply.

## **BONE DEVELOPMENT**

## **ENDOCHONDRAL OSSIFICATION**

## #97 Finger, human, 2 mos. (H&E)

What structure in mature bone is created by the zone of resportion? The marrow canal

## **QUESTIONS**

1. What are the differences between intramembranous ossification and endochondral ossification?

Intramembranous ossification: does not use a cartilage framework, bone develops directly on or within mesenchyme. Bone growth is appositional. Found in irregular bones such as the bones of the skull.

Endochondral ossification: replaces a preexisting cartilage framework. The bone lengthens through interstitial growth and changes diameter through appositional growth. Found in long bones.

## **CARDIOVASCULAR SYSTEM**

## **HEART**

## #17 Heart, Sagittal Section (Mallory-Azan)

Is the myocardium thicker in the atrium or ventricle? Why? *The myocardium is thicker in the ventricle. The ventricle must create more force when contracting to deliver blood to the lungs (right ventricle) or the entire body (left ventricle), whereas the atrium only has to deliver blood to the ventricle.* 

## **QUESTIONS**

1. What are the three layers of the heart? Endocardium (inner), myocardium (middle, comprised of cardiac muscle), epicardium (outer).

2. What types of capillaries are depicted on the covers of this manual and where might such capillaries be found? Front cover (*fenestrated: endocrines, mucosa of gut, gall bladder*) and inside the back cover (*continuous: muscle, brain, lung*)

## **BLOOD, HEMATOPOIESIS & BONE MARROW**

Be sure you know the biochemical composition of the cytoplasmic granules of neutrophils (polymorphonuclear leukocytes), eosinophils, and basophils.

| Cell Type  | Granules   |
|------------|--|
| Neutrophil | Specific granules: alkaline phosphatase, collagenase, lactoferrin,       |
|            | lysozyme, nonenzymatic antibacterial basic protiens                      |
|            | Azurophilic granules: acid phosphatase, alpha-mannosidase,               |
|            | arylsulfatase, beta-galactosidase, beta-glucuronidase, cathepsin, 5'-    |
|            | nucleotidase, elastase, collagenase, myeloperoxidase, lysozyme, cationic |
|            | antibacterial protiens   |
| Eosinophil | Acid phosphatase, arylsulfatase, beta-glucuronidase, cathepsin,          |
|            | phospholipase, RNase, eosinophilic peroxidase, major basic protein       |
| Basophil   | Eosinophilic chemotactic factor, heparin, histamine, peroxidase          |

## **QUESTIONS**

What is the functional significance of the cytoplasmic staining affinities of the basophilic erythroblast, polychromatophilic erythroblast, normoblast and erythrocyte?
 <u>Basophilic erythroblast</u> - ribosomes predominate for production of hemoglobin and transferrin receptors.
 <u>Polychromatophilic erythroblast</u> - hemoglobin synthesis beginning.
 <u>Normoblast</u> - hemoglobin fills cytoplasm, pyknotic nucleus.
 <u>Erythrocyte</u> - anuclear cell, hemoglobin fills cytoplasm.

- 2. Is the nucleus more intensely basophilic in an erythroblast or a normoblast? *Normoblast* What is the significance of these nuclear changes? *Erythroblasts are cells in which DNA is transcribed; the chromatin is no longer active in the normoblast.*
- 3. What is the origin of platelets? *Megakaryocyte*

## **LYMPHOID TISSUES**

Aggregates of lymphocytes are most common in the small intestine (Peyer's patches) and in the vermiform appendix. Are these aggregates encapsulated or unencapsulated? *unencapsulated* 

- 1. Which lymphatic organs have afferent lymphatic vessels? Lymph nodes
- 2. How do lymphocytes enter:
  - a. lymph nodes high endothelial venules
  - b. MALT high endothelial venules

3. What are the components of the blood thymic barrier? *a perivascular connective tissue sheath containing macrophages, a basal lamina, and an epithelioreticular cell sheath* 

4. Which of the lymphoid organs filters blood rather than lymph? spleen

## **RESPIRATORY SYSTEM**

## **#88 Trachea and Esophagus**

What criteria do you use to distinguish between the esophagus and the trachea? *Different types of epithelium, absence of cartilage rings in esophagus* 

## QUESTIONS

- 1. What is the distinctive structural component of the wall of the trachea? Cartilage rings
- 2. What does the EM demonstrate regarding the air-blood barrier? *Capillaries are interposed* between epithelial lining cells of adjacent alveoli
- 3. What are the features that distinguish bronchi from bronchioles? *See chart at beginning of lab description.*
- 4. What is the importance of elastin in the respiratory system? Allows for expandability and return to original volume during expiration.
- 5. Which cells are responsible from keeping the lungs free from obstructing particulate matter? *Macrophages (dust cells)* How do they carry out this function? *Phagocytosis*

## <u>SKIN</u>

- 1. What are the cell junctions in the stratum spinosum? *Desmosomes*
- 2. Where are the melanocytes located? *Stratum basale*

### **URINARY SYSTEM**

#### #51 Kidney, PAS & Hematoxylin

What is the functional significance of the occurrence of a brush border in the proximal tubule? *The brush border increases the surface area, facilitating the reabsorption that occurs in the proximal tubule*What is the functional significance of the occurrence of a brush border in the proximal tubule? *Expanded apical surface maximizes reabsorption* 

#### **#49 Kidney, Human, H&E**

What are the components of the arterial portal system of the kidney? Afferent arteriole, glomerular capillaries, efferent arteriole

What are the components of the blood urinary barrier in the glomerulus? *endothelial cell cytoplasm (fenestrations); three-part glomerular basement membrane composed of type IV collagen and polyanionic glycosaminoglycans; slit-diaphragms extending from the podocytes.* 

### **GASTROINTESTINAL SYSTEM I**

### TONGUE, ESOPHAGUS, STOMACH, SMALL AND LARGE INTESTINE

#### #33 Junction of Esophagus and Stomach, Human.

How can you diagnose whether you are looking at the upper or lower portion of the esophagus? By the presence and/or proportion of skeletal muscle.

#### **#35 Stomach and Duodenum**

To what ultrastructural feature does the striated border correspond? Microvillus border.

#### #101 (PAS) Small Intestine.

In the lamina propria there are macrophages with irregular-sized PAS-positive inclusions. There are also mast cells. What accounts for the intense PAS-positivity of these cells? *Carbohydrate groups* 

### **GASTROINTESTINAL SYSTEM II**

### SALIVARY GLANDS, LIVER, GALL BLADDER, PANCREAS

### <u>#115 Gall bladder, H & E</u>

Bile is released under stimulation from the small intestine. What hormone is responsible for this? *CCK*.

## QUESTIONS

1. Why can the liver be characterized as both an exocrine and endocrine organ? Secretion of bile into ductules, release of products into sinusoids (bloodstream)

2. What are the secretory products of the exocrine pancreas? *Digestive enzymes: trypsinogen, lipase, amylase, etc., in inactive state* 

3. What is the major factor controlling insulin secretion? *blood glucose levels*.

## **ENDOCRINE GLANDS**

## PITUITARY GLAND

## <u>#74 Pituitary, Human. H & E</u>

What kinds of cells are in the neurohypophysis? Pituicytes (glia), endothelial cells

## **#75 Pituitary, Human (Chrome-hematoxylin and Phloxin)**

What do Herring bodies represent? *Sites for storage or degradation of neurotransmitters.* What hormones might you expect to find in these structures? *Vasopressin (antidiuretic hormone) and oxytocin.* 

Where are the hormones of the neurohypophysis synthesized? Hypothalamus.

## ADRENAL GLAND

## **#71 Adrenal, Human, dichromate fixation**

What hormone is produced by the zona glomerulosa? *Mineralocorticoids* By the zona fasciculata? *Glucocorticoids (cortisol in humans)* By the zona reticularis? *Weak androgens.* By the medulla? *Catecholamines: Epinephrine (adrenaline) and norepinephrine (noradrenalin)* What hormones regulate the function of the cortex? *ACTH, angiotensin II, epinephrine, norepinephrine.* How is medullary function regulated? *Presynaptic nerves and glucocorticoids* 

## QUESTIONS

1. What is the functional significance of the hypothalamo-hypophyseal system? *It allows for rapid and direct delivery of hypothalamic products with releasing and inhibiting* effects *on anterior pituitary cells* 

- 2. What factors control the secretion of parathyroid hormone? *Serum calcium levels*
- 3. What is the consequence of parathyroid hypofunction? Lowered blood calcium level can be life threatening.
- 4. How does parathyroid hormone act? Raises serum calcium levels by acting on osteoblasts that in turn activate osteoclasts (release calcium from bone).

## MALE REPRODUCTIVE SYSTEM

## #56 Testis and Epididymis, Human, Adult, H&E

Why are the Leydig cells eosinophilic? They contain numerous mitochondria.

## QUESTIONS

1. What is the difference between spermatogenesis and spermiogenesis? Spermatogenesis is entire the process of formation of sperm from stem cell to spermatozoan. Spermiogenesis is the maturation process from spermatid to spermatozoan.

2. What is the effect of castration on the accessory sex glands (prostate and seminal vesicles)? *Atrophy*.

3. Where is the primary source of testosterone? The Leydig cells.

4. Where is the principal site of storage and mobility acquisition of spermatozoa in the male reproductive system? *Epididymis*.

5. Follow the passage of spermatozoa from the seminiferous tubules of the testis up to ejaculation. *Seminiferous tubules, tubuli recti, rete testis, ductuli efferentes, epididymis, ductus deferens, urethra.* 

6. Which organs are the major sources of seminal fluid? *Seminal vesicle, prostate gland, bulbo-urethral.* 

7. What are the components of the blood-testis barrier and what is its significance? *Tight junctions between Sertoli cells isolate developing sperm from the vasculature (prevent their immunological rejection).* 

# FEMALE REPRODUCTIVE SYSTEM I

## OVARY

## #64 Ovary, Adult Human, Corpus Luteum of Pregnancy

What is the primary ovarian source of estrogenic hormones? Granulosa cells.

What are the fine structural specializations of ovarian cells involved with the production of steroid hormones? *Mitochondria with tubulo-vesicular cristae, SER, lipid droplets*.

## UTERINE TUBE (FALLOPIAN TUBE OR OVIDUCT)

## #68 Uterine Tube, Human, H&E.

In which portion of the uterine tube does fertilization occur? Ampulla.

## UTERUS

## #65 Uterus, Human Pre-ovulatory or Proliferative State, H&E

What is the primary ovarian hormone stimulating the endometrium during this stage? *Estrogen.* 

## #66 Uterus, Human, Secretory or Progravid Stage, H&E

What is the dominant ovarian structure during the secretory stage? Corpus luteum.

Which ovarian hormone is necessary for the maintenance of the secretory stage of the endometrium? *Progesterone*.

Which zones of the endometrium may be lost during menstruation? *Functionalis (compactum and spongiosum)*.

### CERVIX

### #67 Cervix, Human

What are some of the possible functions of cervical mucus? Impedes sperm entry except in peri-ovulatory period when the mucus in less viscous

In what other regions of the body does one observe an abrupt junction between simple columnar and stratified epithelia? *Gastro-esophageal junction, colo-rectal junction.* 

## PLACENTA

What is the placental source of human chorionic gonadotrophin (HCG)? Trophoblast.

What fluid bathes chorionic villi? Maternal blood

## BREAST

What are the major hormones responsible for the cyclic changes in the mammary gland? *Estrogen and progesterone.* 

# **HISTOLOGICAL TECHNIQUES**

In order to study tissues with a microscope they must be preserved (fixed) and cut into sections thin enough to be translucent. The process of fixation is briefly described in the next section. Fundamentally it consists of a chemical or physical method of killing the tissue and yet retaining characteristic peculiarities of shape and structure. Following fixation, blocks of tissue must be cut into thin sections. One way is to make a firm block by freezing fresh or fixed tissue. Other techniques involve dehydration in alcohols and infiltration with paraffin, or some similar agent - a process called embedding. Sections 3 to 10 microns (3 to 10 thousandths of a millimeter) in thickness are cut on steel knives mounted in an instrument called a microtome, which has a precise mechanical advance.

For electron microscopy the sections are considerably less than one ten-thousandth of a millimeter (0.1 micron,  $\mu$ m) thick. This is accomplished by embedding the tissue in a plastic such as Epon or araldite (epoxy resins) and cutting on special ultramicrotomes equipped with a fine mechanical or thermal advance. Sections are cut with glass or diamond knives and mounted on copper mesh grids.

In some cases, serial sections are required. For this technique, multiple consecutive sections are prepared as slides. Using serial sections allows the 3D structure of the tissue to be visualized. This is especially important in determining whether an abnormality is an artifact of preparation or a pathologic process.

In work with the light microscope, it is difficult to recognize the various components of cells and tissues without differential staining. The stains may react chemically or physically and a wide variation is possible. The staining method can be altered to suit the needs of the examiner in order to accentuate certain tissues or organelles.

Finally, in order to preserve the section which has been made from a block of fixed tissues and stained, it is mounted on a glass slide and covered with a thin cover glass by means of a transparent substance which hardens and seals the preparation to make it permanent. Some tissues are stained and then mounted. More often the tissue is placed on the slide first and then stained. The mounting medium used to attach the coverslip must have a refractive index similar to that of the glass slide and cover slip to prevent distortion.

## FIXATION

This process has two phases: 1) the coagulation or precipitation of the various components of the tissues and cells and 2) their preservation in a state as nearly as possible like the living condition by forming stable chemical compounds. The first phase carries with it an intrinsic source of difficulty and error. The precipitation may be uneven and cause deposits to form where no structure existed in the living cell. These are called "fixation artifacts". The second phase also carries a source of difficulty because the compounds formed by some fixatives will not take up some stains. It has not been possible to find an ideal fixative that 1) penetrates quickly, 2) renders all parts of all cells permanent and 3) allows the use of all kinds of stains. The reason for this is not difficult to understand. The cell is a highly complex mixture of proteins, carbohydrates and fats. The ideal fixative would not only have to form stable compounds with all of these, but also render them insoluble both in fat solvents and in water. Some fixatives not only fail to preserve certain parts of the cell but actually dissolve or destroy them. For example, acetic acid destroys mitochondria. Moreover, some fixatives change the shape and relationship of parts of a tissue by shrinkage.

### Formalin

This is a good general fixative. Its effect is to cross-link membrane proteins by forming covalent bonds. It is made by dilution of commercial formaldehyde (which is a 40% solution of formaldehyde gas in water) in an aqueous phosphate buffer. The usual strength is 10% (or 4% of the gas). It penetrates rapidly, causes little distortion, does not destroy any of the cellular constituents and can be followed by almost all staining methods. It hardens the tissues very slowly, however, and does not protect them from the shrinking agents employed in embedding and sectioning. For this reason it is often combined with other fixing agents.

## <u>Osmium</u>

Osmium tetroxide (OsO4) preserves the cell in a form closer to the living than any other fixative. Its great disadvantage is that it penetrates poorly and cannot be followed by many stains. It is also used as a stain because it blackens fat and various lipid-containing materials such as the myelin sheaths of nerve fibers, and makes them insoluble both in water and in fat solvents. Osmium tetroxide solution, in various buffers, is a standard fixative for electron microscopy.

## EMBEDDING

### Paraffin Embedding

Since water and paraffin do not mix, the first step in embedding with paraffin is to replace the water in the tissues with a solvent that is miscible with paraffin.

<u>Dehydration</u> is the first part of the process. It is usually accomplished by transferring the block of tissue through a series of alcohol-water solutions beginning with 50 percent and running up to water-free or absolute alcohol.

<u>Clearing</u> The alcohol is replaced by Histoclear (a non-toxic substitute for xylol) or cedar oil, which is readily soluble in alcohol, and in turn, is replaced by melted paraffin.

<u>Embedding</u> The actual embedding takes place when the paraffin- infiltrated tissue is placed in fresh paraffin and the latter allowed to cool. It is important to remember that the xylol and other solvents will dissolve the fats of the tissues unless they are fixed by some special chemical such as osmic acid.

<u>Celloidin Embedding</u> Celloidin is dissolved in equal parts of absolute alcohol and ether. The tissue is dehydrated in alcohol in the same way as for paraffin except that it is transferred from absolute alcohol to a dilute solution of celloidin. As the alcohol and ether evaporate, they are replaced by more concentrated celloidin. It is finally hardened in chloroform and stored in 80 percent alcohol. It is a much longer process than paraffin but causes much less shrinkage and distortion. It is used especially in examination of the eye and brain.

<u>Epoxy Embedding</u> Introduction of epoxy embedding media has greatly reduced artifacts due to shrinkage and also has allowed thinner sectioning than was possible with paraffin. The thinner sections (approximately 1 u) may be viewed after staining with the light microscope or may be sectioned thinner and examined by electron microscopy.

### STAINING

Stains react in two general ways: 1) They combined directly with the tissue, or 2) they require that the tissues be treated first with an anchoring substance or mordant. Very few stains can be relied upon to color with the desired selectivity or intensity unless carefully controlled. This may be accomplished by stopping at the desired intensity or removing excess with another reagent.

<u>Selective stains</u> have been found for many of the different parts of the cell and for characteristic elements in the tissues. Much of the selective action is due to the fixation and previous treatment as well as to the subsequent staining and differentiation.

<u>Impregnation</u> is not really a staining process but it is considered as one of the staining methods. The tissues are first placed in a solution of the salt of a heavy metal. The metal is precipitated as a black deposit about certain structures. These stains are especially used for study of neurons and glia of the central nervous system.

**Basic dyes** are cationic. They form salts with tissue anions (components that carry a net negative charge), especially the phosphate groups of nucleic acids and the sulfate groups of the glycosaminoglycans.

<u>Basophilic</u> is the term used to designate the components of a cell or tissue, which take up the basic stain rather than the acid stain of a combination. Nuclei are basophilic.

Acid dyes are anionic. They form salts with cationic groups in cells and tissues, particularly the ionized amino groups of proteins.

<u>Acidophilic or oxyphilic</u> is applied to parts, which show a greater affinity for acid dyes. The cytoplasm is usually acidophilic. Eosinophilic components are cationic compounds that have an affinity for that acid dye.

### Mordants

A mordanting substance is considered part of the stain, and in this way it may change the reaction of the stain. For example, hematoxylin is an acid, but as it is almost always used in conjunction with alum or iron (the mordant) it becomes a basic stain.

<u>Amphophilic</u> is a term used to indicate that the tissue stains with both the basic and the acidic dyes.

<u>Neutrophilic</u>. No special affinity for either the basic or acidic components of a dye.

<u>Metachromasia</u> refers to the production of a color during staining which is different from the original color of the staining solution. Mast cell granules will stain a reddish-purple with toluidine blue. Metachromasia is pH dependent. Many substances are only metachromatic when stained as frozen sections. Usually they must be viewed immediately, if not sooner.

THE FOLLOWING LIST INCLUDES THE STAINING METHODS USED ON THE SLIDES IN THE LOAN COLLECTION. IT GIVES A BRIEF SKETCH OF THEIR SELECTIVITY, MODE OF ACTION, AND PROCEDURE. THEY ARE ARRANGED IN ALPHABETICAL ORDER FOR READY REFERENCE. THE ABBREVIATIONS ARE THOSE USED IN THE CATALOGUE OF THE LOAN COLLECTION. YOU ARE <u>NOT</u> RESPONSIBLE FOR THIS MATERIAL.

<u>Acid phosphatase reaction</u>: This histochemical technique is used to recognize lysosomes due to their acid phosphatase content. Sections are incubated in a solution containing a lead phosphate. The phosphate is released by enzymatic activity of acid phosphatase (lysosomal enzyme) and is precipitated as lead phosphate, and is then converted to lead sulfide a black deposit.

<u>Alkaline phosphatase (Al. P)</u>: The histochemical technique used for demonstrating the enzyme, alkaline phosphatase, blackens the cells and tissue containing the enzyme. In general, the degree of blackness is correlated with the quantity of enzyme present. Exact localization is complicated by the fact that the enzyme may shift its intracellular position during the histological procedure. Sections are incubated in a solution consisting of sodium glycerophosphate and calcium nitrate. Through the action of the phosphatase, calcium phosphate is precipitated in those regions where the enzyme is present. For visualization in sections, the calcium phosphate is converted into cobalt phosphate and finally into cobalt sulfide, which is black.

Azocarmine: Nuclei are deep red; cytoplasm is a pale red.

<u>Azure II - Eosin (Az. II. E.)</u>: Nuclei are blue or purple. Basophilic material blue. Acidophilic material red. Red blood corpuscles orange.

Berlin Blue (Prussian Blue): An insoluble particulate iron-cyanide compound, which is used for the injection of blood and lymph vessels.

<u>Best's Carmine</u>: A specific stain for glycogen by which the glycogen granules are stained red. The PAS (periodic acid Schiff reaction) also colors glycogen red and is more commonly used.

<u>Bielschowsky's Silver Method</u>: The reticular connective tissue fibrils are black. All other structures, yellow or brown. An impregnation method, which depends on the reduction by formalin of the easily reducible silver salt, silver ammonium hydroxide.

<u>Bodian Silver method</u>: Metallic silver is precipitated by the action of a reducing agent (either exogenous or endogenous). The exogenous agent results in deposits on reticular fibers and portions of the junctional complex (argyrophilia). An endogenous agent results in precipitation on granules of enteroendocrine cells (the argentaffin reaction).

<u>Cajal's Silver Stain (Cajal)</u>: Neurofibrils, axons and dendrites black. Other parts brown. The general principle of the Cajal methods (and there are many modification) is the application of photographic developers to tissues, which have been treated with silver nitrate.

<u>Chrome Hematoxylin and Phloxin</u>: The use of these dyes for the differential staining of the alpha and beta cells of the islets of Langerhans was described by Gomori, 1941 (Am. J. Path., Vol. 17). The granules of the beta cells are stained a deep blue; those of the alpha are pink or red. The D cells are not differentially colored.

Cresyl violet: A basic dye. See Nissl.

 $\underline{\text{Eosin}(E)}$ : An acid dye. Colors cytoplasm red; red blood cells, orange. Used as a counterstain. See under H&E.

<u>Foots Silver</u>: This is a modification of Bielschowsky's silver method. The thin collagen or reticular fibers stain black, other tissues remain pale. Azocarmine is frequently used as a counter-stain to color the cells and collagenous tissue red.

<u>Giemsa</u>: Methylene blue eosinate, azure B eosinate, azure A eosinate, methylene blue chloride in methanol.

<u>Golgi Silver Method (Golgi)</u>: A black deposit of reduced silver is laid down on the surfaces of nerve cells and neuroglia cells so that the form of the cell body and its processes stand out prominently in an almost colorless background. <u>Only single cells here and there are selected by the stain</u>. The method consists essentially of immersing fresh pieces of nervous tissue first in a solution of potassium dichromate (and usually osmic acid also) and then in silver nitrate.

<u>Hematoxylin and Eosin (H&E)</u>: Hematoxylin is not a true basic dye. It is used with an intermediary, which recognizes anionic tissue components. Hematoxylin is nearly a specific stain for chromatin and it is therefore *referred* to as a "Basic" stain. It stains the nuclear network, chromosomes, etc., blue. It is a regressive stain and is extracted by very dilute acid or acid alcohol. It may be used after almost any fixative and is a permanent stain.

Eosin is a red general cytoplasmic stain. It combines with hemoglobin to give an orange color. It is an acid dye and the terms acidophilic, oxyphilic and eosinophilic are often used interchangeably. It may be used after any fixative and is used as a counter-stain in many combinations in addition to hematoxylin.

<u>Hematoxylin and Orange "G" (H & Or. G.)</u>: Orange G. is substituted for eosin. Acid orange-G specifically stains the granules of acidophilic cells of the adenohypophysis.

Hematoxylin, Picric Acid and Acid Fuchsin (H & P.A.F.): See van Gieson.

<u>Heidenhains Iron Hematoxylin</u>: Chromatin material (nuclear network and chromosomes) blue black. It is a popular cytological stain, especially for the study of mitosis. It can be used after almost any fixative.

<u>Injection (Inj.)</u>: The channels in the tissues, for example, blood and lymph vessels, are injected with a colored mass. Berlin blue in dilute gelatin is a commonly used mass.

<u>Mallory Azan</u>: Collagenous fibers are blue. Nuclei are red. Cytoplasmic staining varies from pink to reddish brown, depending upon the cell type.

<u>Masson's Trichrome Stain (Masson's Tri.)</u>: Collagenous fibers blue. Muscle red. Nuclei red. The sections are first stained with hematoxylin. They are then treated with ponceau red and acid fuchsin, phosphomolybdic acid and aniline blue. You should be aware that in other laboratories light green is used in place of aniline blue.

Methylene blue: A basic dye. See Nissl.

<u>Nissl</u>: A method of staining nucleic acids (e.g. ribosomes, RER, heterochromatin, nucleoli). A dye such as methylene blue, toluidine blue or cresyl violet is used.

<u>Orange "G" (Or. G.</u>): A general cytoplasmic stain similar to eosin in action. Stains cytoplasm yellow or orange.

<u>Osmic Acid or Osmium Tetroxide (OsO4)</u>: A selective stain for unsaturated lipids and for lipoproteins such as myelin, which it stains black. Also used as a fixative, especially for electron microscopy.

<u>Periodic Acid Schiff and Hematoxylin (P.A.S. & H.)</u>: (See Junqueira 11th pp 12-13.) Carbohydrates and carbohydrate compounds may be demonstrated by this histochemical technique. Most carbohydrates react with periodic acid to produce aldehydes, which convert the colorless Schiff reagent to pink, or magenta. Hematoxylin or methyl green is used to stain the nuclei. Glycogen, mucin, elastic fibers, reticular fibers, basement membranes, thyroid colloid, basophilic granules in the pituitary gland, and other polysaccharides such as the ground substance of cartilage are stained fuchsia or pink.

<u>Phloxin</u>: This is a cytoplasmic stain belonging to the eosin series of dyes. It gives a reddish tone to the cytoplasm.

<u>Mallory's phosphotungstic Acid Hematoxylin (Phostung. Hem.)</u>: Nuclei, muscle fibrils, collagenous fibers, matrix of bone and cartilage are pale red. Astrocytic glial fibrils are blue. Best after Zenker fixation.

<u>Regaud's Hematoxylin for Mitochondria</u>: Among the many methods used to demonstrate mitochondria by light microscopy, the most permanent and the simplest is Regaud's modification of iron hematoxylin on sections of material fixed in potassium dichromate and formalin and subsequently mordanted in dichromate. After staining, the slides are differentiated to remove the hematoxylin from most cytoplasmic components other than mitochondria. Unfortunately, the results are not uniform: some cells will be over-stained and some under-stained. Therefore a number of microscopic fields should be examined.

<u>Silver nitrate (Ag.)</u>: The intercellular cement substance of epithelium is black. This is an impregnation method. The fresh tissue is treated with silver nitrate and exposed to strong light, which reduces the silver.

<u>Silver Method for Golgi complex</u>: Many methods have been used for staining the Golgi complex of the cell. One of the best methods consists of direct fixation of fresh tissue in a solution of silver nitrate in formalin, development in hydroquinone-formalin, followed by the usual procedure for paraffin embedding and sectioning. In the slides prepared for the class sets, the nuclei of the cells have been stained lightly by azocarmine.

<u>Sudan Black</u>: This is a stain that colors fat droplets black. There are several Sudan dyes, among which are Sudan III and Sudan IV (Scarlet R.). These stain fat droplets red as does Oil-red-O.

### Supravital staining

A vital stain (e.g., trypan blue) is applied to an animal in life; a supravital stain (e.g., Janus green, neutral red) is one that is applied to cells or tissues removed from the body. See the first laboratory exercise, Introduction: Microscopy – Cytology for a description of the properties of neutral red and Janus green vis a vis particular subcellular organelles.

Toluidine blue: A basic dye. See Nissl.

<u>Van Gieson</u>: Collagenous fibers are yellow (e.g., dense connective tissue and bone), cartilage matrix is brown.

Elastic Tissue Stain and Van Gieson's Picric Acid Fuchsin (Vieh. Van G. Verhoeff's): In Verhoeff's stain the elastic tissue is black and in this combination with Van Gieson collagenous tissue is red.

Weigert's Hematoxylin (W. Hem.): A modification of Heidenhain's iron hematoxylin. Stains the myelin sheath black.

<u>Weigert's Elastic Tissue Stain:</u> Elastic fibers purple or black. It is a specially prepared combination of basic fuchsin, resorcin, ferric chloride, water and alcohol.

<u>Wright's Blood Stain (Wright)</u>: Nuclei blue or purple. Basophilic granules blue, acidophilic granules red, and neutrophilic granules reddish lilac. Red blood corpuscles orange. The eosinates of polychromed methylene blue are dissolved in absolute methyl alcohol. When this solution is placed on a dried blood smear, the methyl alcohol acts as the fixative, and the dissolved dye begins the staining process. After from one to three minutes, the stain is diluted with an equal volume of distilled water. This differentially stains the cytoplasmic granules and is allowed to act for about three minutes. It is then poured off and the preparation is washed briefly in tap water and allowed to dry.

# **THE MICROSCOPE**

The following is intended to acquaint the student with the light microscope. The major parts of the instrument will be named and a method for the effective use of the microscope will be outlined. The comments apply to the Nikon student microscope but will apply directly, or with slight modification, to student instruments of other manufacturers.

The microscope consists of a compound optical system (the objective lens and the ocular lens); a movable specimen support (the mechanical stage); an illumination system (the lamp and the condenser lens with its iris diaphragm). All the systems are attached to the microscope stand consisting of the base and arm.

The microscopes used in the course have a binocular head, which may be rotated after loosening its clamping screw. The topmost elements in the optical system are the eyepieces or ocular lenses. The interpupillary distance may be varied. One of the eyepieces may have a pointer, and note that one (or both) eyepiece(s) may be focused separately to compensate for dioptric differences between your eyes.

The revolving nosepiece is the inclined, circular metal plate to which the objective lenses, usually four, are attached. The objective lenses usually provide 4x, 10x, 40x and 100x magnification. The final magnification is the product of the magnification of the ocular and objective lenses. A slide is placed on the mechanical stage and is moved by rotating the stage control knobs. The lamp is an integral part of the base. The fine and course focus controls are mounted coaxially on the stand just above the base. The arm connects the base to the binocular head-revolving nosepiece assembly.

The component of the illumination system immediately below the stage is the condenser. The height of the condenser may be varied to give a bright, evenly illuminated field. Generally the condenser is used in its highest position or just slightly lower. A lever projects from the condenser and it is used to vary the opening of the condenser (or iris) diaphragm. For work with the scanning (4x) and low-power (10x) objectives, the condenser diaphragm should be wide open. For work with the high-dry (40x) and oil-immersion objectives (100x), however, the diaphragm should be closed slowly while looking at a sharply focused section until the level of illumination is just slightly reduced. This is the setting of the condenser diaphragm for optimum contrast and resolution. (From a theoretical point of view this is not quite correct. The diaphragm should be adjusted for each magnification. In most instances, however, it is much less critical at the lower magnifications).

In examining a slide with the light microscope, the following sequence of steps should be used:

- 1) Place the slide on the stage and examine it with the scanning objective (4x). Scan the entire section. Often tissue and organ identification can be made at this magnification. Select an area or areas for study at higher magnification.
- 2) Rotate the revolving nosepiece to place the lower-power objective (10x) in the optical axis. When turning the nosepiece, grasp the nosepiece itself or the part of the objective adjacent to the nosepiece to avoid excess stress on the objective.
- 3) Proceed to the next step in magnification, if necessary, which is high dry (40x). Adjust the condenser.
- 4) For some specimens, especially blood and cellular organelles, you may want to use the highest magnification, which is oil immersion (100x). The following procedure must be used when working with the oil immersion lens: a) focus carefully on a selected area

with the high-dry objective, b) swing the high-dry objective out of the light path and allow the nosepiece to remain in an intermediate position between the high-dry and the oil-immersion objectives, c) place a drop of immersion oil (available in the bookstore) on the slide in the appropriate region to be studied, d) swing the oil-immersion objective into position. The distance between the front element of the objective and the surface of the slide will be about 1.0mm, and the oil will form a bridge between the slide and the objective. The area to be examined should be within the field and should require only slight refocusing. You may need to readjust the condenser.

When finished using the oil-immersion objective, both the objective and the slide must be wiped with lens paper (available in the bookstore). If oil is allowed to dry on the high-dry or oil-immersion objective, the optical performance of the instrument will be severely reduced. The dried oil must be removed with lens paper.

Be careful not to move the high-dry objective into position while oil is on the slide. If this is done by mistake, the high-dry objective must be cleaned by wiping the front element with lens paper.

Slides should be cleaned with lens paper or tissue to remove fingerprints, oil or dirt. If the slide cannot be cleaned with a dry tissue, use alcohol.

### HISTOLOGY SLIDE COLLECTION \*Slides that have not been scanned are indicated by an asterisk

- \*1. Kidney. Rat. Regaud iron hematoxylin stain for mitochondria.
- \*2. Epididymis. Rat. Silver-azocarmine stain for Golgi.
- 3. Muscle-tendon. Human or rabbit. H&E and picric acid.
- 4. Skin Monkey. H&E
- 5. Hyaline cartilage. Trachea. Human or guinea pig. H&E
- 6. Elastic cartilage. Dog or guinea pig ear. Weigert stain.
- \*7. Fibrocartilage. Intervertebral disc. Human. H&E.
- 8. Rib and cartilage. Human or guinea pig. H&E.
- 9. Dried bone. Ground section (X.S. & L.S.). Human. Unstained.
- \*10. Bone. Tibia. Decalcified. H&E.
- 11. Bone. Rib. Decalcified. H&E.
- 12. Peripheral blood smear. Human. Wright's stain.
- \*13. Kidney. Acid phosphatase reaction for lysosomes.
- 14. Bone marrow section. Rabbit. Giemsa.
- 15. Skeletal muscle. Phosphotungstic acid hematoxylin and H&E.
- 16. Aorta. Monkey. H&E.
- 17. Heart with mitral valve. Monkey. Mallory azan stain.
- \*18. Heart with mitral valve. Human. Masson stain.
- 19. Heart, ventricle. Calf. Phosphotungstic acid hematoxylin.
- 20. Aorta. Rabbit. Weigert stain.
- \*21. Aorta. Human. Longitudinal section. H&E and Masson stain.
- 22. Lymph node. Dog. Silver stain.
- \*23. Lymph node. Human or Dog. H&E.
- 24. Lymph node. Lymph-vascular injection. India ink. Cat. H&E.
- 25. Spleen. Monkey. Periodic acid silver.
- 26. Thymus. Child or rabbit. H&E.
- 27. Palatine tonsil. Human. H&E.
- \*28. Spleen. Human or rabbit. H&E.
- 29. Thymus. Human, 36 years. H&E.
- \*30. Spleen. Monkey. Silver stain.
- 31. Lymph node. hematoxylin and Azure II eosin.
- 32. Esophagus, upper end. Human or rabbit. H&E.
- 33. Esophagus and stomach. Human or rabbit. H&E.
- 34. Stomach, body. Monkey. H&E.
- 35. Stomach-duodenum. Human or monkey. H&E.
- 36. Duodenum and pancreas. Human or monkey. H&E.
- \*37. Small intestine. Human, dog or rabbit. H&E.
- \*38. Small intestine. Monkey. Osmium tetroxide and azocarmine.
- 39. Colon. H&E.
- 40. Parotid gland. Monkey, rabbit or monkey. H&E.
- 41. Sublingual gland. Human. H&E.
- \*42. Pancreas. Dog or monkey. H&E.
- \*43. Pancreas. Guinea pig. Chrome alum hematoxylin-phloxine.
- \*44. Bile duct. Monkey or rabbit. H&E.
- 45. Liver. Human. H&E.
- 46. Skin. Human. H&E.
- 47. Liver. Human. Phosphotungstic acid hematoxylin-phloxine.
- 48. Recto-anal junction. Human. H&E.
- 49. Kidney. Human. H&E.
- 50. Kidney. Guinea pig. H&E.
- \*51. Kidney. Guinea pig. P.A.S. and Hematoxylin.
- 52. Bone marrow. Human, section. H&E (no slide in box)

- 53. Ureter. Human. H&E or Masson.
- 54. Urinary bladder. Human. H&E.
- 55. Corpus spongiosum. Human or rabbit. H&E.
- 56. Testis and epididymis. Human. H&E. (Scanned slide, testis only)
- 57. Testis and epididymis. Monkey or rabbit. H&E.
- 58. Ductus deferens. H&E or Masson trichrome.
- 59. Prostate. Human. Masson and H&E
- 60. Seminal vesicle. Human, 34 years. H&E.
- 61. Ovary. Monkey, adult. H&E.
- \*62. Ovary. Human. H&E or Masson.
- 63. Ovary with corpus luteum of pregnancy (early). Human. H&E.
- 64. Corpus luteum of pregnancy (mature). Human. H&E.
- 65. Uterus. Human. Pre-ovulatory. H&E.
- 66. Uterus. Human. Progravid. H&E.
- 67. Cervix uteri. Human. H&E.
- 68. Oviducts (Fallopian tubes). Human. H&E.
- 69. Mammary gland (lactating). Human. H&E.
- 70. Mammary gland (inactive). Human. H&E.
- 71. Adrenal gland. Human. H&E.
- 72. Adrenal gland. Monkey. H&E.
- 73. Pituitary gland. Human. Masson.
- 74. Pituitary gland. Human. H&E.
- 75. Pituitary gland. Human. Chrome-hematoxylin and Phloxine.
- 76. Spleen. Monkey. H&E (1.5 micron plastic section).
- \*77. Thyroid. Monkey. H&E.
- 78. Thyroid. Human. H&E.
- 79. Parathyroid. Dog. H&E.
- 80. Sciatic nerve (X.S. & L.S.). Monkey. Cajal.
- 81. Sciatic nerve (X.S. & L.S.). Rabbit. H&E.
- 82. Bone marrow smear. Human. Wright's stain.
- 83. Sympathetic or Gasserian ganglion. Human. H&E.
- 84. Spinal cord. Monkey. Cajal's silver.
- 85. Spinal cord. Nissl stain.
- 86. Cerebellum. Human. H&E.
- \*87. Tongue. Vallate papillae. Mallory-azan or H&E.
- 88. Trachea and Esophagus. H&E.
- 89. Lung. H&E.
- \*90. Pig embryo. 10 mm. H&E.
- \*91. Pig embryo. 15 mm. H&E.
- \*92. Pig embryo. 25 mm. H&E.
- \*93. Human fetus. Hand. 4 months. Hem-Azur II-Eosin.
- 94. Parietal bones. Human fetus. H&E.
- 95. Finger. Monkey, 4 months. H&E.
- 96. Epiphyseal Growth Plate. Rabbit. H&E.
- 97. Finger. Monkey, 2 months. H&E.
- 98. Placenta, 2 1/2 months. H&E.
- \*99. Placenta, 4 months. H&E.
- 100. Placenta, 6 months. Human. H&E.
- 101. Small Intestine. Guinea Pig. PAS & Hematox. (diff. Slide in box)
- 102. Small Intestine. Guinea Pig. Bodian.
- 103. Kidney. Guinea Pig. PAS & Hematoxylin.
- \*104. Intervertebral Disc. Guinea Pig. Orcein van Gieson's elastic stain.
- \*105. Lung. Bat. Azure A + Eosin
- 106. Appendix. Human. H&E (no slide in box)
- 107. Pancreas-Guinea Pig. Acid Fuchsin-Toluidine blue.

- 108. Cerebral Cortex. Cat. Nissl.
- \*109. Trachea & Esophagus & Thyroid. Rabbit. H&E.
- Lung. Rabbit. Orcein Van Gieson 110.
- 111 Cortex, Cat. Golgi.
- 112
- Whitefish embryo Mitosis Artery, vein, nerve. Primate. H&E 113
- 114. Parotid. Primate. H&E
- 115. Gallbladder. Human. H&E
- Tongue. Vallate papilla. Human. H&E Small intestine, Human, H&E 116.
- 117.
- 118. Lung, Human, H&E
- 119. Eye
- 120. Ear, cochlea and vestibule

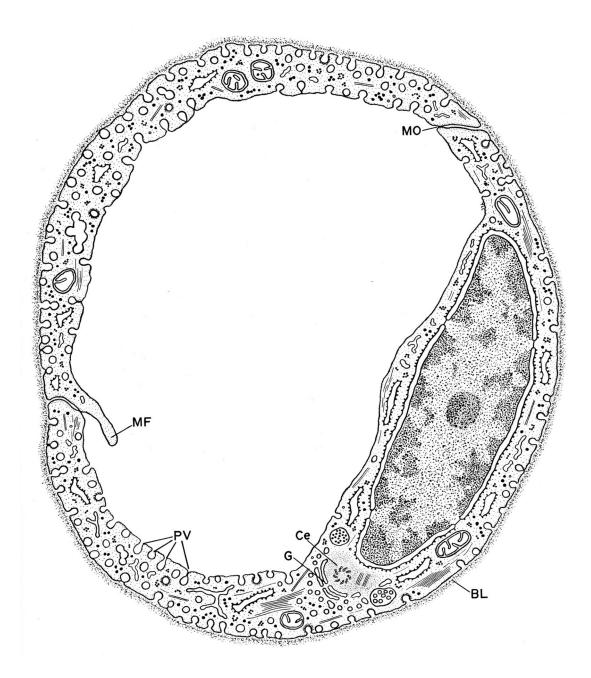

Drawings, cover and this page: T.L. Lentz, Cell Fine Structure, Saunders, Phil., 1971